

Authors' Contributions

M.D-F, B.T. and A.R. generated the hypothesis; M.D-F., B.T. and N.B. designed the study; M.D-F., B.T, N.B, N.C, R.L., J.D and A.R contributed to data acquisition. C.T. performed the statistical analysis, and M.D-F. wrote the manuscript. All members of the study critically reviewed the submitted article for important intellectual content, provided final approval of the version to be published, and agreed to be accountable for all aspects of the work and to ensure that any questions related to the accuracy or integrity of any part of the work will be appropriately investigated and resolved.

Funding

This work was supported by grants from Fundació La Marató de TV3, SEPAR 2018, FUCAP-Albert Agustí and SOCAP.

Conflict of Interest

All authors of this manuscript report that no potential conflicts of interest exist with any companies/organizations whose products or services may be discussed in this article.

References

- Wellikoff AS, Holladay RC, Downie GH, Chaudoir CS, Brandi L, Turbat-Herrera EA. Comparison of in vivo probe-based confocal laser endomicroscopy with histopathology in lung cancer: a move toward optical biopsy. *Respirology*. 2015;20:967–74.
- Hassan T, Piton N, Lachkar S, Salaun M, Thiberville L. A novel method for in vivo imaging of solitary lung nodules using navigational bronchoscopy and confocal laser microendoscopy. *Lung*. 2015;193:773–8.
- Hassan T, Thiberville L, Hermant C, Lachkar S, Piton N, Guisier F, et al. Assessing the feasibility of confocal laser endomicroscopy in solitary pulmonary nodules for different part of the lungs, using either 0.6 or 1.4mm probes. *PLOS ONE*. 2017;12:e0189846.
- Thiberville L, Salaun M, Lachkar S, Dominique S, Moreno-Swirc S, Vever-Bizet C, et al. Confocal fluorescence endomicroscopy of the human airways. *Proc Am Thorac Soc*. 2009;6:444–9.
- Wijmans L, de Bruin DM, Meijer SL, Annema JT. Real-time optical biopsy of lung cancer. *Am J Respir Crit Care Med*. 2016;194:e10–1.
- Wijmans L, Baas P, Sieburgh TE, de Bruin DM, Ghujijs PM, van de Vijver MJ, et al. Confocal laser endomicroscopy as a guidance tool for pleural biopsies in malignant pleural mesothelioma. *Chest*. 2019;156:754–63.
- Filner JJ, Bonura EJ, Lau ST, Abounasr KK, Naidich D, Morice RC, et al. Bronchoscopic fibered confocal fluorescence microscopy image characteristics and pathologic correlations. *J Bronchol Intervent Pulmonol*. 2011;18:23–30.
- Sorokina A, Danilevskaia O, Averyanov A, Zabozaev F, Sazonov D, Yarmus L, et al. Comparative study of ex vivo probe-based confocal laser endomicroscopy and light microscopy in lung cancer diagnostics. *Respirology*. 2014;19:907–13.
- Shah PL, Kemp SV, Newton RC, Elson DS, Nicholson AG, Yang GZ. Clinical correlation between real-time endocytoscopy, confocal endomicroscopy, and histopathology in the central airways. *Respiration*. 2017;93:51–7.
- Fuchs FS, Zirlik S, Hildner K, Schubert J, Vieth M, Neurath MF. Confocal laser endomicroscopy for diagnosing lung cancer in vivo. *Eur Respir J*. 2013;41:1401–8.
- Fuchs FS, Zirlik S, Hildner K, Frieser M, Ganslmayer M, Schwarz S, et al. Fluorescein-aided confocal laser endomicroscopy of the lung. *Respiration*. 2011;81:32–8.
- Wellikoff AS, Holladay RC, Downie GH, Chaudoir CS, Brandi L, Turbat-Herrera EA. Comparison of in vivo probe-based confocal laser endomicroscopy with histopathology in lung cancer: a move toward optical biopsy. *Respirology*. 2015;20:967–74.
- Schindelin J, Arganda-Carreras I, Frise E, Kaynig V, Longair M, Pietzsch T, et al. Fiji: an open-source platform for biological-image analysis. *Nat Meth*. 2012;9:676–82.
- Rakotomamonjy A, Petitjean C, Salaun M, Thiberville L. Scattering features for lung cancer detection in fibered confocal fluorescence microscopy images. *Artif Intell Med*. 2014;61:105–18.

Marta Diez-Ferrer^{a,*}, Benjamin Torrejon-Escribano^b, Nuria Baixeras^c, Cristian Tebe^{d,e}, Noelia Cubero^a, Rosa Lopez-Lisbona^a, Jordi Dorca^a, Antoni Rosell^f

^a Department of Respiratory Medicine, Hospital de Bellvitge-IDIBELL-University of Barcelona, Barcelona, Spain

^b Unit of Advanced Optical Microscopy, Scientific and Technological Centers (CCiTUB) University of Barcelona, L'Hospitalet de Llobregat, Barcelona, Spain

^c Department of Pathology, Hospital de Bellvitge-IDIBELL-University of Barcelona, Barcelona, Spain

^d Biostatistics Unit, Bellvitge Biomedical Research Institute (IDIBELL), L'Hospitalet de Llobregat, Barcelona, Spain

^e Department of Basic Medical Sciences, Universitat Rovira i Virgili, Reus, Tarragona, Spain

^f Thorax Institute, Hospital Germans Trias i Pujol-IGTP-UAB, Badalona, Barcelona, Spain

* Corresponding author.

E-mail address: marta.diez@bellvitgehospital.cat (M. Diez-Ferrer).

<https://doi.org/10.1016/j.arbres.2021.01.020>

0300-2896/ © 2021 SEPAR. Published by Elsevier España, S.L.U. All rights reserved.

Ascending necrotizing mediastinitis. An exceptional case[☆]



Mediastinitis ascendente necrosante. Un caso excepcional

To the Editor:

Necrotizing mediastinitis (NM) is defined as the progression of a distant acute infection towards the mediastinum¹, involving its structure^{2,3} and causing necrosis of the tissues involved. This is a rare but potentially lethal complication with a mortality ranging from 10% to 40%, depending on the series⁴. This high morbidity is derived from the severity of the process⁴ and the need for prolonged admission in most cases².

The most frequently associated foci are otolaryngological infections¹, usually from a dental or oropharyngeal abscess⁵, and less frequently from cervical spine infections^{4,6}. The infection spreads via deep retropharyngeal⁶, pretracheal, or vascular⁷ fascia, facilitated by intrathoracic negative pressure, severity, and breathing^{1,4,7}. For this

reason, it is normally called descending NM. Dissemination from a source other than the head and neck is exceptional, although other foci, such as abdominal, chest wall, lung, lymph nodes, and even hematogenic spread, have been described¹.

We report the case of an 83-year-old patient with a history of hypertension and type 2 diabetes mellitus, permanent atrial fibrillation treated with anticoagulation, complete atrioventricular block with pacemaker implantation, and obstructive sleep apnea syndrome. The patient had undergone endoscopic retrograde cholangiopancreatography to perform a sphincterotomy with plastic stent placement to treat repeated biliary colic complicated with acute pancreatitis of biliary origin and cholangitis. As endoscopic revisions were required due to large calculi obstructing the stent, we decided to perform a cholecystectomy.

He was scheduled to be admitted from home but reported vomiting and diarrhea in the days prior to admission. On the morning of the intervention, he presented hypotension 50/30 mmHg with generalized deterioration of his condition and metabolic acidosis with hyperlactacidemia (19 mmol/l) and pH 7.22, so the procedure was suspended and the patient was admitted to the intensive care unit. During admission, his hemodynamic status was highly unstable and he developed acute renal failure (creatinine 2.42 mg/dl), elevated acute phase reactants (mild leukocytosis of $13.43 \times 10^9/l$, C-reactive protein 150 mg/l, and procalcitonin 48.59 ng/dl), elevated liver enzymes, and hyperbilirubinemia.

[☆] Please cite this article as: Sánchez-Matás C, Aldabó-Pallas T, Palacios-García I, Jiménez-Sánchez M. Mediastinitis ascendente necrosante. Un caso excepcional. *Arch Bronconeumol*. 2021;57:780–782.

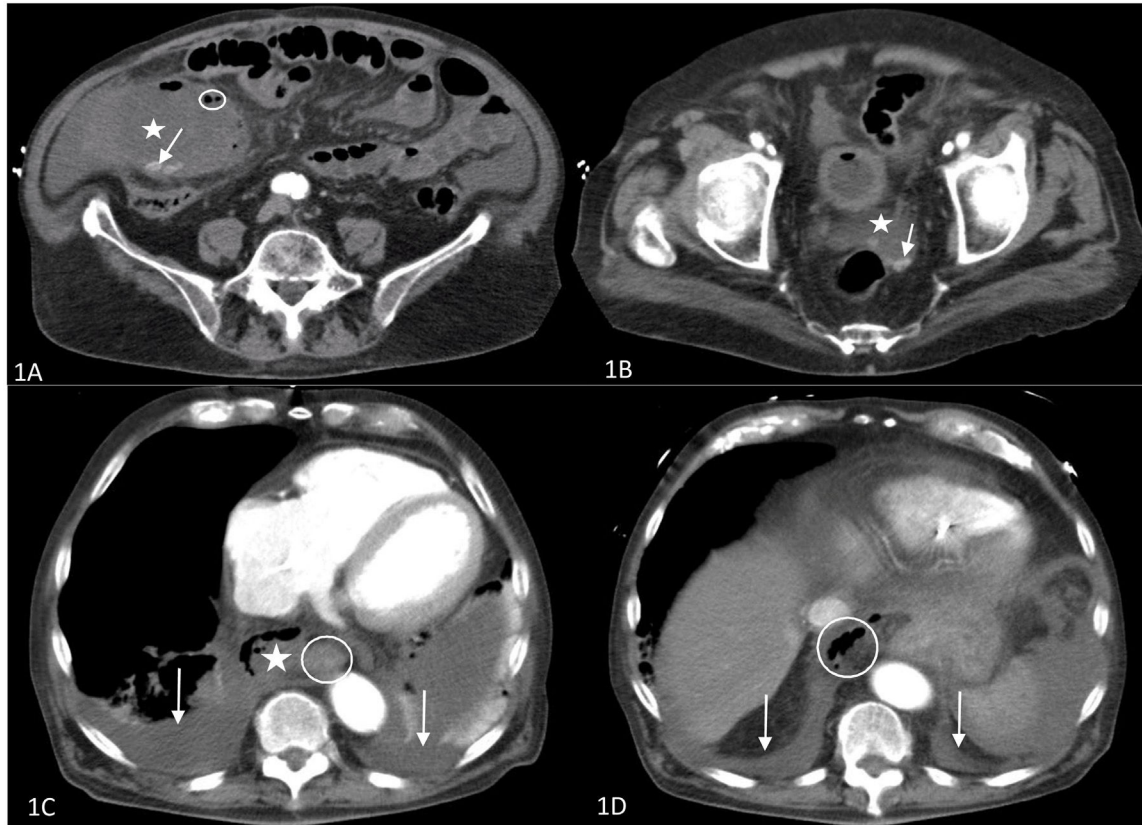

Fig. 1. A and B: Abdominal CT 1A: Enlarged gallbladder (asterisk) containing lithiasis (arrow) and free gas in the wall of the gallbladder (circled), indicative of emphysematous cholecystitis. 1B: Pouch of Douglas containing free fluid (asterisk) and lithiasis (arrow), showing bilioperitoneum. C and D: Chest CT. 1C: Upper chest slices; mediastinal collection containing air (asterisk); esophagus (circled); bilateral pleural effusion (arrows). 1D: Thoracoabdominal sections; diaphragmatic domes (arrow); retroperitoneal air (circled) progressing to the chest.

An urgent chest-abdomen computed tomography scan was performed, showing acute emphysematous cholecystitis (Fig. 1A) complicated with probable bilioperitoneum (Fig. 1B). An incidental finding was bilateral pleural effusion and collections in the mediastinum containing air, indicative of NM (Fig. 1C), and air in the retroperitoneum extending to the mediastinum (Fig. 1D). No esophageal ruptures were identified, which, together with the absence of subcutaneous emphysema, allowed us to reasonably rule out esophageal perforation.

Given the progression of the sepsis, support measures were intensified with high-dose amine supplementation, broad-spectrum antibiotic therapy, and orotracheal intubation. However, the patient developed multiorgan dysfunction. The combination of the fulminant nature of the symptoms, the rapid progression, hemodynamic instability, age and associated comorbidities led us to rule out aggressive surgical debridement of the infectious focus as being too risky, even though the symptoms were unlikely to improve with conservative management. The patient died a few hours later.

NM is a polymicrobial infection of the mediastinum caused by aerobic and anaerobic microorganisms^{4,5} which, despite combined treatment, still has high mortality rates. Early multidisciplinary management⁷ in specialized centers⁶ using broad-spectrum antibiotic therapy subsequently adjusted according to the results of sensitivity testing^{5,7} and aggressive surgical drainage of the primary focus and mediastinum are key to patient survival^{4,5}. A delay in diagnosis and surgery of more than 24 h has been associated with an unfavorable prognosis³.

The main risk factors and predictors of mortality include the presence of previous comorbidities, acute renal failure¹, and severe sepsis or septic shock^{2,5}. Patients with signs of sepsis and/or septic shock should be admitted to the intensive care unit²⁻⁴. The length of stay in the unit and severity at admission have a direct impact on mortality³.

Early diagnosis is therefore fundamental^{4,7}, though complex⁶, and a high level of suspicion is necessary² since the clinical picture is nonspecific, marked by the primary focus (such as trismus, dysphagia, or even abdominal pain)⁵, and by chest pain, dyspnea, and signs of sepsis⁴. Computed axial tomography remains the diagnostic technique of choice for establishing the origin of infection, assessing its extension, and planning surgery^{4,7}. The diagnosis can be defined by the presence of a remote focus with radiological findings indicative of mediastinitis³.

Spread of an abdominal infection to the mediastinum, though rare, has previously been described in the literature. Chang and Chen⁸ describe the first published case of mediastinitis marked by extensive necrosis and abscess formation in the mediastinum caused by a pancreatic pseudocyst. Chong et al.⁹ later reported a patient with acute pancreatitis complicated by the formation of a paraesophageal pancreatic pseudocyst associated with NM. Finally, Dajer-Fadel et al.¹⁰ described a patient with emphysematous pyelonephritis and mediastinal progression of infection with NM. They suggest that the route of dissemination is retroperitoneal spread of air and infection to the mediastinum. These cases illustrate the possibility of propagation to the mediastinum with the development of secondary ascending NM.

This is therefore the first case reported in the literature of ascending NM associated with emphysematous cholecystitis, and the fourth case of ascending NM from an abdominal focus. Given the rarity of this form of presentation, this complication should be considered

in patients with a history of abdominal infection and generalized decline. Combined treatment with antibiotic therapy and surgical debridement has been shown to reduce mortality. A high level of suspicion is necessary to allow early diagnosis and the rapid introduction of therapeutic measures.

Acknowledgements

We thank the Intensive Care Unit for their time and dedication.

References

1. Reynolds S, Ahmad O. Mediastinal infections. In: Vincent J, Hall J, editors. *Encyclopedia of intensive care medicine*. Heidelberg: Springer-Verlag; 2012.
2. Prado-Calleros HM, Jiménez-Fuentes E, Jiménez-Escobar I. Descending necrotizing mediastinitis: systematic review on its treatment in the last 6 years, 75 years after its description. *Head Neck*. 2016;38:E2275–83 <http://www.ncbi.nlm.nih.gov/pubmed/26829352>
3. Pastene B, Cassir N, Tankel J, Einav S, Fournier PE, Thomas P, et al. Mediastinitis in the intensive care unit patient: a narrative review. *Clin Microbiol Infect*. 2019;26:26–34. <http://dx.doi.org/10.1016/j.cmi.2019.07.005>.
4. Abu-Omar Y, Kocher GJ, Bosco P, Barbero C, Waller D, Gudbjartsson T, et al. European Association for Cardio-Thoracic Surgery expert consensus statement on the prevention and management of mediastinitis. *Eur J Cardiothoracic Surg*. 2017;51:10–29.
5. Qu L, Liang X, Jiang B, Qian W, Zhang W, Cai X. Risk factors affecting the prognosis of descending necrotizing mediastinitis from odontogenic infection. *J Oral Maxillofac Surg*. 2018;76:1207–15. <http://dx.doi.org/10.1016/j.joms.2017.12.007>.
6. Taylor M, Patel H, Khwaja S, Rammoohan K. Descending cervical mediastinitis: the multidisciplinary surgical approach. *Eur Arch Otorhinolaryngol*. 2019;276:2075–9.
7. Ma C, Zhou L, Zhao J-Z, Lin R-T, Zhang T, Yu L-J, et al. Multidisciplinary treatment of deep neck infection associated with descending necrotizing mediastinitis: a single-centre experience. *J Int Med Res*. 2019;47:6027–40.
8. Chang Y-C, Chen C-W. Thoracoscopic drainage of ascending mediastinitis arising from pancreatic pseudocyst. *Interact Cardiovasc Thorac Surg*. 2009;9:144–6.
9. Chong BK, Yun JK, Kim JB, Park DH. Multiple ascending aortic mural thrombi and acute necrotizing mediastinitis secondary to acute pancreatitis. *Korean J Thorac Cardiovasc Surg*. 2016;49:401–4.
10. Dajer-Fadel WL, Pichardo-González M, Estrada-Ramos S, Palafox D, Navarro-Reynoso FP, Argüero-Sánchez R. Ascending necrotizing mediastinitis secondary to emphysematous pyelonephritis. *Asian Cardiovasc Thorac Ann*. 2014;22:869–71.

Carmen Sánchez-Matás^{a,*}, Teresa Aldabó-Pallas^b,
Inmaculada Palacios-García^b, Mercedes Jiménez-Sánchez^b

^a Servicio de Cirugía Torácica, UGC de Unidad Médico Quirúrgica de Enfermedades Respiratorias, Hospital Universitario Virgen del Rocío, Sevilla, Spain

^b UGC de Cuidados Intensivos, Hospital Universitario Virgen del Rocío, Sevilla, Spain

* Corresponding author.

E-mail address: nem.csm@gmail.com (C. Sánchez-Matás).

<https://doi.org/10.1016/j.arbr.2021.10.007>

1579–2129/ © 2021 SEPAR. Published by Elsevier España, S.L.U. All rights reserved.

Abernethy Malformation: An Unusual Extrathoracic Cause of Chronic Hypoxemia in Pediatrics



Malformación de Abernethy: una causa extratorácica inusual de hipoxemia crónica en pediatría

Dear Editor,

Abernethy malformation is rare congenital extrahepatic portosystemic shunt that allows blood from the gut and spleen to reach the systemic venous circulation bypassing the liver filter. This situation leads in some cases to serious complications such as hepatopulmonary syndrome, portopulmonary hypertension, or hepatic encephalopathy. Specifically, hepatopulmonary syndrome may

present with chronic hypoxemia. Even though it is a rare condition, extrathoracic pathology should be seek after ruling out cardiac and primary pulmonary disease.

A five year-old boy was admitted for an acute bronchitis and hypoxemia. On physical exam, perioral cyanosis and digital clubbing were discovered. The child had a past medical history of recurrent bronchitis and was followed in the pediatric neurology outpatient clinic under the suspicion of an autistic disorder. In the emergency department nebulized salbutamol was initiated and respiratory symptoms quickly subsided. Three days later, the child improved his clinical condition presenting no dyspnea and a clear cardiopulmonary auscultation but hypoxemia persisted. Orthodeoxia was observed with transcutaneous oxygen saturation decreasing from 88% to 81–82% when he changed from supine to a sitting position. Blood tests showed normal hematocrit (39%), normal liver function, and normal ammonia levels.