

IgG4-RD may have normal serum concentrations<sup>9</sup> and only a minority of patients with high IgG4 levels have IgG4-RD.<sup>10</sup> Thus the current trend is to deemphasize excessive reliance on serum IgG4, which is neither specific nor sensitive of IgG4-RD.<sup>11</sup>

PET has been advocated as it can detect unforeseen localizations of the disease and assess the extent of systemic disease.<sup>6</sup> In both patients, PET confirmed that the disease is confined to the lung. Two other case reports documented pulmonary, hilar and mediastinal lesions with SUV max from 2.1 to 11.0,<sup>6,12</sup> yet there is no demonstrated range for SUV that can either gauge disease activity or guide treatment decisions.<sup>7</sup>

The natural course of the disease is not completely known and there are no formal treatment guidelines. However, it is agreed among experts that the threshold for initiating treatment is low, in order to prevent fibrosis and its irreversible damage on organs.<sup>7</sup> The consensus statement on the treatment of IgG4-RD recommends glucocorticoids as the first-line agent for remission induction in all patients with active and untreated disease.<sup>7</sup> Prednisolone at an initial dosage of 0.6 mg/kg/d for 2–4 weeks is recommended,<sup>13</sup> which may be adjusted if the disease appears to be particularly aggressive.<sup>7</sup> Immunosuppression with rituximab is indicated in the steroid refractory disease.<sup>2</sup> There is no consensus regarding the tapering regimen and maintenance therapy however.

In cases of isolated pulmonary disease, it is imperative to ensure a regular follow-up with screening of multi-systemic involvement and malignancies. Although the association of lung cancer with IgG4-RD remains unclear, a small number of adenocarcinoma-associated cases have been reported.<sup>14</sup>

In conclusion, IgG4-RD is a rare condition that may be diagnosed after the unexpected result of a biopsy in the setting of suspected lung malignancy. Awareness of IgG4-RD is of utmost importance, as the pathologist must perform a specific immunostaining and the clinician must exclude other differential diagnoses. Increasing recognition and further studies will enlighten our understanding of the pathogenesis, diagnostic criteria and standardized therapy for this disease.

## References

- Deshpande V, Zen Y, Chan JK, Yi EE, Sato Y, Yoshino T, et al. Consensus statement on the pathology of IgG4-related disease. *Mod Pathol*. 2012;25:1181–92. <http://dx.doi.org/10.1038/modpathol.2012.72>.
- Campbell SN, Rubio E, Loschner AL. Clinical review of pulmonary manifestations of IgG4-related disease. *Ann Am Thorac Soc*. 2014;11:1466–75. <http://dx.doi.org/10.1513/AnnalsATS.201403-128FR>.
- Patel M, Kumar B, Diep ML, Nandurkar D. IgG4 related lung disease. *Can Respir J*. 2016;2016:1409281. <http://dx.doi.org/10.1155/2016/1409281>.
- Chen CF, Chu KA, Tseng YC, Wu CC, Lai RS. IgG4-related lung disease presenting as interstitial lung disease with bronchiolitis: a case report. *Medicine*. 2017;96:e9140. <http://dx.doi.org/10.1097/MD.00000000000009140>.
- Zhang XQ, Chen GP, Wu SC, Yu S, Wang H, Chen XY, et al. Solely lung-involved IgG4-related disease: a case report and review of the literature. *Sarcoid Vasc Diffuse Lung Dis*. 2016;33:398–406.
- Bertoglio P, Viti A, Paiano S, Assante LR, Bogina GS, Pomari C, et al. IgG4-related disease: a new challenging diagnosis mimicking lung cancer. *Interact Cardiovasc Thorac Surg*. 2019;28:410–2. <http://dx.doi.org/10.1093/icvts/ivy279>.
- Khosroshahi A, Wallace ZS, Crowe JL, Akamizu T, Azumi A, Carruthers MN, et al. International consensus guidance statement on the management and treatment of IgG4-related disease. *Arthritis Rheumatol*. 2015;67:1688–99. <http://dx.doi.org/10.1002/art.39132>.
- Yi ES, Sekiguchi H, Peikert T, Ryu JH, Colby TV. Reprint of: Pathologic manifestations of Immunoglobulin(Ig)G4-related lung disease. *Semin Diagn Pathol*. 2018;35:147–51. <http://dx.doi.org/10.1053/j.semmp.2018.09.004>.
- Wallace ZS, Deshpande V, Mattoo H, Mahajan VS, Kulikova M, Pillai S, et al. IgG4-related disease: clinical and laboratory features in one hundred twenty-five patients. *Arthritis Rheumatol*. 2015;67:2466–75. <http://dx.doi.org/10.1002/art.39205>.
- Ryu JH, Horie R, Sekiguchi H, Peikert T, Yi ES. Spectrum of disorders associated with elevated serum IgG4 levels encountered in clinical practice. *Int J Rheumatol*. 2012;2012:232960. <http://dx.doi.org/10.1155/2012/232960>.
- Bledsoe JR, Della-Torre E, Rovati L, Deshpande V. IgG4-related disease: review of the histopathologic features, differential diagnosis, and therapeutic approach. *APMIS*. 2018;126:459–76. <http://dx.doi.org/10.1111/apm.12845>.
- Kitada M, Matuda Y, Hayashi S, Ishibashi K, Oikawa K, Miyokawa N, et al. IgG4-related lung disease showing high standardized uptake values on FDG-PET: report of two cases. *J Cardiothorac Surg*. 2013;8:160. <http://dx.doi.org/10.1186/1749-8090-8-160>.
- Kamisawa T, Okazaki K, Kawa S, Ito T, Inui K, Irie H, et al. Amendment of the Japanese Consensus Guidelines for Autoimmune Pancreatitis, 2013 III. Treatment and prognosis of autoimmune pancreatitis. *J Gastroenterol*. 2014;49:961–70. <http://dx.doi.org/10.1007/s00535-014-0945-z>.
- Choi S, Park S, Chung MP, Kim TS, Cho JH, Han J. A rare case of adenocarcinoma arising in the background of IgG4-related lung disease. *J Pathol Transl Med*. 2019;53:188–91. <http://dx.doi.org/10.4132/jptm.2019.02.21>.

Josué Pinto<sup>a,\*</sup>, Carla Damas<sup>a</sup>, António Morais<sup>a,b</sup>

<sup>a</sup> Pulmonology Department, University Hospital Center of São João, Porto, Portugal

<sup>b</sup> Faculty of Medicine of University of Porto, Portugal

Corresponding author.

E-mail address: [josue.mpinto@gmail.com](mailto:josue.mpinto@gmail.com) (J. Pinto).

<https://doi.org/10.1016/j.arbres.2019.06.009>

0300-2896/© 2019 The Authors. Published by Elsevier España, S.L.U. on behalf of SEPAR.

## Pleuroparenchymal Fibroelastosis as Another Potential Lung Toxicity Pattern Induced by Amiodarone



### Fibroelastosis pleuroparenquimal como posible patrón de toxicidad pulmonar inducido por amiodarona

Dear Editor,

Pleuroparenchymal fibroelastosis (PPFE) is a rare condition firstly described in 1992 by Amitani et al. under the name of upper lobe pulmonary fibrosis<sup>1</sup> and then in 2004 by Frankel et al. as pleuroparenchymal fibroelastosis.<sup>2</sup> Later in the updated 2013 American Thoracic Society/European Respiratory Society classification, idiopathic PPFE (IPPF) was included as a new clinic-pathological entity.<sup>3</sup> In this condition, both radiology and histology show typically pleural thickening and subpleural fibrosis in the upper lobes, with the involvement of lower lobes being less marked or absent.<sup>3–5</sup> Besides the rarity of the idiopathic form, PPFE is often associated

with a multiplicity of clinical entities namely other interstitial lung diseases (ILD) as Idiopathic Pulmonary Fibrosis (IPF) or Hypersensitivity Pneumonitis, bronchiectasis, connective tissue disorders, recurrent infections, bone marrow/organ transplant, or ambient exposure as silica or asbestos.<sup>4,6,7</sup> Interestingly, PPFE can also occur in a familiar context, and even a particular association with telomere length mutations have been described.<sup>8</sup> As other particular pulmonary radiologic/histologic pattern, PPFE can also be associated with toxicity induced by drugs.<sup>4,9</sup> At present, cases with chemotherapy either associated or not with radiation and methotrexate have been reported.<sup>9</sup>

Here we present a case of PPFE diagnosed in a patient under amiodarone prescription, an association not previously described.

A 68-year-old Caucasian woman was referred to ILD outpatient clinic with recurrent episodes of a dry cough for the past two years, significantly worsened in the last six months, and consolidations in both upper lobes in thoracic high-resolution computed tomography (HRCT) scan. She had atrial fibrillation diagnosed five years



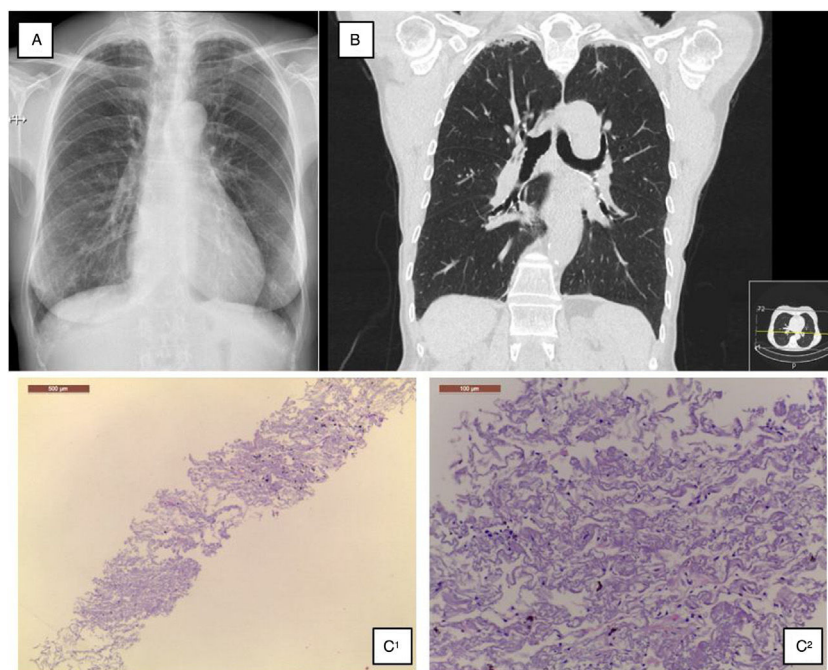

**Fig. 1.** (A) Chest radiograph shows bilateral apical subpleural thickening; (B) coronal CT imaging shows subpleural thickening and reticular opacities with traction bronchiectasis in the parenchyma at the upper lobes, more predominant in the right side; (C) 1 – low magnification showing fibroelastotic scarring; 2 – at high magnification the typical mixture of fragmented elastic fibres and collagen.

before, under amiodarone and warfarin since that time. Additionally, nimodipine was also prescribed due to arterial hypertension since its diagnosis. Physical examination did not show any relevant remarks, namely in the thoracic evaluation. Besides the values in the normal range concerning hemogram, hepatic and renal function, the serum autoimmune panel was negative. Any microorganism was found in the sputum. Lung function tests showed normal lung volumes (forced vital capacity – 144.5%, forced expiratory volume in the 1° second – 129.4%, total lung capacity – 119%) and diffusion capacity of carbon monoxide of 79.3%. Additionally, arterial blood gases had values into the normal range, and in six-minute walk test, the patient walked 452 m, without significant oxygen desaturation (minimum oxygen saturation 95%). Chest radiograph showed subpleural thickening at upper lobes (Fig. 1A), predominantly in the right hemithorax; these findings were more evident in the chest HRCT scan, associated with parenchymal reticulation and peripheral traction bronchiectasis at upper lobes, with no abnormalities at lower lobes (Fig. 1B). Chest radiographs performed previously and during the amiodarone prescription did not show any relevant features. The histology obtained by computed tomography-guided transthoracic biopsy in the left lung apex showed fibrosis, with dense collagen and elastic fibres, compatible with PPFE. (Fig. 1C) After discussion in a multidisciplinary meeting, since clinical, imaging and histology all were compatible with PPFE, this diagnosis was established. After a careful evaluation did not found any of the potential causes previously described added to the fact that one of the most frequent amiodarone side effects is lung toxicity, with a multiplicity of patterns, amiodarone was then considered as a potential cause.

After a cardiac reevaluation and based on this hypothesis, amiodarone was suspended, upholding both nimodipine and warfarin. After that, a significant decrease in the frequency and intensity of cough episodes was reported by the patient, and during 12 months of follow-up, a clinical, functional and imaging stability was noticed.

The present clinical case describes PPFE as another possible lung toxicity pattern induced by amiodarone.

As previously stated, PPFE is considered a rare idiopathic interstitial pneumonia and more often is associated with a variety of other respiratory disorders including other ILD as IPF.<sup>4–6</sup> There are also some reports suggesting PPFE as another potential radiologic/histology pattern associated with drug-induced lung diseases, namely its association with chemotherapy schemes containing alkylating agents as cyclophosphamide or carmustine (BCNU).<sup>9</sup>

According to the clinical cases reported in the literature, PPFE arises in adults with a median age of 57 years without sex predilection.<sup>3,4</sup> In this report, the disease presentation occurred in more advanced age, 68 years, but with the usual radiologic features of bilateral and peripheral upper lobe thickening, with no involvement in lower lobes.

Regarding clinical presentation and course, approximately half of the patients have recurrent infections, others exertional dyspnoea occasionally associated with a dry cough and sometimes PPFE is diagnosed in an asymptomatic patient as a radiologic finding.<sup>3,4</sup> The outcome seems to be also variable and mostly unpredictable, encompassing cases with prolonged stability to cases with disease progression to respiratory failure and death.<sup>3–5</sup> Pneumothorax is a frequent complication.<sup>10</sup> The patient described in this clinical report had a recurrent and intense dry cough without any other respiratory symptoms or constitutional signs.

Besides the treatment of the underlying conditions, PPFE management, namely in idiopathic forms, is still unclear, but the prevention and early treatment of infections are recommended since it can have a direct influence in the disease progression.<sup>4</sup> Although some reports considering a potential benefit, the role of immunosuppression is still unknown.<sup>4</sup> In the actual clinical case, besides the amiodarone cessation, any other therapeutic was considered due to the favourable clinical evolution with the symptom resolution and the absence of lung function impairment.

Amiodarone is associated with several forms of pulmonary toxicity including interstitial pneumonitis, eosinophilic pneumonia, organising pneumonia, acute respiratory distress syndrome (ARDS), diffuse alveolar haemorrhage (DAH), pulmonary nodules and masses, and rarely pleural effusions.<sup>11</sup> The incidence of

pulmonary toxicity from amiodarone is not precisely known, but it is estimated to be 1–5%.<sup>11</sup> Although the association of PPFE with amiodarone has not yet been described, given the amount of lung toxicity cases induced by amiodarone, the multiplicity of clinical presentations observed, added to the description of PPFE as a possible pattern associated with lung toxicity induced by drugs, sustain the hypothesis that PPFE can be the expression of lung toxicity induced by amiodarone. Moreover, the symptom regression after the amiodarone suspension and the absence of radiologic changes before the amiodarone prescription support the hypothesis of the association between PPFE and amiodarone intake in this clinical case.

## References

1. Amitani R, Niimi A, Kuse F. Idiopathic pulmonary upper lobe fibrosis (IPUF). *Kokyu*. 1992;11:693–9.
2. Frankel SK, Cool CD, Lynch DA, Brown KK. Idiopathic pleuroparenchymal fibroelastosis: description of a novel clinicopathologic entity. *Chest*. 2004;126:2007–13.
3. Travis WD, Costabel U, Hansell DM, King TE, Lynch DA, Nicholson AG, et al. An official American Thoracic Society/European Respiratory Society statement: update of the international multidisciplinary classification of the idiopathic interstitial pneumonias. *Am J Respir Crit Care Med*. 2013;188:733–48.
4. Bonifazi M, Montero MA, Renzoni EA. Idiopathic pleuroparenchymal fibroelastosis. *Curr Pulmonol Rep*. 2017;6:9–15.
5. Khiroya R, Macaluso C, Montero MA, Wells AU, Chua F, Kokosi M, et al. Pleuroparenchymal fibroelastosis. *Am J Surg Pathol*. 2017;41:1683–9.
6. Kato M, Sasaki S, Kurokawa K, Nakamura T, Yamada T, Sasano H, et al. Usual interstitial pneumonia pattern in the lower lung lobes as a prognostic factor in idiopathic pleuroparenchymal fibroelastosis. *Respiration*. 2018;6:1–10.
7. Silva JP, Melo N, Guimarães S, Morais A. Pleuroparenchymal fibroelastosis and silicosis: an unexpected association. *Arch Bronconeumol*. 2018;54:529–31.
8. Nunes H, Jeny F, Bouvry D, Picard C, Bernaudin J-F, Ménard C, et al. Pleuroparenchymal fibroelastosis associated with telomerase reverse transcriptase mutations. *Eur Respir J*. 2017;49, 1602022.
9. Camus P, Thu J, Von Der, Hansell DM, Colby TV. Pleuroparenchymal fibroelastosis: one more walk on the wild side of drugs? *Eur Respir J*. 2014;289–96.
10. Reddy TL, Tominaga M, Hansell DM, Von Der Thusen J, Rassl D, Parfrey H, et al. Pleuroparenchymal fibroelastosis: a spectrum of histopathological and imaging phenotypes. *Eur Respir J*. 2012;40:377–85.
11. Papiris SA, Triantafyllidou C, Kolilekas L, Markoulaki D, Manali ED. Amiodarone review of pulmonary effects and toxicity. *Drug Saf*. 2010;33:539–58.

Marcos Oliveira<sup>a,\*</sup>, Natália Melo<sup>b</sup>, Patrícia Caetano Mota<sup>b,c</sup>, Helder Novais e Bastos<sup>b,c,d</sup>, José Miguel Pereira<sup>e</sup>, André Carvalho<sup>e</sup>, Susana Guimarães<sup>f</sup>, Conceição Souto Moura<sup>f</sup>, António Morais<sup>b,c,d</sup>

<sup>a</sup> Pulmonology Department, Unidade Local de Saúde da Guarda, Guarda, Portugal

<sup>b</sup> Pulmonology Department, Centro Hospitalar São João, Porto, Portugal

<sup>c</sup> Faculdade de Medicina do Porto, University of Porto, Portugal

<sup>d</sup> Institute for Research and Innovation in Health (I3S), University of Porto, Portugal

<sup>e</sup> Radiology Department, Centro Hospitalar São João, Porto, Portugal

<sup>f</sup> Pathology Department, Centro Hospitalar São João, Porto, Portugal

\* Corresponding author.

E-mail address: [marcosandre.oliveira90@gmail.com](mailto:marcosandre.oliveira90@gmail.com) (M. Oliveira).

<https://doi.org/10.1016/j.arbres.2019.06.011>

0300-2896/ © 2019 SEPAR. Published by Elsevier España, S.L.U. All rights reserved.

## Cardiovascular disease in Canary Island patients with chronic obstructive pulmonary disease: “Spicy Sauce for Our Wrinkled Potatoes”<sup>☆</sup>



### Patología cardiovascular en el paciente con enfermedad pulmonar obstructiva crónica de las islas Canarias. «El mojo picón de nuestras papas»

To the Editor:

Mojo picón is a typical sauce from the Canary Islands, made from oil, vinegar and red pepper, which gives it its characteristic red color. This spicy sauce, used in the olden days by sailors on the high seas to accompany our famous *papas arrugadas* - wrinkled potatoes - when there was nothing else to eat, is the product of the meeting of different cultures at a time when our islands were a bridge for trade between the Americas, Europe and Africa. Nowadays, when someone from Canary Islands travels abroad, they are immediately associated with this dish, which could almost be seen as their “calling card”. This cultural sauce pot has had its impact not only on gastronomy, but also on the patients of this autonomous community.

Although the Canarian population is considered to be phenotypically Caucasian, their ethnic origins differ from the rest of Spain. The inhabitants of the archipelago are descendants of a mixture of an aboriginal population from northern Africa and European settlers who arrived in the islands in the 15th century.<sup>1</sup> Factors such as the distance from the continent and the geographical features

of the islands themselves led to a tendency towards endogamy over many generations. This, in turn, led to the emergence of rare diseases in specific areas of the region, for example, familial hypertrophic cardiomyopathy<sup>2</sup> or rare allele variants in alpha-1 antitrypsin deficiency.<sup>3</sup> The result of this “genetic selection” is that chronic pathologies such as cardiovascular or respiratory diseases may present in more complex forms in inhabitants of the Canary Islands than in the continental population.<sup>1,4</sup>

Chronic obstructive pulmonary disease (COPD), for example, is less prevalent in the Canaries than in the rest of Spain,<sup>5</sup> although several studies seem to suggest that it is more difficult to manage.<sup>6,7</sup> Patients in the Canaries have a greater comorbidity burden than other Spanish cohorts with a similar degree of obstruction,<sup>6</sup> complicating their clinical situation. Despite a lower tobacco consumption, these patients show a high prevalence of cardiovascular comorbidity, even at earlier disease stages; reported rates are higher than those described in Spain in general,<sup>7</sup> in Europe, and in the United States. Of particular interest are a greater presence of hypertension (HT), dyslipidemia, obesity, cardiac arrhythmia, and ischemic heart disease (IHD) (Fig. 1).

Most individuals are prompted to seek medical attention because of dyspnea. This symptom encompasses multiple qualitative and quantitative parameters, and as a result, is manifested in this disease in several different ways. The important role of cardiovascular comorbidities in COPD must also be taken into account. In the Canary Islands, the most symptomatic COPD patients (GOLD 2017 groups B and D) have a 4-fold risk of IHD or heart failure (HF), and a 2-fold risk of cardiac arrhythmia, diabetes mellitus type 2 (DM2), HT and peripheral artery disease.<sup>8</sup> These results differ from observations reported in other populations: Kahnert et al.<sup>9</sup> found that in COPD in the United Kingdom, the most symptomatic patients had a risk of IHD of less than 2-fold, and that the risk of

<sup>☆</sup> Please cite this article as: Figueira Gonçalves JM. Patología cardiovascular en el paciente con enfermedad pulmonar obstructiva crónica de las islas Canarias. «El mojo picón de nuestras papas». *Arch Bronconeumol*. 2020;56:57–58.