

ARCHIVOS DE BRONCONEUMOLOGIA



www.archbronconeumol.org

Case Report

Spontaneous Resolution of an Inflammatory Pseudotumour of the Lung Subsequent to Wedge Biopsy[☆]

Vikas Maurya,^a Uday Aditya Gupta,^a Ravindra K. Dewan,^b Sudhir Jain,^c Ashok Shah^{a,*}

- ^a Department of Respiratory Medicine, Vallabhbhai Patel Chest Institute, University of Delhi, New Delhi, India
- ^b Department of Thoracic Surgery, Lala Ram Sarup Institute of Tuberculosis and Respiratory Diseases, New Delhi, India
- ^c OncQuest Laboratories New Delhi, New Delhi, India

ARTICLE INFO

Article history: Received 1 April 2012 Accepted 10 April 2012

Keywords: Inflammatory pseudotumour Lungs Spontaneous resolution Wedge biopsy

Palabras clave: Seudotumor inflamatorio Pulmones Resolución espontánea Biopsia en cuña

ARSTRACT

Spontaneous, complete resolution of inflammatory pseudotumour (IPT) of lungs is exceptionally rare. A 44-year-old male was referred for evaluation for «non resolving pneumonitis». He had cough and minimal expectoration for 5 months, chest pain, haemoptysis and fever for a fortnight. Computed tomography of thorax (CT-thorax) confirmed the presence of a homogenous mass with irregular borders in right middle lobe with areas of breakdown and air bronchogram. Transbronchial lung biopsy was suggestive of «plasma cell granuloma». Thoracotomy disclosed a hard mass in right middle lobe adherent to lower lobe, chest wall and mediastinum which could not be removed. A wedge biopsy confirmed IPT. Chest radiograph after 4 weeks revealed significant resolution. CT-thorax a year later showed fibrotic scar. Till date, there are only five reports documenting 6 patients with spontaneous resolution of IPT of lungs and in 4 this occurred within 3 months of an invasive diagnostic intervention.

© 2012 SEPAR. Published by Elsevier España, S.L. All rights reserved.

Resolución espontánea de un seudotumor inflamatorio del pulmón como consecuencia de una biopsia en cuña

RESUMEN

La resolución completa y espontánea de un seudotumor inflamatorio (STI) de los pulmones es excepcional. Un hombre de 44 años de edad fue derivado para la valoración de una «neumonía no resuelta». Refería tos y expectoración mínima durante 5 meses, al igual que dolor torácico, hemoptisis y fiebre durante 2 semanas. La tomografía computarizada (TC) de tórax confirmó la presencia de una masa homogénea de bordes irregulares localizada en el lóbulo medio derecho con áreas de dispersión y broncograma aéreo. La biopsia pulmonar transbronquial era sugestiva de un «granuloma de células plasmáticas». En la toracotomía se puso de relieve una masa dura localizada en el lóbulo medio derecho y adherida al lóbulo inferior, la pared torácica y el mediastino, cuya resección no fue posible. Una biopsia en cuña confirmó un STI. La radiografía de tórax, efectuada 4 semanas después, reveló una resolución sustancial. En la TC de tórax, realizada un año más tarde, se demostró una escara fibrótica. Hasta la fecha solo se han publicado 6 casos de pacientes con una resolución espontánea de PTI de los pulmones, y en 4 se describió al cabo de 3 meses de una intervención diagnóstica cruenta.

© 2012 SEPAR. Publicado por Elsevier España, S.L. Todos los derechos reservados.

Introduction

Inflammatory pseudotumor (IPT) of the lungs is a rare entity that, in general, is not part of the list of differential diagnoses for

E-mail address: ashokshah99@yahoo.com (A. Shah).

solitary pulmonary masses. Although it may seem to behave as a neoplasm because the lesion may be either extensive, multifocal or recurrent, it is considered a reactive process with an excellent prognosis.^{1,2} In 1939, Brunn³ described this clinical entity for the first time, and since then sporadic descriptions of clinical cases in published studies^{1,2,4,5} have characterized the disease.

In 1981, Mandelbaum documented for the first time⁵ the spontaneous resolution of an IPT, which is an exceptional phenomenon.⁵ Although in some publications in India there have also been reports of the existence of this disease, ⁶ spontaneous resolution has still not been documented. We present a 44-year-old male with this process

[☆] Please cite this article as: Maurya V, et al. Resolución espontánea de un seudotumor inflamatorio del pulmón como consecuencia de una biopsia en cuña. Arch Bronconeumol. 2012;49:31–4.

^{*} Corresponding author.

who experienced spontaneous resolution after open lung biopsy. The rarity of the said description in the literature encouraged us to submit this present case for publication.

Case Report

The patient is a 44-year-old male, with negative serology results for human immunodeficiency virus, who was sent to our institute for the evaluation of "unresolved pneumonitis". Over the course of the previous 5 months, the patient had experienced cough with minimal expectoration, and on occasion the sputum was yellowish. In the 2 weeks prior to being referred to our department, he had experienced fever, hemoptysis and pain in the right lower hemithorax. The fever was associated with anorexia and weight loss. The patient had an accumulated tobacco consumption of 30 pack-years, but at the onset of the illness he had stopped smoking. He had received several oral medications, although could not specify which ones, and had experienced no improvement. Physical examination revealed a middle-age man who was thin but without apparently poor condition. We observed nail clubbing and paleness. Dullness on percussion was detected in the right inframammary and infrascapular regions. Diaphragmatic excursion was reduced on the right side. Vesicular murmur was decreased in the same areas, but with no pathological noises.

Chest radiography revealed a well-defined homogeneous opacity in the right middle and lower areas, adjacent to the heart. Hemogram demonstrated leukocytosis (13,400 cells/mm³) with predominant neutrophilia, as well as microcytic hypochromic anemia. Hepatic and renal function tests were normal. Stains and sputum culture for Mycobacterium tuberculosis and other aerobic microorganisms were negative. Thoracic computed tomography (CT) of the chest demonstrated a solitary homogenous soft-tissue mass with irregular edges located in the right middle lobe, multiple air collections and an air bronchogram indicative of consolidation (Fig. 1A). CT-guided fine-needle aspiration cytology was not conclusive. Fiber optic bronchoscopy demonstrated a well-outlined carina with no endobronchial lesions. The liquid from the bronchoalveolar lavage was negative for *M. tuberculosis* and other aerobic microorganisms. The histopathologic study of the sample from the transbronchial biopsy demonstrated chronic inflammatory granulation tissue, rich in plasma cells and containing scarce neutrophils. The suspected diagnosis was plasma cell granuloma (Fig. 2A). After bronchoscopy, the patient experienced an increase in fever with purulent sputum and thoracic pain. These symptoms were associated with leukocytosis (19,100 cells/mm³) with a predominance of neutrophils, and sputum cultures and stains were negative for aerobic bacteria. Thoracic radiography revealed an increase in size of the opacity with areas of degradation. The patient responded well to the antibiotics administered. Six weeks after bronchoscopy, the patient underwent right posterolateral thoracotomy, which

revealed a hard mass in the right middle lobe that was adhered to the lower lobe, thoracic wall and mediastinum. Due to the adherent nature of the mass, a wedge biopsy was taken of the lesion, which demonstrated an accumulation of inflammatory cells with a predominance of lymphoplasmacytic cells. There was no mitotic activity (Fig. 2B). General characteristics confirmed the diagnosis of inflammatory pseudotumor. After thoracotomy, the patient manifested symptomatic and radiological improvement after 3 weeks. One year later, radiography revealed the resolution of the lesion, and chest CT showed a thin residual fibrotic band located in the right middle lobe (Fig. 1B).

Discussion

Inflammatory pseudotumor of the lung is a rare, locally-aggressive lesion that has an inflammatory composition and favorable prognosis.^{1,2,7–10} This entity is also known as "inflammatory myofibroblastic tumor", "histiocytoma", "plasma cell granuloma" and "xanthofibroma".^{1,2,7,10} Umiker and Iverson⁴ coined the term "post-inflammatory pseudotumor", which is perhaps the best to describe this entity. The review of recorded institutional cases estimated that the prevalence of pulmonary IPT is 0.7% in lung and bronchial tumors¹¹ and 0.04% in general thoracic surgery procedures.⁹ Apart from the lungs, IPT has been documented in other body locations.¹⁰

IPT of the lung is characterized by variable clinical presentations that range from incidental findings (asymptomatic, revealed by systematic chest radiography) to aggressive presentation, similar to neoplasms. 1,2,7–10 Common clinical characteristics include cough, chest pain, dyspnea, hemoptysis, fever, malaise and weight loss. 1,2 In children 12 and in adults 1,2 nail clubbing and hypertrophic osteoarthropathy have been reported. It has been documented that both processes resolve after the surgical excision of IPT. 1,12 Although the patient described was a carrier of nail clubbing, this was not inverted after the resolution of the lesion.

From a radiological standpoint, IPT is characterized by its variable presentation. In general, it presents as a solitary nodule or a well-defined lobulated mass, $^{1.8,10}$ while showing predilection for the lower lobe. 8,10 On chest CT, its aspect is non-specific and it is frequently associated with a pattern of heterogeneous attenuation as revealed with contrast. $^{1.2,8,10}$ Occasionally, it may present with consolidation, atelectasis, bronchiectasis, cavitations or associated lymphadenopathy. $^{1.2,8,10}$

More rarely, characteristics of local aggressiveness are observed. IPT can become dispersed in the pulmonary artery, left auricle, pleura and mediastinum, which requires major procedures like chest wall resection, pneumonectomy or post-surgery radiotherapy. Relapse has also been described, which is treated similarly. In a published series, the overall 5-year survival rate was 91% after resection. 9

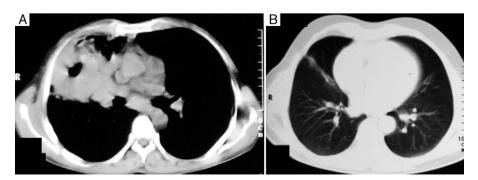

Fig. 1. (A) Computed tomography (CT) of the mediastinal window showing a mass with soft tissue density located in the right middle lobe with cavitation and surrounding consolidation. (B) CT of the lung window one year after wedge biopsy showing a linear fibrotic opacity in the right middle lobe.

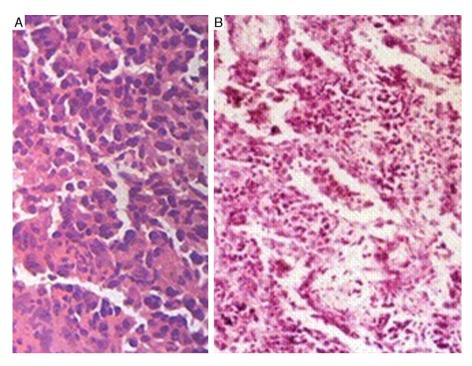

Fig. 2. (A) Transbronchial biopsy showing layers of plasma cells. (B) Open lung biopsy showing plasma cells and lymphocytes (hematoxylin and eosin stain).

Spontaneous resolution of this entity is an uncommon phenomenon. A search of the published studies in the *Medline/PubMed* database and other databases with keywords "lung", "inflammatory pseudotumor" and "spontaneous resolution" produced articles from 1956 to 2011. Afterwards, the references of these articles were located to search for additional pertinent articles. The search turned up five articles^{5,13–16} that documented six patients with spontaneous, complete resolution of IPT of the lung (Table 1). In addition, there was also a published case of a patient without documented complete resolution.⁵ Another published case demonstrated growth of the IPT being detained with no intervention and remaining stable for 2 years.¹⁷ In another patient, the IPT was completely resolved with corticosteroid treatment.

Table 1 summarizes the five publications that document six patients with spontaneous resolution. Out of the six patients, five were males.^{5,13–16} There were five adults,^{5,14–16} three of whom were over the age of 60,^{14–16} and one was a child.¹³ Cough was present in four^{5,14,16} out of five patients, while one remained asymptomatic.¹⁵ From a radiological standpoint, four patients^{5,13,16} presented solitary masses, one of which⁵ was also associated with an eccentric calcification, while two^{14,15} presented bilateral nodules. The diagnosis was established with thoracotomy⁵/video-assisted thoracoscopic surgery¹⁵ in three patients, while in one patient needle biopsy was fundamental¹⁴ and in another transbronchial lung biopsy was used.¹⁶ After the diagnostic intervention, in three^{13,15,16} of the six patients (for whom

 Table 1

 Summary of the Information Available on the Seven Patients (Including the Patient Described in This Present Article) With Spontaneous Resolution of Inflammatory Pseudotumor.

r seddotdillor.						
Age, Sex, Reference	Symptoms	Radiological Presentation	Diagnostic Method	Time Transpired Until Resolution ^a	Follow-up	Comments
38, female ⁵	Cough, chest pain	Mass in right upper lobe	Open thoracotomy biopsy	NA	5 years	Concomitant benign thyroid follicular adenoma
57, male ⁵	Cough, dyspnea	Right hilar mass, eccentric calcification	Open thoracotomy biopsy	NA	10 years	Total resolution over the years
9, male ¹³	Weight loss	Mass on the right side	NA	Significant resolution 6 weeks later	7 months	4.5 cm mass
65, male ¹⁴	Cough, dyspnea, and hemoptysis	Poorly-defined bilateral nodular densities on CT	Needle biopsy	3 months ^b	7 years ^b	Article in French ^c
62, male ¹⁵	Asymptomatic	Multiple bilateral nodules	Video-assisted thoracic surgery	Resolution after one month	NA	Plasma cells positive for IgG4, ^c article in Japanese ^c
72, male ¹⁶	Cough, fever and weight loss	Tumor in the left lower lung field	Transbronchial lung biopsy	Four weeks later, presence of only crust	NA	Article in Japanese ^c
44, male ^d	Cough, sputum, chest pain, hemoptysis, fever and weight loss	Mass in the right middle lobe with consolidation	Wedge biopsy	Significant resolution after 4 weeks; chest CT after 1 year demonstrated a residual crust	1 year	Firm suspicion in the transbronchial lung biopsy

NA: (information) not available.

^a Time transpired from diagnosis until documented resolution of the lesion.

^b Personal communication.

^c Only available as a summary.

^d Clinical case described in this case report.

information was available), at the end of a period of 4 weeks to 3 months there was an observed resolution of the symptoms together with substantial radiological resolution. The course of the follow-up (7 months to 10 years in three patients^{5,13}) transpired without incident.

The patient described experienced spectacular asymptomatic improvement in the third week and chest radiography, done after 4 weeks, demonstrated a notable resolution of the lesion. Follow-up CT one year later revealed complete resolution.

The reasons for the spontaneous resolution of this lesion are unknown. However, in four out of seven patients, including the patient of this case report, IPT was spontaneously resolved weeks after an invasive, bloody diagnostic procedure. The case described emphasizes the fact that the spontaneous resolution of this entity could possibly be triggered by the invasive nature of the diagnostic procedure and, consequently, it is prudent to observe patients who may potentially present this phenomenon before planning the surgical resection of the lesion.

Acknowledgement

The authors would like to express their thanks to Dr. Antoine Chucrallah for sending us details of the case report published in France. 14

References

- Bahadori M, Liebow AA. Plasma cell granulomas of the lung. Cancer. 1973:31:191–208.
- Berardi RS, Lee SS, Chen HP, Stines GJ. Inflammatory pseudotumors of the lung. Surg Gynecol Obstet. 1983;156:89–96.

- 3. Brunn H. Two interesting benign tumors of contradictory histopathology. Remarks on the necessity for maintaining the Chest Tumor Registry. J Thorac Surg. 1939;9:119–31.
- Umiker WO, Iverson LC. Post inflammatory tumor of the lung: report of four cases simulating xanthoma, fibroma or plasma cell granuloma. J Thorac Surg. 1954:28:55–62.
- Mandelbaum I, Brashear RE, Hull MT. Surgical treatment and course of pulmonary pseudotumor (plasma cell granuloma). J Thorac Cardiovasc Surg. 1981;82:77–82.
- 6. Singh RS, Dhaliwal RS, Puri D, Behera D, Das A. Inflammatory pseudotumour of the lung: report of a case and review of literature. Indian J Chest Dis Allied Sci. 2001;43:231–4.
- 7. Matsubara O, Tan-Liu NS, Kenney RM, Mark EJ. Inflammatory pseudotumors of the lung: progression from organizing pneumonia to fibrous histiocytoma or to plasma cell granuloma in 32 cases. Hum Pathol. 1988;19:807–14.
- Agrons GA, Rosado-de-Christenson ML, Kirejczyk WM, Conran RM, Stocker JT. Pulmonary inflammatory pseudotumor: radiologic features. Radiology. 1998:206:511–8.
- 9. Cerfolio RJ, Allen MS, Nascimento AG, Deschamps C, Trastek VF, Miller DL, et al. Inflammatory pseudotumors of the lung. Ann Thorac Surg. 1999;67:933–6.
- Narla LD, Newman B, Spottswood SS, Narla S, Kolli R. Inflammatory pseudotumor. Radiographics. 2003;23:719–29.
- Golbert SV, Pletnev SD. On pulmonary pseudotumours. Neoplasma. 1967:18:9–198.
- Pichler G, Eber E, Thalhammer G, Muntean W, Zach MS. Arthralgia and digital clubbing in a child: hypertrophic osteoarthropathy with inflammatory pseudotumour of the lung. Scand J Rheumatol. 2004;33:189–91.
- 13. Brown KC, McCarthy VP, Gaines T. Spontaneous resolution of a plasma cell granuloma in a 9-year-old. J Assoc Acad Minor Phys. 1998;9:31-4.
- Checrallah A, Riachi M, Slaba S. Inflammatory pseudotumors of the lung with spontaneous regression. J Med Liban. 2005;53:229–33 [Article in French].
- Tanabe N, Kato M, Yonemoto C, Koshimo Y, Goto S, Kawashima M. A case of IgG4related inflammatory pseudotumor of the lung. Nihon Kokyuki Gakkai Zasshi. 2008;46:894–8 [Article in Japanese].
- Sakashita K, Takamori M, Murata K, Wada A, Fujita A, Enatsu K. A case of IgG4positive inflammatory pseudotumor which rapidly resolved. Nihon Kokyuki Gakkai Zasshi. 2011;49:172-7 [Article in Japanese].
- 17. Bush A, Sheppard MN, Wahn U, Warner JO. Spontaneous arrest of growth of a plasma cell granuloma. Respir Med. 1992;86:161–4.