

ARCHIVOS DE BRONCONEUMOLOGIA



www.archbronconeumol.org

Recommendations of SEPAR

SEPAR Guidelines for Lung Cancer Staging[☆]

Julio Sánchez de Cos,^{a,*} Jesús Hernández Hernández,^b Marcelo F. Jiménez López,^c Susana Padrones Sánchez,^d Antoni Rosell Gratacós,^d Ramón Rami Porta^e

^a Sección de Neumología, Hospital San Pedro de Alcántara, Cáceres, Spain

^b Sección de Neumología, Hospital Nuestra Señora de Sonsoles, Ávila, Spain

^c Servicio de Cirugía Torácica, Hospital Universitario, Salamanca, Spain

^d Servicio de Neumología, Hospital Universitario de Bellvitge, Hospitalet de Llobregat, Barcelona, Spain

^e Servicio de Cirugía Torácica, Hospital Universitario Mútua de Terrassa, Terrassa, Barcelona, Spain

ARTICLE INFO

Article history: Received 16 June 2011 Accepted 27 June 2011 Available online 4 November 2011

Keywords: Lung cancer TNM-IASLC classification Staging

Palabras clave:

Cáncer de pulmón

Clasificación TNM-IASLC

Pautas de estadificación

ABSTRACT

The latest tumor, lymph node and metastasis (TNM) classification by the International Association for the Study of Lung Cancer (IASLC), based on the analysis of patients from all over the world, has incorporated changes in the descriptors, especially those regarding tumor size, while proposing new group staging. A new lymph node map has also been developed with the intention of facilitating the classification of the "N" component. SEPAR recommends using this new classification. As for the procedures recommended for staging, in addition to the generalized use of computed tomography (CT), it points to the role of positron emission tomography (PET) or image fusion methods (PET/CT), which provide a better evaluation of the mediastinum and extrathoracic metastases. Endobronchial ultrasound (EBUS) and esophageal ultrasound (EUS) for obtaining cytohistological samples have been incorporated in the staging algorithm, and it emphasizes the importance of precise re-staging after induction treatment in order to make new therapeutic decisions. Comment is made on the foreseeable incorporation in the near future of molecular staging, and systematic lymph node dissection is recommended with the intention of making a more exact surgical-pathological classification.

© 2011 SEPAR. Published by Elsevier España, S.L. All rights reserved.

Normativa SEPAR sobre estadificación del cáncer de pulmón

RESUMEN

La última clasificación tumor, ganglio, metástasis (TNM), elaborada por la Asociación Internacional para el Estudio del Cáncer de Pulmón (IASLC), basada en el análisis de pacientes procedentes de todo el mundo, introduce cambios en los descriptores, especialmente en lo referente al tamaño del tumor, y propone una nueva agrupación de estadios. También ha elaborado un nuevo mapa ganglionar que pretende facilitar la clasificación del componente "N". SEPAR recomienda utilizar esta nueva clasificación. En cuanto a los procedimientos recomendados para la estadificación, además del uso generalizado de la tomografía computarizada (TC), se señala el papel de la tomografía de emisión de positrones (PET) o los métodos de fusión de imágenes (PET/TC), que permiten una mejor evaluación del mediastino y de las metástasis extratorácicas. Se recomienda la incorporación de la ecobroncoscopia (EBUS) y ultrasonografía computancia de una reestadificiación precisa después del tratamiento de estadificación para tomar nuevas decisiones terapéuticas. Se comenta la previsible incorporación en el futuro próximo de la estadificación molecular y se recomienda la disección ganglionar sistemática con vistas a una más exacta clasificación quirúrgico-patológica.

© 2011 SEPAR. Publicado por Elsevier España, S.L. Todos los derechos reservados.

🌣 Please cite this article as: Sánchez de Cos J, et al. Normativa SEPAR sobre esta-dificación del cáncer de pulmón. Arch Bronconeumol. 2011;47:454–65.

- * Corresponding author.
- E-mail address: juli1949@separ.es (J. Sánchez de Cos).

1579-2129/\$ - see front matter © 2011 SEPAR. Published by Elsevier España, S.L. All rights reserved.

Introduction

More than 10 years have passed since the last publication of the SEPAR Guidelines on the Diagnosis and Staging of Lung Cancer (LC).¹ During these years, new procedures have been incorporated into clinical practice, among these being positron emission tomography (either isolated [PET] or integrated with computed tomography (PET/CT]), and the new endoscopic methods for obtaining samples from lymph nodes or other organs: endobronquial ultrasound (EBUS) and esophageal ultrasound (EUS). In addition, the International Association for the Study of Lung Cancer (IASLC) has recently completed a new edition of the classification) based on the detailed analysis of thousand of patients with LC from very diverse regions of the world.² This classification is quickly being adopted by practically all the societies interested in the study of LC.

Thus, we believe that it is justified to update the SEPAR recommendations on this important topic, although, due to reasons of space, we will limit ourselves to the aspects of staging, without dealing with the diagnosis itself. For the same reason, we also will not comment on the specific aspects of staging small-cell lung cancer (SCLC), although it should be mentioned that in the latest edition of the TNM classification its application is recommended for this type.

Current Staging of Lung Cancer

The anatomical TNM-stage classification provides us with a standardized description of lung tumors, compares results between different clinical studies and groups the patients into stages within which the prognosis and therapeutic strategies are similar. The international staging system of 1997 (5th edition) did not undergo any changes in 2002 (6th edition) and has remained untouched until 2009. It has been widely used in non-small-cell lung cancer (NSCLC) and to a lesser degree in SCLC, but its methodology has been criticized. Said system is based on the analysis of the database of one single institution and geographical region made up of 5319 surgically treated patients. It was constituted between 1975 and 1988, when many of the current imaging techniques or therapies were not yet used. All the tumors had clinical and pathological staging, but none of the descriptors T, N or M had been validated either internally or externally.

2009 IASLC Classification: TNM 7th Edition

In order to update and improve the 6th edition, the IASLC, in agreement with the International Union Against Cancer (UICC) and the American Joint Committee on Cancer (AJCC), created an International Staging Committee that retrospectively compiled the data of 100 869 patients. They were diagnosed between 1990 and 2000, clinically followed for at least 5 years and came from 45 different sources (registers, clinical assays, surgical and hospital series) in 20 countries. They met sufficient quality criteria so that 68 463 were analyzed with NSCLC and 13032 with SCLC; in total, 81495 received the following treatments: surgery 41%, chemotherapy 23%, radiotherapy 11%, and 25%, a combination of the three. The findings of the study that could constitute recommendations to change a T, N or M component were validated internally (by geographical region and type of database) and externally with patients from the Surveillance, Epidemiology and End Results (SEER) register from the United States.

Non-small-cell Lung Cancer

T Component

The patients without metastasis were evaluated and, although there was information about different aspects of the T component, only tumor size, existence of accompanying nodules and pleural dissemination could be analyzed in detail.³ The prognostic value of the tumor size was studied in patients with completely resected pathological T1 and T2 N0 M0 tumors who had not received adjuvant therapy. The statistical calculations determined three cutpoints at 2, 5 and 7 cm, which, in addition to the 3 cm, the border between T1 and T2, gave rise to 5 groups of tumors with significantly worse survival with larger tumor diameters. The groups and their 5-year survival rates were: $T1 \le 2 \text{ cm}$, 77%; T1 > 2 cm and \leq 3 cm, 71%; T2 > 3 cm and \leq 5 cm, 58%; T2 > 5 cm and \leq 7 cm, 49%, and T2 > 7 cm, 35%. This prognostic gradation was maintained when less selective patient populations were evaluated: clinical staging, incomplete resection and different lymph node affectation. With such arguments, it was decided to subdivide the T1 tumors into T1a $(\leq 2 \text{ cm})$ and T1b (>2 cm and $\leq 3 \text{ cm}$), and T2 tumors into T2a (>3 cm and $\leq 5 \text{ cm}$) and T2b (>5 cm and $\leq 7 \text{ cm}$). Likewise, the 5-year survival was compared between patients with T2 > 7 cm tumors and T3 tumors. Similar results were found in the different populations, except in the N0 cases with complete resection, in which it was verified that the survival was even higher in the T3 (41%) than in the T2 > 7 cm (35%), therefore it was decided to reclassify the latter as T3 (Table 1). When we analyzed the tumors that, with pathological staging, presented additional nodules, it was observed that: (a) the 5-year survival of the T3 (31%) was similar to the T4 classified as such due to the existence of an additional nodule or nodules in the same lobe as the primary tumor (28%); (b) the T4 due to other factors had the same survival as those classified as M1 due to an additional nodule(s) in a different homolateral lobe than the primary tumor (22%); and (c) the T4 due to pleural dissemination had a clearly worse prognosis (11% 5-year survival). For the new classification, it was therefore recommended to consider as T3 those tumors with additional nodule(s) in the same lobe as the primary tumor, to consider as T4 those tumors with additional nodule(s) in a homolateral lobe other than that of the primary tumor, and to include in the M category those tumors with pleural dissemination (Table 1).

N Component

As was expected, the decrease in survival as the lymph node affectation increased was confirmed, and significant differences were found in the 5-year survival rate in three large groups of patients: (a) with affectation of only one pathological N1 area (48%); (b) multiple pathological N1 areas (35%) or only one pathological N2 (34%); and (c) multiple pathological N2 areas (20%). As these findings could not be validated by geographical areas or T categories, changes are not recommended regarding the N component for the new classification.⁴

It should be kept in mind that these data came from surgical patients whose lymphadenopathic state was evidenced by systematic lymph node dissection, which, for the moment, in clinical staging is only possible with video-assisted mediastinoscopic lymphadenectomy (VAMLA) or transcervical extended mediastinal lymphadenectomy (TEMLA) (see ahead, *Procedures for staging with surgical techniques*).

M Component

The patients studied presented the following survival rates at 1 and 5 years: T4 any N M0, 53% and 16%; pleural dissemination, 45% and 6%; contralateral pulmonary nodule(s), 46% and 3%, and distant metastasis, 22% and 1%; in this latter case, with significantly lower survival rates than previously cited.⁵ With such references,

Table 1

International Staging System for TNM-stages, 2009 (7th Edition).

International Staging System for TNM-stage	s, 2009 (7th Edition).								
1. TNM DESCRIPTORS									
T (Primary Tumor)									
• TX									
Primary tumor that cannot be evaluated, o	or tumor proven by the exist	tence of malignant tumor cells i	in sputum						
or bronchial lavage that is not seen by in	naging techniques or bronc	hoscopy							
• T0									
No evidence of primary tumor									
• Tis									
Carcinoma in situ									
• T1									
Tumor ≤3 cm at the largest diameter, surr	ounded by lung or visceral j	oleura, without bronchoscopic e	evidence						
of invasion proximal to the lobar bronch	nus (i.e. no invasion of the m	ain bronchus) ^a							
• T1a	Tumor $\leq 2 \text{ cm}$ at its largest diameter								
• T1b		Tumor > 2 cm but \leq 3 cm at its largest diameter							
• T2									
Tumor >3 cm but ≤7 cm at its largest diam	eter or tumor with any of tl	ne following characteristics (The	e T2 tumors						
with these characteristics will be classified	l as T2a if their diameter is \leq	5 cm): affects the main bronchu	1s, 2 cm or						
more from the main carina; invades the	visceral pleura; associated	with atelectasis or obstructive p	pneumonitis						
that extends to the hilar region but does	s not affect the entire lung								
• T2a			Tumor >3 cm but \leq 5 cm at its largest diameter						
• T2b	Tumor >5 cm but \leq 7 cm at its largest diameter								
• T3									
<i>Tumor</i> >7 cm or any size that directly inva	les any of the of the followi	ng structures: chest wall (inclue	ding tumors						
of the superior sulcus), diaphragm, phre									
than 2 cm form the main carina but not	<u> </u>		neumonitis						
of the entire lung or existence of tumor n	odule(s) separated from the p	primary tumor, in the same lobe							
• T4									
Tumor of any size that invades any of the	following structures: media	stinum, heart, large blood vesse	els, trachea,						
trachea, recurrent laryngeal nerve, esop	hagus, vertebral body, carin	a; or existence of tumor nodule(s	s) separated						
from the primary tumor, in a lobe other th	an the homolateral lung								
N (regional lymph nodes)									
• NX									
The regional lymph nodes cannot be evalu	lated								
• N0									
There are no regional lymph node metasta	ises								
• N1									
Metastasis in intrapulmonary and homola	teral hilar and/or homolater	ral peribronchial lymph nodes							
• N2									
Metastasis in the subcarinal and/or homolateral mediastinal lymph nodes									
• N3									
Metastasis in supraclavicular, contralatera	l or homolateral scalene, co	ntralateral hilar, or contralatera	al mediastinal						
lymph nodes									
M (distant metastasis)									
• MX									
The distant metastases cannot be evaluate	ed								
• M0									
There are no distant metastases									
• M1									
There are distant metastases									
• M1a									
Existence of tumor nodule(s) separated from		of the contralateral lung; tumor	r with pleural						
nodules or malignant pleural (or pericard	ial) effusion [®]								
• M1b									
There are distant metastases									
2. Stages									
Hidden carcinoma	TX	NO	M0						
Stage 0	Tis	NO	MO						
Stage IA	T1 a,b	NO	MO						
Stage IB	T2a	NO	M0						
Stage IIA	T1 a,b	N1	M0						
	T2a	N1	M0						
	T2b	NO	M0						
Stage IIB	T2b	N1	M0						
	T3	NO	M0						
Stage IIIA	T1,T2	N2	M0						
	T3	N1,N2	M0						
	T4	N0,N1	M0						
Stage IIIB	T4	N2	M0						
	Any T	N3	MO						
Stage IV	Any T	Any N	M1a,b						

Note: The changes from the previous TNM classification are in italics.

^a The very uncommon superficial dissemination of a tumor of any size with its invasive component limited to the bronchial wall, which may extend proximally until the main bronchus, is also classified as T1.

^b The majority of pleural (and pericardial) effusions associated with lung cancer are due to the tumor. However, there are some patients in whom multiple cytopathologic studies of the pleural (or pericardial) liquid are negative for tumors, the liquids is not bloody and is not an exudate. When these elements and the clinical judgment indicate that the effusion is not related with the tumor, the effusion should be excluded as a staging element and the patient should be classified as T1, T2, T3 or T4.

it was decided to subdivide the M component into M1a (presence of pleural dissemination or contralateral pulmonary nodule(s)) and M1b (distant metastasis) (Table 1).

Stage Grouping

Knowing the previous arguments for reorganizing some sections of the T and M components, a sophisticated statistical study was carried out with 17,726 patients whose tumors were better staged.² The different survival curves for each stage were obtained, which, without overlapping among them, presented worse levels as the tumor extension increased. This confirms the new stage grouping (Table 1), whose 5-year survivals for each stage were, according to clinical and pathological staging, respectively, the following: IA, 50% and 73%; IB, 43% and 58%; IIA, 36% and 46%; IIB, 25% and 36%; IIIA, 19% and 24%; IIIB, 7% and 9%, and IV, 2% and 13%.

Small-cell Lung Cancer (SCLC) and Carcinoid Tumors

The International Staging Committee of the IASLC has confirmed that the survival of patients with SCLC worsened as the T and N categories increased.⁶ It was also observed that, except in stage IIA, which had only 55 patients for analysis, the 5year survival worsened as the stage progressed: IA, 38%; IB, 21%; IIA, 38%; IIB, 18%; IIIA, 13%; IIIB, 9%, and IV, 1%. Based on this, the proposal to use the TNM system for staging SCLC was confirmed.

Even though the 6th TNM classification specified that it was not applicable to carcinoid tumors, several studies have used it, finding prognostic differences among the stages. The IASLC has also confirmed that those classified as stage I lived significantly more than those in stage II, and these significantly more than those in stages III–IV; therefore, the new TNM classification of 2009 is recommended to describe the extension of these tumors.⁷

Limitations of the 2009 TNM Classification

The main limitations are derived from the retrospective character of some databases that were not designed to study the TNM classification and lack precise anatomical details about the tumor extension, the number and lymph node stations affected or the differences between the different forms of M1 disease. For this reason, the IASLC itself has initiated a prospective project aimed at once again updating the TNM classification in 2016, validating all the T, N and M descriptors, especially those who have not been until now. Thus, a large international database is being constituted that, correcting the geographical omissions and disproportions in the therapeutic modalities, includes patients with non-small-cell tumors, small-cell tumors and their neuroendocrine subtypes.

New Lymph Node Map

The IASLC has proposed a new lymph node map⁸ that has received international and multidisciplinary consensus which reconciles the differences between the map of Naruke and that of the Japan Lung Cancer Society with the map of Mountain and Dresler. The IASLC map maintains the lymph node stations of the other maps, but it also groups those that are anatomically proximal in lymph node areas in order to make the lymph node classification easier, especially in patients who will not undergo surgery. In this map, all the lymph node stations are defined by anatomically precise limits that are easy to recognize with imaging techniques and inspection during invasive explorations or thoracotomy. The innovations of this lymph node map are:

 The creation of a supraclavicular lymph node area that includes the supraclavicular, lower cervical (caudal on the lower edge of the cricoid cartilage) and the suprasternal fossa lymph nodes. If these lymph nodes are invaded by a tumor, they are classified as N3, regardless of the side of the tumor.

- The widening of the subcarinal lymph node station. It now includes all the lymph nodes from the tracheal bifurcation until the upper edge of the lower left lobar bronchus and the lower edge of the intermediary bronchus. If they are affected by tumors, these lymph nodes are classified as N2. This new subcarinal station includes lymph nodes that before, at least according to the Japanese map, were hilar (adjacent to the lower sides of the main bronchi), that could be classified as N1 or N3, depending on the side of the tumor. The larger size of this subcarinal station will mean an increase in N2 tumors in detriment of N1 and N3 tumors.
- The incorporation of precise limits for station number 10, the hilar station, which facilitates the prospective collection of data in order to clarify the prognostic role of this station, whose placement on other maps has always been controversial.
- The shift in the midline of the upper mediastinum from the tracheal anatomical midline to the left paratracheal margin exclusively affects the upper and lower right and left paratracheal stations. This modification implies that the affected lymph nodes that are to the left of the anatomical midline, but to the right of the new left paratracheal line, will be N2 for tumors of the right lung, but N3 for those of the left lung.

Procedures for Non-invasive Staging

Symptoms and Clinical Signs: Chest Radiography

Without going into great detail, it is useful to remember their usefulness in staging. Detailed anamnesis and physical examination can provide significant data about the degree of extension of the disease, which would allow for a substantial simplification of the tests to be done later. Thus, dysphonia, superior vena cava syndrome, Horner's syndrome or thoracic pain often reflects the invasion of anatomical structures adjacent to the lung which usually contraindicate surgical treatment. Equally, neurological symptoms or intense, persistent bone pain should lead us to suspect the existence of distant metastasis, has relevant therapeutic and prognostic implications. Chest radiography is usually the first test to give a high-probability suspicion of the existence of LC. In addition to its diagnostic value, the detection of pleural effusion, destruction of vertebra or ribs, mediastinal invasion, etc., can be decisive for establishing the degree of extension and notably simplify the process of staging.

Thoracic Computed Tomography (CT)

After chest radiography, CT is usually the next imaging test to provide relevant information in the staging process. Its performance and limitations in the diagnosis of LC have been extensively studied and are well-known^{9,10} (Table 2). Regarding the primary tumor (T), CT is still the best method for the overall anatomical study of the thorax. It obtains detailed information about the size, location, and anatomical relationships with neighboring structures of tumors and can detect very small nodules that would normally not be detectable with chest radiography. As for the invasion of the chest wall, there is a reported sensitivity (SEN) of 83% and specificity (SPC) of 80%, but the only truly reliable sign of invasion is bone destruction.⁹ With regards to the invasion of the mediastinum by the tumor, some criteria predict resectability with a distance between the mass and the mediastinum ≤ 3 cm, the visualization

Table 2

Diagnostic Performance of Several Tests in the Staging of LC.

	SEN %	SPC %	NPV %	PPV %	Accuracy %	Prevalence %
2a. Initial evaluation of the mediastinum—imaging tests						
CT ^{10,18}	47-54	84-88	47-96	30-95	63-83	28
PET ^{10,18}	50-89	77-90	50-100	43-100	69-89	29
PET/CT ^{11,13,21}	47-89	60-100	85-99	37.5-100	62–93	52
2b. Initial evaluation of the mediastinum—invasive tests						
Blind TBNA ²¹	78	99	-	-	-	75
Linear EBUS FNA ^{13,24,25,27}	79-95	99-100	86-99	100	97-98	53.2
EUS ²⁹	78-87	96-98	73-83	97-99	-	61
Mediastinoscopy ³⁵	86	100	90	100	94	36
Extended cervical mediastinoscopy for left LC ³⁶⁻³⁹	62-83	100	89-97	100	91-98	-
VAMLA ^{41,42}	100	100	100	100	100	-
TEMLA ⁴¹	96	100	97	100	98	-
2c. Evaluation of extrathoracic metastases						
CT ¹²	18	98	89	71	88	-
PET ¹²	50-79	75-100	89	75	89	-
PET/CT ¹²	92	98	98	89	97	-
EUS ³¹	85-93	100	-	-	97–99	-
2d. Re-staging ^a of the mediastinum—performance of several tests						
CT ⁴⁶	59	62	53	66	60	-
PET ⁴⁶	71	69	64	75	70	-
PET/CT ⁴⁶	77	92	75	93	83	-
EBUS/FNA ⁵¹	75-77	100	18-22	100	-	76-79
Mediastinoscopy (without previous mediastinoscopy)44	81	100	-	-	91	
Re-mediastinoscopy (with previous mediastinoscopy)45-48	29-71	100	52-79	100	60-88	
Video-assisted thoracoscopy ⁵⁰	75	100	76	100	-	
TEMLA ⁴⁹	95	100	97	100	98	

CT: computed tomography; PET: positron emission tomography; TBNA: transbronchial needle aspiration; EBUS FNA: endobronquial ultrasound-guided fine needle aspiration; EUS: esophageal ultrasound; VAMLA: video-assisted mediastinoscopic lymphadenectomy; TEMLA: transcervical extended mediastinal lymphadenectomy.

^a After induction therapy.

of a fatty layer between the structures, or a contact angle between the mass and the aorta of less than 90°. Contrarily, the radiological signs suggesting invasion of the mediastinal structures that would implicate unresectability are not very reliable and it is not acceptable to rule out surgery based on such findings.⁹

Mediastinal Lymph Node Affectation (N)

In general, a diameter of 1 cm at the shortest point is accepted as the upper limit of normal, although this criterion is not useful to discern between malignant and benign lymph nodes.^{9,10} Around 40% of mediastinal lymph nodes suggestive of malignancy according to CT are benign, and 20% of those that are apparently benign are not in the end. Even among patients in clinical stage 1A, 5%–15% will show lymph node affectation in the surgical-pathological examination.¹⁰ These limitations in diagnostic performance (Table 2) mean that the CT findings need to be confirmed with other more reliable tests.

Distant Metastasis (M)

Liver and suprarenal glands. Isolated hepatic metastases are not frequent in NSCLC, but are in SCLC. The suprarenal glands are a frequent location for metastases, although their differentiation with benign adenomas often requires obtaining cytohistological samples. Therefore, during the same exploration, both chest and upper abdominal CTs are usually performed. As for the search for possible extrathoracic metastases, the recommendations are commented further ahead.

Positron Emission Tomography (PET and PET/CT)

PET, a diagnostic modality based on the greater metabolic activity of the neoplastic cells, provides information of interest

about tumor biology, but its capacity for spatial resolution is less than that of CT. As for the threshold of normality for the so-called standard uptake value (SUV), each center should establish its own cut-point. The development of PET/CT, which integrates the images of both procedures into one single exploration, improves diagnostic accuracy.^{11,12} For the evaluation of the mediastinum, said efficacy is higher than that of CT (Table 2), although it varies depending on the type: thus, for adenocarcinoma, the PPV of PET/CT is 50%, and the NPV is 77.8%; meanwhile, for squamous carcinoma said levels are 23.1% and 96.3%, respectively.¹³

Nevertheless, the high captation of glucose in benign processes such as granulomas and infections causes a rate of false positive results (FP) of 20%–25%. It is therefore recommended to confirm such findings by obtaining cytohistological samples before rejecting the option of surgery in a patient who is a potential candidate. Contrarily, given a negative PET result in the mediastinal evaluation, it is considered acceptable to proceed with the intervention without previous invasive tests, with the following exceptions: (a) centrally located tumors, usually in contact with the mediastinum; (b) tumors with low metabolic activity; (c) apparent N1 affectation; or (d) when CT detects lymph nodes with tumors whose smallest diameter is >15 mm; in this latter situation, a metaanalysis revealed a post-test probability for tumor affectation of 21%.^{14,15}

The PET or PET/CT results, given their high SEN for detecting distance metastasis, can be relevant for modifying the therapeutic plan, especially to avoid unnecessary thoracotomies.¹⁶ On the other hand, in patients who are candidates for radiotherapy, PET/CT can better outline the area to be radiated.¹⁷ Thus, its use is recommended for patients with clinical stages 1A–IIIA, provisionally subsidiaries for radical treatment, even though its usefulness in stage IA is less evident.¹⁰

Search for Extrathoracic Metastases

A careful clinical evaluation is still the best method for the prediction of metastases. Non-specific symptoms, such as weight loss, asthenia, and osteomuscular pain or other more specific symptoms, such as subtle changes in mood or mild loss of strength in a limb, as well as biochemical or hematological alterations that are unexplained by any other reason (hypercalcemia, hypoalbuminemia, high LDH, anemia, etc.), are associated with the presence of metastasis. The diagnostic imaging tests are guided by the location of the present symptoms or signs. Thus bone pain justifies performing a gammagraphy, which has a SEN of 87% and an SPC of 67% for detecting bone metastasis.¹⁰ Given the frequent existence of degenerative or posttraumatic lesions, it is not rare to find doubtful images, in which case PET can be useful, as it is highly exact with SEN, SPC, PPV and NPV above 90%.9 PET, or PET/CT, are more resolute than CT for discerning hepatic or suprarenal lesions, especially when they are large, in which case the exactness is close to 100%. In lesions with a diameter of <15 mm, the performance is much lower. In addition to its greater diagnostic efficacy in the usual locations, PET can detect metastases or other primary tumors in unsuspected places, such as the gastrointestinal tract, bladder, soft tissue, etc. Recent publications demonstrate that PET/CT could improve the performance of isolated PET or CT, although 15% of the abnormal images are classified as indeterminate.^{12,18}

Table 2 summarizes some results from said studies, although the levels of NPV could be overestimated due to limitations in the follow-up derived from the short time that has passed since the introduction of PET/CT. The systematic practice of this test improves staging by detecting distance metastases left hidden after conventional staging (from 8% in patients in provisional stage I until 24% in stage III, using PET/CT), reducing in this manner the number of useless thoracotomies.¹⁶

But it is not free of disadvantages, as the existence of false positive (FP) results often requires carrying out risky procedures in order to obtain cytohistological confirmation of a lesion that finally turns out to be benign. In general, except for overwhelming clinical and radiographic evidence, the findings of images suggestive of metastasis, especially when it is a single, focal hypercaptation, should not lead to the exclusion of the patients from potentially curative treatments if histological confirmation of malignancy is not obtained.¹⁸ On the other hand, it must be remembered that, in some cases, the confirmation of a single metastasis (suprarenal or cerebral) does not necessarily imply renouncing surgical treatment of the primary tumor, as it could also be removed.⁸

With regards to the diagnosis of cerebral metastases, cranial CT or magnetic resonance imaging (MRI) should be carried out in cases with any suspicious neurological symptoms or signs, as well as in asymptomatic stage III patients in whom the possibility of aggressive treatment (surgery or thoracic radiotherapy) is considered.¹⁹ In earlier stages, although the indication is more arguable, given the greater incidence in the non-squamous types (even up to 20%), it seems recommendable.

Thoracic MRI

Its use is recommended only under special circumstances, such as in tumors of the *sulcus superior* due to its superiority over CT for evaluating the invasion of the brachial plexus, the mediastinal vessels or the vertebral body. In such cases the diagnostic exactness for evaluating the tumor extension can reach 94%, compared to 63% with CT.⁹

Procedures for Non-surgical Invasive Staging

Endoscopic explorations, both digestive and respiratory, are used for obtaining cytohistological samples from the mediastinal lymph nodes using fine-needle aspiration (FNA). Transbronchial aspirations can be done with two methods: blind (transbronchial needle aspiration [TBNA]) or real-time ultrasound-guided (endobronchial ultrasound [EBUS]). Transbronchial aspiration can access the high mediastinal (2, 3p and 4), subcarinal (7) and the intrapulmonary hilar (10) and lobar (11) stations. Transesophageal TBNA (EUS-TBNA) is done with ultrasound control in real time and can reach the lower left paratracheal (4L), frequently the subaortic (5) and all the lower mediastinal (7, 8 and 9) stations. On some occasions, if the adenopathy is located relatively posterior, it is possible to also access 4R, 2R and 2L. EBUS and EUS-TBNA of mediastinal lesions are safe procedures that can be done on an outpatient basis. No important complications have been described in the needle aspiration of mediastinal adenopathies.²⁰

Although there is no consensus about the standards for endoscopic ultrasound explorations, it would be recommendable to: (1) explore and aspirate all the suspicious lymph nodes seen on PET-CT, sequentially ruling out N3, N2 and N1; and (2) explore the N3 lymph node stations in all the cases with the intention for radical curative treatment, and aspirate the lymph nodes \geq 5 mm in diameter. Recent studies indicate that we should consider the result of the endoscopic ultrasound negative when no evidence for malignancy is found after 3 aspirations with the presence of lymphocytes in the perioperative cytological examination. Likewise, if the sample is contaminated, necrotic, insufficient or bloody, it should be considered indeterminate, and the negativity for malignant cells should be confirmed by means of surgical techniques.

Blind Transbronchial Needle Aspiration (TBNA)

In a systematic review of 17 studies, it has been established that TBNA has a SEN of 78%, a SPC of 100% and an FN rate of 28%.²¹ The diagnostic accuracy only comes close to ultrasound-guided needle aspiration in the subcarinal station; in the rest, its performance is poorer (58% vs 84%).²² When cost-efficient criteria are introduced, TBNA is less recommendable than endo-scopic ultrasound techniques and mediastinoscopy (MED) when the prevalence of mediastinal lymph node affectation is higher than 25%.²³

Endobronchial Ultrasound (EBUS)

In a meta-analysis centered on the staging of LC by EBUS, a total of 11 studies were reviewed, including 1299 patients.²⁴ The total SEN was 93% and the total SPC was 100%, with a mean prevalence of 53.2%. The analysis by subgroups shows that the selection of patients with abnormal lymph nodes on CT or PET and the availability of immediate cytopathologic diagnosis are independent factors that increase the total SEN to 94% and 97%, respectively. In the absence of immediate cytohistological diagnosis, the diagnostic performance depends on the number of needle aspirations done per lymph node. SEN is 69.8%, 83.7%, and 95.3% for the first, second and third aspirations, while the NPV is 86.5, 92.2, and 97.6%, respectively.²⁵

The high diagnostic precision of EBUS for mediastinal lymph node staging even holds true for lymph nodes with a diameter <1 cm. In a study of 100 patients with normal lymph nodes on CT (diameter between 5 and 10 mm; mean, 8.1 mm) a SEN was obtained of 92.3% and a SPC of 100%, with a NPV of 96.3%.²⁶ In all, surgical controls were carried out using thoracotomy (85%) or MED (15%). And in a second study with 100 patients with LC and PET with a morpho-metabolically normal mediastinum, EBUS-TBNA had a SEN of 89%, a SPC of 100% and a NPV of 98.9% in the detection of lymph node metastases.²⁷

Data have not been published for the cost-efficiency analysis, although it can save between 30% and 56% of mediastinoscopies.²⁸

Endoscopic Ultrasound (EUS)

In a meta-analysis grouping 18 studies, it was concluded that the total SEN of the technique is 83% and total SPC 97%. When the examination is done in patients with pathologic CT, the SEN increases to 90%, with a SPC of 97%.²⁹ It is possible to aspirate lymph nodes in patients with normal mediastinum on CT (diameter < 1 cm), with a SEN between 50% and 61% and a SPC between 98% and 100%.³⁰

EUS-TBNA can also detect sub-diaphragmatic metastases (left suprarenal gland, lymph nodes of the celiac trunk and liver)³¹ and evaluate the presence of mediastinal invasion by the tumor (T4) with much more precision than with radiological techniques (SEN, 98%; SPC, 98%; FN, 1%, and FP, 30%).³²

In a comparative randomized study, between MED and systematic EUS-TBNA in 104 patients candidates for surgery, it was demonstrated that the latter alternative reduced the number of unnecessary thoracotomies from 25% to 9%.³³

Global Mediastinal Ultrasound Exploration

The combination of EUS-TBNA and EBUS-TBNA enables complementary access to all the mediastinal lymph node stations, except the 6th. The SEN of this combination is 93%, with a NPV of 97%. In a cost analysis model from the year 2007 and according to the standards of American health insurance providers, it was estimated that the combination of EBUS and EUS is more cost-efficient than MED with the prevalence of affected lymph nodes over 32.9%. Under this percentage, the most cost-efficient approach is EUS.²³

Procedures for Staging With Surgical Techniques

Mediastinoscopy (MED), Mediastinotomy, Extended Cervical Mediastinoscopy (ECM) and Video-assisted Thoracoscopy

The two most recent guidelines for clinical practice^{13,21} about the clinical staging of LC coincide in recommending, with a degree of recommendation 1B,²¹ the cytohistological confirmation of the radiological or metabolic alterations that suggest mediastinal lymph node affectation. Both guidelines, completed before recent publications about the performance of EBUS²⁷ and EUS,²⁹ also recommend a minimally invasive surgical technique if this confirmation was done with an endoscopic technique and the results of the cytohistological study of the sample were either negative for malignancy or inconclusive.

In these cases, the most widely used surgical technique is MED. It can explore the right and left, upper and lower paratracheal lymph node stations as well as the subcarinal station. The minimal acceptable requirement for MED is the biopsy of at least one lymph node of the lower right and left paratracheal and the subcarinal stations.¹³ If the tumor is on the left, it is necessary to extend the exploration to the subaortic and para-aortic lymph node stations, especially if the tumor is hilar or of the upper lobe. Both the left parasternal mediastinotomy and the ECM give access to these two lymph node stations. The experience with 739 systematic mediastinotomies for staging left LC demonstrated the increase in positive explorations, the systematic sampling of the mediastinal fat when no lymphadenopathies are found at these levels reveals

neoplastic infiltration in 6% of the cases.³⁴ Systematically carried out in combination in patients who are candidates for lung resection, left parasternal MED and mediastinotomy or ECM reach the following results: SEN 86%; SPC 100%; diagnostic accuracy 94%; PPV 100%, and NPV 90%.³⁵ When these explorations are negative, the possibility for finding metastasized lymph nodes in the lower mediastinal lymph node stations is very low (1.2% of cases)³⁵; therefore its systematic exploration with thoracoscopic or ultrasound-guided transesophageal needle aspiration, when the imaging techniques are normal, would not be indicated. The rate of complications of these explorations is around 3%, and the mortality rate is around 0.1%.

There are few publications about ECM as a substitution for left parasternal mediastinotomy for staging left LC, but the results are very homogeneos.^{36–39} It is a valid alternative to left parasternal mediastinotomy with no specific associated complications. Its high NPV is relevant for indicating lung resection without the need for induction treatment.

Thoracoscopy, with or without video-assistance, provides a complete exploration of the pleural cavity and the ipsilateral mediastinum, if there are no pleural adherences that impede it. Under ideal conditions, it gives access to the lower right paratracheal, hilar, subcarinal and paraesophageal lymph node stations and the lower lung ligament on both sides, as well as the subaortic and para-aortic stations on the left side. Compared with MED, it has the disadvantage of being a unilateral exploration, and therefore it cannot rule out N3 affectation, except when both hemithoraces are explored. It is useful in the study of accompanying pleural effusions in order to confirm or rule out pleural affectation, and in the diagnosis of lung nodules if their peripheral location allows them to be biopsied or removed by means of atypical lung resection. Its use before thoracotomy, associated with pericardioscopy, can identify causes of unresectability and avoid exploration thoracotomies in 10% of patients.⁴⁰

The adaptation of a video camera to the mediastinoscope has made the technique evolve in an unexpected way. Two methods of mediastinal lymphadenectomy by video-assisted MED have been described, which are equivalent to mediastinal lymph node dissection performed by thoracotomy. These are video-assisted mediastinoscopic lymphadenectomy (VAMLA)^{41,42} and transcervical extended mediastinal lymphadenectomy (TEMLA)⁴³ (Table 2). It is interesting to note that, in the last 150 TEMLA, all the diagnostic parameters were 100%.

All these techniques are also useful for re-staging and are indicated in the pre-operative evaluation of second primary tumors, recidivated tumors and, currently more frequently, in the evaluation of tumor response after induction treatment in cases of locally advanced LC. For this latter indication, Table 2 summarizes the results of MED for re-staging without previous MED,44 re-mediastinoscopy (REMED),⁴⁵⁻⁴⁸ TEMLA⁴⁹ and video-assisted thoracoscopy.⁵⁰ In the case of MED for re-staging without previous MED, it is logical that the levels are higher than those of REMED, as the upper mediastinum is not altered by the adherences of the first surgical procedure. The results of REMED are very homogeneous when done systematically. Only one series stands out due to its low SEN and low NPV. However, in that series, in more than 60% of patients, in REMED the subcarinal lymph nodes were not biopsied, which are the most affected lymph nodes together with the lower right paratracheal nodes. TEMLA has the best values for re-staging, but it must be kept in mind that, in these cases, the staging was done by means of EBUS. Therefore, there were no mediastinal adherences, which are what complicate REMED. Last of all, video-assisted thoracoscopy has been used very little in re-staging, but the results of this unique multicentered study⁵⁰ indicate that they may be comparable to those of REMED.

Re-staging

Although the combination of chemotherapy and thoracic radiotherapy (TRT) is the treatment indicated in the majority of patients with mediastinal tumor affectation, N2, some with favorable circumstances for foreseeable lobectomy can benefit from surgical resection, as long as the induction treatment achieves complete histological remission of the mediastinal lymphadenopathies. The persistence of tumors in said lymphadenopathies is generally considered a contraindication for surgery. From here stems the crucial importance of a precise evaluation of the lymph node response to induction treatment. CT can detect changes in tumor size that take place after induction treatment, but even in cases of large reductions in the post-chemotherapy tumor volume, clones of viable malignant cells often persist. On the other hand, it is also known that residual masses of considerable volume can be constituted by fibrotic tissue alone. In this regard, PET and PET/CT have recently demonstrated greater preciseness in the evaluation of the response to treatment, although the diagnostic performance is substantially less than in initial staging (Table 2). Thus, it is essential to obtain a cytohistological sample from the mediastinal lymph nodes after induction treatment. EBUS has a SEN of 76% and a SPC of 100% for analyzing the response to induction chemotherapy. However, its NPV is 20%, which requires surgical confirmation.⁵¹ Stigt et al., in a group of 26 patients who received induction chemotherapy and confirmation by EUS, obtained a NPV of 91.6%.⁵² To date, there are no studies on combined endoscopic re-staging.

After evaluating the recent information about the performance of several tests, Fig. 1 recommends lines of action adapted to the available means. Algorithm B, although not optimal, may still be the only option available in some centers.

Pathological Staging

Correct tumor and lymph node pathological classification is very important to provide a prognosis, indicate adjuvant treatment and carry out comparisons in clinical studies.

Surgical Pathological Staging

Evaluation of T Tumor Affectation

During surgery, histological samples should be taken from the anatomical structures that are suspicious macroscopically of tumor invasion and that modify the T classification of the tumor. The study will be intraoperative and, if positive, the extension of the necessary resection may vary. Although these situations should be evaluated pre-operatively, in certain T4 affectations complete resection of the tumor, from the tracheal carina, laryngeal nerve or vertebral body, can be achieved.

In these cases, the N2 affectation should also be excluded intraoperatorily.⁵³ Patients with a satellite nodule in the same lobule of a diagnosed LC do not require intraoperative investigation.⁵⁴ Finally, if during surgery another tumor is found in a different lobe, both tumors should be treated once N2 affectation is also excluded intraoperatively.⁵⁴

Evaluation of the N Lymph Node Affectation

The best way to classify lung resection is intraoperative lymph node staging. The impact of lymph node affectation in the prognosis makes it easier to make decisions about the indication of adjuvant treatments. It is considered a key element to consider surgery and it is an essential requirement in surgical quality control.⁵⁵ The techniques used go from simple inspection to *en bloc* bilateral lymphadenectomy. The extension of the lymph node evaluation will

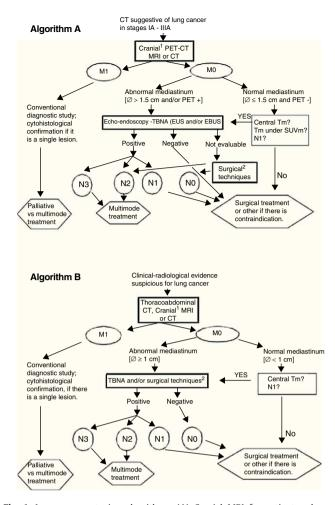

Fig. 1. Lung cancer staging algorithms. (A) Cranial MRI for patients who are candidates for radical treatment in stage III. (B) Surgical techniques: mediastinoscopy, mediastinotomy, extended cervical mediastinoscopy, thoracoscopy, transcervical extended mediastinal lymphadenectomy (TEMLA) and video-assisted mediastinoscopic lymphadenectomy (VAMLA). *Notes*: (a) EBUS results will be considered negative only if, after at least three needle aspirations with presence of lymphocytes, no malignant cells are observed; (b) algorithm B may be acceptable in centers without accessibility to PET, EBUS or EUS; (c) The limit of 1.5 cm for the size of the mediastinal lymph nodes in algorithm A is based on a meta-analysis (see text and Ref. 14). The 1-cm limit (algorithm B) is traditionally used.

depend on the prognostic implications, the possible inclusion in complementary treatments, even on the possibility of local relapse of the disease. The balance between the risk of an exhaustive and extensive exploration with the associated morbidity and the correct classification of the lymph node affectation should guide any and all decision-making.

The clinical assay of the American College of Surgery Oncology Group (ACOSOG Z0030)⁵⁴ designed for determining the effect of lymphadenectomy on survival in patients operated on due to LC did not demonstrate differences in the morbidity and mortality between lymphadenectomy and lymph node sampling. Although the results of this study on survival have still yet to be communicated, a meta-analysis, carried out by Wright et al.⁵⁶ with 3 clinical assays with few patients and important methodological limitations, suggests that lymphadenectomy improves survival compared with lymph node sampling.

Although in multi-station affectation, both N1 and N2, seem to have a worse prognosis than just any one alone,⁴ there is no evidence for modifying the evaluation recommendations.

The intraoperative evaluation guidelines of the ESTS⁵⁷ propose the following definitions about lymph node evaluation methods during surgery:

- 1. *Selective lymph node biopsy.* This consists of biopsying one or several suspicious-looking lymph nodes. This would be justified only for demonstrating the N1 or N2 affectation when resection is not possible (explorational thoracotomy).
- 2. *Sampling.* This is the exploration with extirpation of lymph nodes from a pre-established number of pulmonary and mediastinal lymph node stations with a specific objective. Systematic sampling: resection of pre-determined stations by the surgeon.
- 3. *Systematic lymph node dissection.* Systematic resection of all the mediastinal tissue, including the lymphadenopathies between the anatomical limits. In the tumors of the left side, in order to be able to access the upper and lower paratracheal stations, the arterial ligament should be freed in order to be able to move the aortic arch. A minimum of 3 lymph node stations are required (always including the subcarinal). The lymph nodes should be identified and analyzed histologically separately. In addition, the hilar and intrapulmonary lymphadenopathies should be dissected.
- 4. Lobe-specific systematic lymph-node dissection. Systematic resection of all the mediastinal tissue, including lymphadenopathies, depending on the lobe where the tumor is located. This type of selective dissection is applicable to T1 squamous carcinomas. The areas to be explored, depending on the lobe affected and according to the descriptions by Naruke⁵⁸ and Ichinose⁵⁹ and the guidelines of the Bronchogenic Carcinoma Cooperative Group of SEPAR,⁵⁵ are: dissection and histological examination of the hilar and intrapulmonary (lobar, interlobar and segmental) lymph nodes and at least three of the following mediastinal lymph node stations, according to the lobar location of the primary tumor: (a) right upper lobe and middle lobe: areas 2R, 4R and 7; (b) right lower lobe: areas 4R, 7–9; (c) left upper lobe: areas 5–7; (d) left lower lobe: areas 7–9. In total, 6 lymph nodes should be included.
- 5. *Extended lymph node dissection*. This is defined as the dissection of the contralateral mediastinal and pulmonary lymph nodes, complementary to the systematic dissection of the lymph nodes ipsilateral to the tumor. It includes cervical dissection and is generally performed by means of mid-sternotomy.

Classification of the Surgery

For patients with tumors in stage I or II who can tolerate lung resection, the minimum procedure recommended is lobectomy.⁶⁰ For patients with stage I who can tolerate a surgical intervention but not a lobectomy, sublobar resection (regulated or atypical segmentectomy) is preferable to non-surgical treatment.⁶⁰ In stage I, the approach by means of minimally invasive surgery is as recommendable as standard thoracotomy.⁶¹ In patients with central or locally advanced tumors, as well as in those with N1, complete resection by means of bronchoplastic techniques offers better results than pneumonectomy.⁶²

Definition of complete tumor resection. The IASLC defines complete tumor resection⁶³ as that which meets the following criteria:

(a) Free resection margins, as demonstrated microscopically. These margins should include the stumps of arteries, veins and bronchi, peribronchial soft tissue and any peripheral margin close to the tumor or to the rest of the resected tissue.

- (b) Systematic lymph node dissection as extensive as possible, or rather lobe-specific systematic lymph node dissection (as previously described). The samples should include at least six lymph nodes: three of the intrapulmonary and/or hilar stations and three of the mediastinal stations, one of which should be subcarinal.
- (c) There should not be isolated extracapsular extension of the tumor in the resected lymph nodes or in those located in the margin of the main lung tumor.
- (d) The highest removed mediastinal lymph node should be negative.

Anatomopathologic Study

Processing and macroscopic study. The piece should optimally be set by inflating the airway with formaldehyde as a routine fixative. The measurements of the surgical piece and the tumor are taken once the piece is fixed.

The evaluation of the tumor should include: (a) parenchymatous or endobronquial location (if the bronchus is main, lobar or segmental) and distance from the pleura; (b) largest diameter; (c) description (shape, color, delimitation, cavitation); (d) anatomical extension: bronchial affectation, vascular invasion, visceral pleural invasion or the shortest distance from the visceral pleura (the IASLC recommends the use of staining for the elastic layer of the visceral pleura, whose affectation defines the invasion of the visceral pleura, in cases in which normal staining with hematoxylin and eosin are doubtful),^{64,65} extension to interlobar fissures and adhered tissues; (e) distance from margins, specifying the shortest distance (bronchial, vascular, surface of the resected parenchyma, adhered tissues); and (f) presence of other tumor nodules. Synchronic primary carcinomas are independently staged.

Evaluation of the surrounding parenchyma. Normal or abnormal, specifying the pathology.

Lymph nodes of the surgical piece. Location, number and size.

Lymph nodes remitted separately from the piece. With specifications of each lymph node station, number and size.

Molecular Staging of Lung Cancer

The presence of lymph node metastasis is one of the most important prognostic factors in NSCLC. Between 30% and 40% of patients without apparent lymph node affectation at the time of the surgery present relapse of the tumor, causing death. This substaging probably results from the existence of hidden tumor cells that are impossible to detect by standard imaging or histopathological methods.

The term *micrometastasis* is accepted as being a focus of tumor cells between 0.2 and 2 mm in diameter that are usually only detectable by means of immunohistochemistry. In LC, we look for proteins associated with epithelial cells, such as cytokeratins. Different studies concur that the presence of micrometastasis is irrefutably associated with a shorter disease-free period and poorer overall survival.

Molecular staging refers to the determination of tumor biomarkers in the lymphatic tissue as an indicator of the presence of neoplastic cells. The detection and quantification of messenger RNA that codifies proteins of tumors or epithelial cells is possible using quantitative reverse-transcriptase-polymerase chain reaction (qRT-PCR).

It is also possible to analyze tumor epigenetic alterations or specific mutations in the DNA extracted from lymph nodes. The need for a minimal quantity of tissue, a greater sensitivity for detection and lower costs are some of the advantages of the use of qRT-PCR over immunohistochemistry.

Several studies analyze the value of different biomarkers in samples of surgically removed lymph nodes.^{66,67} It is also possible to study the presence of biomarkers in mediastinal lymph nodes using endoscopic ultrasound needle aspiration techniques, although the studies published in this regard are limited.^{68,69} The presence of methylation or of certain mutations in the genes studied is more frequently related with tumor relapse and with lower total and disease-free survival. However, still there are neither large patient series with long follow-ups nor randomized studies that can affirm without a doubt that molecular staging has clinical and prognostic relevance. Nevertheless, identifying this group of patients in the near future will allow them to benefit from some type of chemotherapy or other drug therapy to reduce the risk of relapse.

Summary of Recommendations

- 1. The Spanish Society of Pulmonology and Thoracic Surgery (SEPAR) accepts and recommends employing the 7th edition of the TNM classification proposed by the IASLC in 2009 and the new lymph node map of the IASLC for staging NSCLC, SCLC and carcinoid tumors.
- 2. Chest and upper abdominal CT should be carried out for all patients with suspicion or diagnosis of LC which may be susceptible to treatment. Grade of recommendation (Gr. R): consistent; evidence (Ev): moderate.
- 3. In patients with clinical stages IA-IIIA who are potential candidates for radical treatment, PET or PET/CT are indicated for the evaluation of the mediastinum and detection of possible extrathoracic metastases. Gr. R.: consistent; Ev: moderate (weak in stage IA). In the absence of M1, if PET shows hypermetabolism in the mediastinal lymph nodes, cytohistological confirmation is necessary (GrR: high/Ev: high). If the PET is negative, surgical treatment can proceed directly, except under the following circumstances: (a) mediastinal lymph nodes whose smallest diameter is >15 mm on CT with contrast; (b) a central tumor (middle 1/3 of the hemithorax), usually in contact with the mediastinum; (c) the tumor has low SUVmax (like some adenocarcinomas); or (d) there is suspicion for N1. Under these circumstances, cytohistological confirmation of the mediastinal lymph nodes is recommended prior to surgery (GrR: consistent/Ev: moderate). The combination of EBUS and EUS is the endoscopic approach with the best diagnostic performance (GrR: consistent/Ev: high).
- 4. A negative result of a needle aspiration should be confirmed by means of mediastinoscopy (GrR: weak; Ev: high) when three samples have not been taken in absence of immediate cytopathologic diagnosis, or rather if the cytopathologic diagnosis does not confirm presence of normal lymphatic tissue.
- 5. Cranial CT or MRI are recommended when given any suspicious neurological symptom or sign and in neurologically asymptomatic patients with stage III in which the possibility of radical treatment is considered (surgery or thoracic radiotherapy). Gr. R.: consistent; Ev: moderate. In earlier stages and non-epidermoid types, it seems useful, although there is less evidence.
- 6. The finding of an abnormal image suggestive of single metastasis should be confirmed with a cytohistological sample of the lesion before excluding the patients from potentially curative treatments. Gr. R.: consistent; Ev: moderate.
- When there is a foreseeable possibility for surgery after induction treatment (stages IIIA–N2), it is recommended to re-stage the mediastinal lesions by obtaining a cytohistological sample. If

the procedure used has been a needle aspiration and the result is negative, a surgical technique for confirmation is recommended. Gr. R.: consistent; Ev: high.

- 8. Among the different possible approaches (TBNA, EUS-TBNA, EBUS-TBNA, MED, mediastinotomy, VAMLA or TEMLA) for obtaining cytohistological samples, the technique should be chosen depending on experience, while the technique that is most cost-efficient, less invasive and has the least delay should prevail. Each center should plan the sequence of possible tests to be done depending on their local availability so that the start of treatment is delayed as little as possible. Gr. R.: consistent; Ev: weak.
- 9. Systematic lymph node dissection is the recommended intraoperative lymph node evaluation because it ensures correct staging in order to indicate proper adjuvant treatment. It has no increased morbidity or mortality compared with lymph node sampling and it seems to be associated with a better prognosis. Gr. R.: consistent; Ev: high.

References

- 1. Rami Porta R, Duque Medina JL, Hernández Hernández JR, López Encuentra A, Sánchez de Cos J, Grupo de trabajo de SEPAR. Normativa actualizada (1998) sobre diagnóstico y estadificación del carcinoma broncogénico. Arch Bronconeumol. 1998;34:437–52.
- Goldstraw P, editor. Staging manual in thoracic oncology. Orange Park, FL, USA: Rx Press; 2009.
- Rami-Porta R, Ball D, Crowley J, Giroux DJ, Jett J, Travis WD, et al. The IASLC Lung Cancer Staging Project: proposals for the revision of the T descriptors in the forthcoming (seventh) edition of the TNM classification for lung cancer. J Thorac Oncol. 2007;2:593–602.
- Rusch VW, Crowley J, Giroux DJ, Goldstraw P, Im JG, Tsuboi M, et al. The IASLC Lung Cancer Staging Project: proposals for the revision of the N descriptors in the forthcoming seventh edition of the TNM classification for lung cancer. J Thorac Oncol. 2007;2:603–12.
- Postmus PE, Brambilla E, Chansky K, Crowley J, Goldstraw P, Patz Jr EF, et al. The IASLC Lung Cancer Staging Project: proposals for revision of the M descriptors in the forthcoming (seventh) edition of the TNM classification of lung cancer. J Thorac Oncol. 2007;2:686–93.
- 6. Shepherd FA, Crowley J, Van Houtte P, Postmus PE, Carney D, Chansky K, et al. The International Association for the Study of Lung Cancer lung cancer staging project: proposals regarding the clinical staging of small cell lung cancer in the forthcoming (seventh) edition of the tumor, node, metastasis classification for lung cancer. J Thorac Oncol. 2007;2:1067–77.
- Travis WD, Giroux DJ, Chansky K, Crowley J, Asamura H, Brambilla E, et al. The IASLC Lung Cancer Staging Project: proposals for the inclusion of broncho-pulmonary carcinoid tumors in the forthcoming (seventh) edition of the TNM Classification for Lung Cancer. J Thorac Oncol. 2008;3: 1213–23.
- Rusch VW, Asamura H, Watanabe H, Giroux DJ, Rami-Porta R, Goldstraw P, on behalf of the members of the IASLC staging committee. The IASLC lung cancer staging project. A proposal for a new international lymph node map in the forthcoming seventh edition of the TNM classification for lung cancer. J Thorac Oncol. 2009;4:568–77.
- Quint LE, Francis IR, Gross BH. Conventional imaging of non-small cell lung cancer. In: Pass HL, Carbone DP, Johnson DH, Minna JD, Turrisi AT, editors. Lung cancer. Principles and practice. Philadelphia, USA: Lippincott Williams & Wilkins; 2005. p. 315–44.
- Silvestri GA, Gould MK, Margolis ML, Tanoue LT, McCrory D, Toloza E, et al. Non invasive mediastinal staging of lung cancer. ACCP evidencedbased clinical practice. Guidelines (2nd edition). Chest. 2007;132: 1785–2015.
- 11. Tournoy KG, Maddens S, Gosselin R, Van Maele G, Van Meerbeeck JP, Kelles A. Integrated FDG-PET/CT does not make invasive staging of the intrathoracic lymph nodes in non-small cell lung cancer redundant: a prospective study. Thorax. 2007;62:696–701.
- De Wever W, Vankan Y, Stroobants S, Verschakelen J. Detection of extrapulmonary lesions with integrated PET/CT in the staging of lung cancer. Eur Respir J. 2007;29:995–1002.
- Hwangbo B, Kim SK, Lee HS, Lee HS, Kim MS, Lee JM, et al. Application of endobronchial ultrasound-guided transbronchial needle aspiration following integrated PET/CT in mediastinal staging of potentially operable non-small cell lung cancer. Chest. 2009;135:1280–7.
- 14. De Langen AJ, Raijmakers P, Riphagen I, Paul MA, Hoekstra OS. The size of mediastinal lymph nodes and its relation with metastatic involvement: a metaanalysis. Eur J Cardiothorac Surg. 2006;29:26–9.
- De Leyn P, Lardinois D, Van Schil PE, Rami-Porta R, Passlick B, Zielinski M, et al. ESTS guidelines for preoperative lymph node staging for non-small cell lung cancer. Eur J Cardiothorac Surg. 2007;32:1–8.

- Fischer B, Lassen U, Mortensen J, Larsen S, Loft A, Bertelsen A, et al. Preoperative astaging of lung cancer with combined PET-CT. N Engl J Med. 2009;361:32–9.
- Mac Manus M, Nestle U, Rosenxweig KE, Carrió I, Messa C, Belohlavek O, et al. Use of PET and PET/CT for radiation therapy planning IAEA expert report 2006–2007. Radiother Oncol. 2009;91:85–94.
- De Wever W, Stroobants S, Coolen J, Verschakelen JA. Integrated PET/CT in the staging of nonsmall cell lung cancer: technical aspects and clinical integration. Eur Respir J. 2009;33:201–12.
- Pfister DG, Johnson DH, Azzoli ChG, Sause W, Smith TJ, Baker Jr SH, et al. American Society of Clinical Oncology. Treatment of unresectable non-small cell lung cancer guideline: update 2003. J Clin Oncol. 2004;22:330–53.
- Rosell A, Ginés A, Serra M, Gámez C. Estadificación mediastínica del cáncer de pulmón en el siglo xxI: un reto de carácter multidisciplinario. Med Clin (Barc). 2008;130:415–22.
- Detterbeck FC, Jantz MA, Wallace M, Vansteenkiste J, Silvestri GA. Invasive mediastinal Staging of Lung Cancer. ACCP evidence-based clinical practice guidelines (2nd edition). Chest. 2007;132:2025–205.
- Herth F, Becker HD, Ernst A. Conventional vs endobronchial ultrasoundguided transbronchial needle aspiration: a randomized trial. Chest. 2004;125: 322–5.
- Harewood GC, Pascual J, Raimondo M, Woodward T, Johnson M, McComb B, et al. Economic analysis of combined endoscopic and endobronchial ultrasound in the evaluation of patients with suspected non-small cell lung cancer. Lung Cancer. 2009. doi:10.1016/j.lungcan2009.04.019.
- Gu P, Zhao YZ, Jiang LY, Zhang W, Xin Y, Han BH. Endobronchial ultrasoundguided transbronchial needle aspiration for staging of lung cancer: a systematic review and meta-analysis. Eur J Cancer. 2009;45:1389–96.
- Lee HS, Lee GK, Lee HS, Kim MS, Lee JM, Kim HY, et al. Real-time endobronchial ultrasound-guided transbronchial needle aspiration in mediastinal staging of non-small cell lung cancer: how many aspirations per target lymph node station? Chest. 2008;134:368–74.
- Herth FJ, Ernst A, Eberhardt R, Vilmann P, Dienemann H, Krasnik M. Endobronchial ultrasound-guided transbronchial needle aspiration of lymph nodes in the radiologically normal mediastinum. Eur Respir J. 2006;28: 910–4.
- Herth FJ, Eberhardt R, Krasnik H, Ernst MA. Endobronchial ultrasound-guided transbronchial needle aspiration of lymph nodes in the radiologically and positron emission tomography-normal mediastinum in patients with lung cancer. Chest. 2008;133:887–91.
- Wallace MB, Pascual JM, Raimondo M, Woodward TA, McComb BL, Crook JE, et al. Minimally invasive endoscopic staging of suspected lung cancer. JAMA. 2008;299:540–6.
- Micames CG, McCrory DC, Pavey DA, Jowell PS, Gress FG. Endoscopic ultrasound-guided fine-needle aspiration for non-small cell lung cancer staging. A systematic review and metaanalysis. Chest. 2007;131: 539–48.
- 30. Fernández-Esparrach G, Ginés A, Belda J, Pellisé M, Solé M, Marrades M, et al. Transesophageal ultrasound-guided fine needle aspiration improves mediastinal staging in patients with non-small cell lung cancer and normal mediastinum on computed tomography. Lung Cancer. 2006;54:35–40.
- Singh P, Camazine B, Jadhav Y, Gupta R, Mukhopadhyay Ph, Khan A, et al. Endoscopic ultrasound as a first test for diagnosis and staging of lung cancer. Am J Respir Crit Care Med. 2007;175:345–54.
- Varadarajulu S, Schmulewitz N, Wildi SM, Roberts S, Ravenel J, Reed CE, et al. Accuracy of EUS in staging of T4 lung cancer. Gastrointest Endosc. 2004;59:345–8.
- 33. Larsen SS, Vilmann P, Krasnik M, Dirksen A, Clementsen P, Maltbaek N, et al. Endoscopic ultrasound guided biopsy performed routinely in lung cancer staging spares futile thoracotomies: preliminary results from a randomised trial. Lung Cancer. 2005;49:377–85.
- 34. Vassallo B, Martín de Nocolás Serrahima. Métodos quirúrgicos de estadificación clínica. In: Vasallo B, Bravo Bravo JL, Duque Medina JL, López Encuentra A, Rami Porta R, editors. Estadificación del carcinoma broncogénico. Barcelona: Caduceo Multimedia, SL; 2005. p. 163–87.
- 35. Serra M, Rami R, Belda J, Call S, Conzález G, Bastús R, et al. Análisis de los falsos negativos de la exploración quirúrgica sistemática del mediastino en pacientes afectos de un carcinoma broncogénico candidatos a tratamiento quirúrgico. Arch Bronconeumol. 2005;41:90–1. Especial Congreso.
- Ginsberg RJ, Rice TW, Goldberg M, Waters PF, Schmocker BJ. Extended cervical mediastinoscopy. A single staging procedure for bronchogenic carcinoma of the left upper lobe. J Thorac Cardiovasc Surg. 1987;94: 673.
- López L, Varela A, Freixinet J, Quevedo S, López Pujol J, Rodríguez de Castro F, et al. Extended cervical mediastinoscopy: prospective study of fifty cases. Ann Thorac Surg. 1994;57:555–8.
- Freixinet Gilart J, Gámez García P, Rodríguez de Castro P, Rodríguez Suárez P, Santana Rodríguez N, Varela de Ugarte A. Extended cervical mediastinoscopy in the staging of bronchogenic carcinoma. Ann Thorac Surg. 2000;70: 1641–3.
- 39. Call S, Rami-Porta R, Serra-Mitjans M, Saumench R, Bidegain C, Iglesias M, et al. Extended cervical mediastinoscopy in the staging of bronchogenic carcinoma of the left lung. Eur J Cardiothorac Surg. 2008;34: 1081–4.
- Jimémez Merchán R, Congregado Loscertales M, Gallardo Valera G, Triviño Ramírez A, Ayarra Jarne J, Loscertales J. Videotoracoscopia exploradora

y videopericardioscopia en la estadificación definitiva y valoración de la resecabilidad del cáncer de pulmón. Arch Bronconeumol. 2009;45: 435–41.

- Hürtgen M, Friedel G, Toomes H, Fritz P. Radical video-assisted mediastinoscopic lymphadenectomy (VAMLA)–technique and first results. Eur J Cardiothorac Surg. 2002;21:348–51.
- Leschber G, Holinka G, Linder A. Video-assisted mediastinoscopic lymphadenectomy (VAMLA)—a method for systematic mediastinal lymph node dissection. Eur J Cardiothorac Surg. 2003;24:192–5.
- 43. Zielinski M. Transcervical extended mediastinal lymphadenectomy: results of staging in two hundred fifty-six patients with non-small cell lung cancer. J Thorac Oncol. 2007;2:370–2.
- 44. Lardinois D, Schallberger A, Betticher D, Ris HB. Postinduction videomediastinoscopy is as accurate and safe as video-mediastinoscopy in patients without pretreatment for potentially operable non-small cell lung cancer. Ann Thorac Surg. 2003;75:1102–6.
- 45. Van Schil P, van der Schoot J, Poniewierski J, Pauwels M, Carp L, Germonpré P, et al. Remediastinoscopy alter neoadjuvant therapy for non-small cell lung cancer. Lung Cancer. 2002;37:281–5.
- 46. De Leyn P, Stroobants S, De Wever W, Lerut T, Coosemans W, Decker G, et al. Prospective comparative study of integrated positron emission tomography-computed tomography scan compared with remediastinoscopy in the assessment of residual mediastinal lymph node disease alter induction chemotherapy for mediastinoscopy-proven stage IIIA-N2 non-small-cell lung cancer: A Leuven Lung Cancer Group Study. J Clin Oncol. 2006;24: 3333–9.
- 47. De Waele M, Serra-Mitjans M, Hendriks J, Lauwers P, Belda-Sanchis J, Van Schil P, et al. Accuracy and survival of repeat mediastinoscopy alter induction therapy for non-small cell lung cancer in a combined series of 104 patients. Eur J Cardiothorac Surg. 2008;33:824–8.
- Marra A, Hillejan L, Fechner S, Stamatis G. Remediastinoscopy in restaging of lung cancer after induction therapy. J Thorac Cardiovasc Surg. 2008;135: 843–9.
- Zielinski M, Hauer L, Hauer J, Pankowski J, Nabialek T, Szlubowski A. Non-small cell lung cancer restaging with the transcervical extended mediastinal lymphadenectomy. Interact Cardiovasc Thorac Surg. 2009;9 Suppl. 1: S16.
- Jaklitsch MT, Gu L, Harpole DH, D'Amico TA, McKenna RJ, Krasna MJ, et al. CALGB thoracic surgeons. Prospective phase II trial of pre-resection thoracoscopy (VATS) restaging following neoadjuvant therapy for IIIA (N2) non-small cell lung cancer (NSCLC): results of CALGB 39803. J Clin Oncol. 2005;23 Suppl. 1: 7065.
- Herth FJ, Annema JT, Eberhardt R, Yasufuku K, Ernst A, Krasnik M, et al. Endobronchial ultrasound with transbronchial needle aspiration for restaging the mediastinum in lung cancer. J Clin Oncol. 2008;26:3346–50.
- Stigt JA, Oostdijk AH, Timmer PR, Shahin GM, Boers JE, Groen HJ. Comparison of EUS-guided fine needle aspiration and integrated PET-CT in restaging after treatment for locally advanced non-small cell lung cancer. Lung Cancer. 2009;66:198–204.
- Rice TW, Blackstone EH. Radical resections for T4 lung cancer. Surg Clin North Am. 2002;82:573–87.
- Jett JR, Schild SE, Keith RL, Kesler KA. Treatment of non-small cell lung cancer, stage IIIB. Chest. 2007;132:2665–765.
- 55. GCCB-S (Grupo Cooperativo de Carcinoma Broncogénico de la Sociedad Española de Neumología y Cirugía Torácica). Estadificación ganglionar intraoperatoria en la cirugía del carcinoma broncogénico. Documento de consenso. Arch Bronconeumol. 2001;37:495–503.
- 56. Wright G, Manser RL, Byrnes G, Hart D, Campbell DA. Surgery for non-small cell lung cancer: systematic review and meta-analysis of randomised controlled trials. Thorax. 2006;61:597–603.
- Lardinois D, De Leyn P, Van Schil PE, Rami Porta R, Waller D, Passlick B, et al. ESTS guidelines for intraoperative lymph node staging in nonsmall cell lung cancer. Eur J Cardiothorac Surg. 2006;30:787–92.
- Naruke T, Tsuchiya R, Kondo H, Nakayama H, Asamura H. Lymph node sampling in lung cancer: how should it be done? Eur J Cardiothorac Surg. 1999;16:S17–24.
- Ichinose Y, Kato H, Koike T, Tsuchiya R, Fujisawa T, Shimizu N, et al., Japanese Clinical Oncology Group. Completely resected stage IIIA non-small cell lung cancer: the significance of primary tumour location and N2 station. J Thorac Cardiovasc Surg. 2001;122:803–8.
- Scott WJ, Howington J, Feigenberg S, Movsas B, Pisters K. Treatment of nonsmall cell lung cancer stage I and stage II. Chest. 2007;132:234S–42S.
- McKenna RJ, Houck W, Fuller CB. Video-assisted thoracic surgery lobectomy: experience with 1,100 cases. Ann Thorac Surg. 2006;81:421–6.
- 62. Jiménez MF, Varela G, Novoa N, Aranda JL. La lobectomía broncoplástica frente a la neumonectomía en el tratamiento del carcinoma de pulmón no microcítico. Arch Bronconeumol. 2006;42:160–4.
- Rami-Porta R, Wittekind C, Goldstraw P, International Association for the Study of Lung Cancer (IASLC) Staging Committee. Complete resection in lung cancer surgery: proposed definition. Lung Cancer. 2005;49:25–33.
- Schwartz AM, Henson DE. Diagnostic surgical pathology in lung cancer. Chest. 2007;132:78S–93S.
- 65. Travis WD, Brambilla E, Rami-Porta R, Vallières E, Tsuboi M, Rusch V, et al., on behalf of the International Staging Committee. Visceral pleural invasion: pathologic criteria and use of elastic stains. Proposals for the 7th

edition of the TNM classification for lung cancer. J Thorac Oncol. 2008;3: 1389–90.

- Brock MV, Hooker CM, Machida E, Han Y, Guo M, Ames S, et al. DNA methylation markers and early recurrence in stage I lung cancer. N Engl J Med. 2008;358:1118–28.
- 67. Benlloch S, Galbis-Carvajal JM, Alenda C, Peiro FM, Sánchez J, Rodríguez JM, et al. Expression of molecular markers in mediastinal nodes from resected stage I non-small-cell lung cancer (NSCLC): prognostic impact and potential role as markers of occult micrometastases. Ann Oncol. 2009;20:91–7.
- Pellisé M, Castells A, Ginés A, Agrelo R, Solé M, Castellví-Bel S, et al. Detection of lymph node micrometastases by gene promoter hypermethylation in samples obtained by endosonography-guided fine-needle aspiration biopsy. Clin Cancer Res. 2004;10:4444–9.
- 69. Wallace MB, Block MI, Gillanders W, Ravenel J, Hoffman BJ, Reed CE, et al. Accurate molecular detection of NSCLC metastases in mediastinal lymph nodes sampled by endoscopic guided needle aspiration. Chest. 2005;127: 430–7.