Helminths and the Respiratory System

J.L. Pérez-Arellano, a,b M.A. Andrade, CJ. López-Abán, C. Carranza, b and A. Muroc

^aUnidad de Enfermedades Infecciosas y Medicina Tropical, Hospital Universitario Insular de Gran Canaria, Las Palmas de Gran Canaria, Las Palmas, Spain.

^bDepartamento de Ciencias Médicas y Quirúrgicas, Universidad de Las Palmas de Gran Canaria,

Las Palmas de Gran Canaria, Las Palmas, Spain.

^cLaboratorio de Inmunología Parasitaria y Molecular, CISET, Facultad de Farmacia, Universidad de Salamanca, Salamanca, Spain.

Introduction

The term "parasitism" denotes a relationship between 2 living organisms that has harmful consequences for 1 of the 2 (the host) and is beneficial to the other (the parasite). Although, in theory, the term "parasite" covers all organisms capable of causing damage to others, in medicine it has traditionally been used exclusively to refer to the protozoa, helminths, and arthropods that live temporarily or permanently in humans.¹ While a parasitic infection may give rise to clinical manifestations (parasitic diseases), it can also be asymptomatic.¹ With certain exceptions (chiefly severe amebiasis and malaria²), most of the parasites that affect the lungs are helminths, that is, invertebrate organisms resembling worms (vermes).

In this article we will review the whole range of respiratory diseases caused by these parasites in humans, providing an update on several topics dealt with in ARCHIVOS DE BRONCONEUMOLOGÍA by Cremades³ in 1998. We will begin with a brief overview of the main genera and species involved, followed by a description of the point in the life cycle of each parasite when contact with the respiratory apparatus takes place. The second part of the article is a review of the principal epidemiological characteristics, with particular emphasis on the geographical distribution of these diseases. This is followed by a description of the mechanisms of lung injury (the parasite's aggression and the host's defense) and of the clinical signs and symptoms produced. The final 2 sections cover diagnostic techniques and possible treatments.

Centro de Ciencias de la Salud. Universidad de Las Palmas de Gran Canaria.

Causal Agents

The chief human helminth infections are caused by various species of cestodes, trematodes, and nematodes. The forms of cestodiasis that affect the lungs are caused exclusively by larvae and never by adult worms (for example, Taenia saginata, Taenia solium, Diphyllobothrium latum, Hymenolepis species, and Dipylidium caninum). The main form of cestodiasis that affects the lung is hydatidosis or echinococcosis (caused by *Echinococcus granulosus*),⁴ while the lungs are only rarely affected by cysticerci (a larval form of T solium)⁵⁻⁷ or other species of Echinococcus (Echinococcus multilocularis, Echinococcus vogeli, and Echinococcus oligarthrus).⁴ The 2 genera of trematodes that can damage the lungs are Schistosoma and Paragonimus. While various species of the former can cause schistosomiasis, the disease is most often caused by Schistosoma mansoni, Schistosoma haematobium, and Schistosoma japonicum.⁸ Schistosomiasis can affect the lung in 2 ways: Katayama syndrome during the acute phase, and embolization of eggs to the pulmonary arterioles during the chronic phase.⁸ Paragonimiasis is caused by infection with various species of Paragonimus, primarily Paragonimus westermani.9,10 Finally, the following types of nematodiasis can affect the lung: a) disease caused by certain intestinal helminths that inhabit the lung at some point in their life cycle, such as Ascaris species, hookworms (Ancylostoma duodenale and Necator americanus), and Strongyloides species^{11,12}; b) some forms of lymphatic filariasis (caused by Wuchereria bancrofti, Brugia malayi, and Brugia timori)¹³ and dirofilariasis (caused by *Dirofilaria immitis*)¹⁴; and *c*) tissue invading nematodiasis, such as toxocariasis (caused by Toxocara canis and Toxocara cati)¹⁵ and trichinosis (caused by various species of *Trichinella*).¹⁶

Fundamental Biological Characteristics

These helminths enter the host organism by 3 different routes (Figure). *E granulosus, P westermani,*

Correspondence: Prof. J.L. Pérez-Arellano.

Departamento de Ciencias Médicas y Quirúrgicas.

³⁵⁰⁸⁰ Las Palmas de Gran Canaria. Las Palmas. España. E-mail: jlperez@dcmq.ulpgc.es

Manuscript received February 11, 2005. Accepted for publication March 1, 2005.

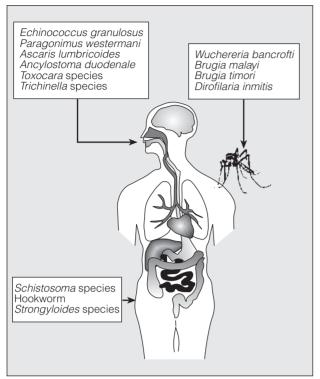

Figure. Helminth entry routes.

Ascaris lumbricoides, A duodenale, and helminths of the Toxocara and Trichinella species enter when the host organism ingests food or water containing infective forms of the parasite. Schistosoma species, Strongyloides stercoralis, and hookworm penetrate the body through the skin. The filariae are transmitted by various arthropod vectors.

E granulosus has an indirect life cycle. The canids and some felids are the hosts of the adult forms of this cestode, and the larvae (metacestodes) are found in a number of intermediate hosts, mainly ungulates and rodents.^{4,17} Humans become accidental intermediate hosts when they ingest helminth eggs, either directly from the definitive host or in water or vegetables contaminated with the excretions of the definitive hosts. Once ingested, eggs hatch in the small intestine and release oncospheres that burrow into the intestinal wall. These oncospheres travel through the bloodstream to the liver, where most of them remain. Some, however, travel through the venous system to the lung and may even pass through the pulmonary filter and reach other organs by way of the systemic circulation. Occasionally, cases have been reported in which oncospheres reached the lung from the intestinal tract through the lymph system (bypassing the pulmonary filter) or from the bronchial tree.¹⁷ When they reach the target organs, the oncospheres that have not been destroyed by the immune system form hydatid cysts that gradually grow in size as protoscolices and brood capsules are formed in their interior.¹⁷

The different species of *Schistosoma* have an indirect cycle involving several species of freshwater snail (of the

genera Biomphalaria, Bulinus, and Oncomelania), which function as specific intermediate hosts. Several phases of the schistosome's life cycle take place inside these hosts before cercariae are released into water.8 The cercariae are able to penetrate intact skin, and once inside the host's body they shed their tails to become schistosomula. These larvae migrate through the venous bloodstream to the pulmonary circulatory system and cross through it. Initially they invade the left chambers of the heart and later the mesenteric (S mansoni) or vesical (S haematobium) veins, where sexual differentiation takes place. The males and females are coupled in pairs, and eggs are released after fertilization has taken place. These eggs travel in both anterograde and retrograde directions, giving rise to the lesions characteristic of this disease (granulomas). In the course of this "chronic" phase, the lung is damaged when branches of the pulmonary arteries become embolized by eggs.

The cycle of the trematodes of the genus *Paragonimus*, which is also indirect but more complex than that of the schistosomes, involves 2 types of intermediate hosts: water snails (such as Aroapyrgus species, in which a cycle similar to that of the schistosomes takes place); and crustaceans (in which the cercariae become metacercariae).⁹ Humans become infected when they eat raw or undercooked crustaceans (especially crabs) that contain metacercariae. These metacercariae excyst in the intestinal tract. The larvae then migrate through the intestinal wall into the peritoneal cavity and subsequently cross the diaphragm into the pleural space. The immature worms then burrow into the pulmonary tissue, where they mature, giving rise to cysts containing bloody purulent fluid enclosed in a fibrous capsule. When the eggs are finally released they are expelled through the airway.⁹

The intestinal helminths mentioned above (Ascaris species, A duodenale, N americanus, and Strongyloides species) affect the lung when they migrate through the bronchial tree. Infection with Ascaris species,¹⁸ and sometimes with A duodenale, is caused by the consumption of food infected with embryonated eggs of one of these nematodes. The eggs hatch in the intestinal tract, releasing larvae that penetrate the intestinal wall and are then carried by the venous bloodstream to the liver (where they cause no damage) and from there continue on through the right heart chambers to the pulmonary capillary bed. Eventually they cross the alveolocapillary membrane and migrate up the airway through the bronchioles, the bronchi, and the trachea until they reach the pharynx. At this point they are swallowed and return to the small intestine, the final home of the mature worm. Hookworm infection¹⁹ and *S stercoralis* infection²⁰ usually follow a different cycle. The filariform larvae (third stage) enter the organism through the skin as a result of contact between bare feet and the ground. They migrate via the venous bloodstream to the branches of the pulmonary artery, and then follow a life cycle similar to that of the other intestinal helminths. An important difference between S stercoralis and the other helminths is that it can reinfect the host from the intestine.

PÉREZ-ARELLANO JL ET AL. HELMINTHS AND THE RESPIRATORY SYSTEM

Genus	Species	Type of Cycle	Definitive Host(s)	Intermediate Host(s)	Method of Contagion
Echinococcus	E granulosus	Indirect	Canids	Ungulates, humans	Ingestion of eggs. Contact with dogs Consumption of water or food
Schistosoma	S mansoni S haematobium S japonicum [*] S intercalatum S mekongi	Indirect	Humans	Fresh water snails	Transdermal penetration by cercariae
Paragonimus	P westermani	Indirect	Humans, other mammals	Fresh water snails (1st). Crustaceans (2nd)	Consumption of raw or undercooked crustaceans
Ascaris	A lumbricoides	Direct	Humans		Ingestion of eggs in water or food
Ancylostoma	A duodenale	Direct	Humans		Transdermal penetration by larvae Ingestion of eggs in water or food
Necator	N americanus	Direct	Humans		Transdermal penetration by larvae
Strongyloides	S stercoralis S fuellerborni	Direct	Humans		Transdermal penetration by larvae Autoinfection
Wuchereria Brugia	W bancrofti B malayi B timori	Indirect	Humans	Hematophage Diptera (Culex species, Aedes species, Anopheles species)	Introduction of larvae by insect bite
Dirofilaria	D immitis		Canids		
Toxocara	T canis T cati	Direct	Dogs Cats		Ingestion of eggs present in the soil
Trichinella	T spiralis T nativa T britovi T murrelli T nelsoni T pseudospiralis T papuae	Autoheteroxenous	Mammals, humans		Ingestion of raw or undercooked meat from infested animals

 TABLE 1

 Causative Agents and the Basic Characteristics of the Life Cycle of Helminths That Affect the Respiratory System

*Also includes wild animals.

The filariases are the most common type of blood nematodiasis. Pulmonary involvement follows 2 different patterns: on the one hand, lymphatic filariasis—caused by *W* bancrofti and Brugia species and transmitted by various hematophage insects in the Diptera order—causes pulmonary lesions through the release of microfilariae that become trapped in the pulmonary vascular bed¹³; on the other hand, in patients with *D* immitis infection, lung injury is caused by embolization of larvae to the pulmonary vasculature.^{14,21}

Toxocariasis occurs when the host ingests embryonated eggs present in soil contaminated with stools from infected dogs and cats. Logically, this disease is more prevalent in young infants. The eggs hatch in the small intestine, releasing second-stage larvae that penetrate the intestinal wall, enter the bloodstream, and travel to various structures, such as the liver, the lungs, the central nervous system, and the ocular globe.²² Infection with different species of *Trichinella* is caused by the consumption of raw or undercooked meat from infected pigs or boar.¹⁶ Excystation takes place in the intestinal tract. This is followed by sexual development, the fertilization of the females, and the release of first-stage larvae. These larvae enter lymphatic tissue and vessels and migrate to striated skeletal muscle, including the diaphragm and other respiratory muscles. The larvae then burrow into these muscles, where they grow and encyst.

Table 1 summarizes the main differences between the various helminths that affect the respiratory system.

Epidemiology

The distribution of *E* granulosus infection is cosmopolitan, and prevalence varies considerably from country to country and even within each country.^{23,24} The most important hyperendemic areas are the Mediterranean

Genus	Species	Indigenous Cases	World Distribution	No. of People Affected Worldwide
Echinococcus	E granulosus	Yes	Cosmopolitan	Varies greatly, depending on the affected zone
Schistosoma	S mansoni S haematobium S japonicum S intercalatum S mekongi	No	Africa, South America, the Caribbean, the Middle East Continental and insular Africa, Saudi Arabia, Iran China, the Philippines, Indonesia Central Africa Laos, Cambodia	200 million
Paragonimus	P westermani P kellicoti P africanus P uterobilateralis P miyazakii	No	Asia, Africa, South America United States of America Africa Africa Japan	22 million
Ascaris	A lumbricoides	Doubtful	Cosmopolitan	4500 million
Ancylostoma	A duodenale	No	Cosmopolitan	
Necator	N americanus	No	Cosmopolitan	
Strongyloides	S stercoralis S fuellerborni fuellerboni S fuellerborni kelley	Yes No No	Cosmopolitan Africa Papua-New Guinea	
Wuchereria	W bancrofti	No	Africa, India, Southeast Asia, South America	100 million
Brugia	B malayi B timori		South and Southeast Asia	
Dirofilaria	D immitis	Yes	Cosmopolitan	No data available
Toxocara	T canis T cati	Yes	Cosmopolitan	No data available
Trichinella	T spiralis T nativa T britovi T murrelli T nelsoni T pseudospiralis T papuae	Yes	Variable depending on the species	11 million

 TABLE 2

 Epidemiology of Helminths That Affect the Respiratory System

basin (Morocco, Tunisia, Libya, Israel, the Lebanon, southern Italy, Sardinia, and Spain), the countries of the former Soviet Union, East Africa (Somalia, Ethiopia, and Kenya), South America (Peru, Chile, Argentina, and Uruguay), parts of China, Malaysia, Sri Lanka, and India. Prevalence varies widely, ranging from 0.7 to 0.9 per 100 000 population in Israel to 1 per 1000 population in the Turkana Lake area of Kenya. Global mortality is estimated to be 0.2 per 100 000 population.⁴

In Spain, hydatidosis has been and still is an endemic disease in many areas (especially in Castile-León, Aragon, Navarra, La Rioja, Madrid, and Castile-La Mancha), with prevalence reaching considerable rates until a few years ago.²⁵ More recently, however, a decrease has been observed in the number of indigenous cases (Table 2), even as the number of imported cases is rising.²⁶

Human schistosomiasis is endemic in 76 countries worldwide and constitutes one of the most serious public health problems facing tropical and subtropical countries. It is estimated that some 200 million people are affected, and that the disease causes between 300 000 and 500 000

84 Arch Bronconeumol. 2006;42(2):81-91

deaths annually.27 The infection, which is caused by various species of *Schistosoma*, is more prevalent among the young and has a greater impact on their health. As the person grows older, the parasite load decreases and the individual's resistance to reinfection increases.²⁷ The distribution of schistosomiasis by species varies depending on the control strategies being used in the area and the appearance of new foci of infection.²⁸ In general, S mansoni infection occurs in many African countries, South America (Brazil, Surinam, and Venezuela), numerous Caribbean islands (including Puerto Rico, Saint Lucia, Guadalupe, Martinique, the Dominican Republic, Antigua, and Montserrat), and in some areas of the Middle East. Areas where infection with S haematobium is endemic include a large part of continental Africa, Madagascar and the Mauritius Islands, Saudi Arabia, and the Khuzestan province in Iran. The distribution of S japonicum infection is more restricted. It is found in various parts of China (the regions along the Yangtze river, the lake areas of the central region, and the mountainous areas of the

Szechuan and Yunnan provinces), the Philippines, and Indonesia (the central area of Sulawesi). The distribution of the other 2 forms of Schistosoma infection is very limited; Schistosoma intercalatum is found in Central Africa (principally Gabon, Cameroon, and Zaire, with more isolated foci in Nigeria, the Central African Republic, Chad, and Burkina Faso), and Schistosoma *mekongi* is found in Laos and Cambodia. Schistosomiasis is not an indigenous disease in Spain owing, among other factors, to the absence of the appropriate intermediate hosts.²⁹ However, a growing number of imported cases are being reported, affecting both immigrants and travelers. Although the number of cases reported to the Spanish Microbiologic Information System is low (2 or 3 per year), a review of cases published and reported at conferences indicates that the incidence of this disease in Spain greatly exceeds this.³⁰⁻³²

Infection by trematodes of the genus Paragonimus affects some 22 million people worldwide, and is endemic in various parts of Asian, African, and American countries.33 The Asian countries most affected are Korea, Japan, Taiwan, central China, and the Philippines. However, the disease has also been reported in Vietnam, Sri Lanka, Indonesia, Malaysia, Laos, and Thailand. In Africa, it is found in the central and western part of the continent, mainly Cameroon, Nigeria, Guinea, Gambia, and Liberia. Cases have been reported in many South American countries, especially in Ecuador, Peru, Colombia, Venezuela, and parts of Brazil. The most predominant trematode species worldwide is P westermani, although other species are found depending on the geographical zone (Paragonimus kellicotti in the United States of America,34 Paragonimus africanus and Paragonimus uterobilateralis in Africa,³⁵ and Paragonimus miyazakii in Japan).³⁶ Because of the characteristics of this parasite's life cycle, most fluke infections are caused by the consumption of raw or undercooked crustaceans, although they can also result from the consumption of meat from paratenic hosts (pigs, bears, and rats). An interesting development is the possibility of cases of infection occurring in Western countries caused by the consumption of crustaceans pickled in wine or vinegar exported from endemic areas. No indigenous cases of paragonimiasis have been reported in Spain, and imported cases are rare.³⁷

Diseases caused by geohelminths are the most common parasitic disorders in the world; it is estimated that approximately 4500 million people are affected.³⁸ The 3 types of geohelminths that can affect the respiratory structures are *A lumbricoides*, hookworm, and *Strongyloides* species. While infection with *A lumbricoides* is cosmopolitan, prevalence is higher in developing countries located in tropical and subtropical areas.²⁴ In any case, the prevalence of this infection varies greatly depending on age (predominant in children) and the different regions of the countries. In Spain, very few cases (between 10 and 20 annually) were reported to the Microbiologic Information System until 1999, but the number of reported cases rose considerably in subsequent years,

probably as a result of immigration.⁴⁰ No conclusive data are available on the current presence of indigenous cases in Spain, but in any case they would be rare.41,42 Hookworm infections caused by A duodenale and *N* americanus are the most prevalent helminthic diseases worldwide.¹⁹ Distribution is cosmopolitan, with the highest rates occurring in Asia (particularly China) and sub-Saharan Africa. The distribution of N americanus is more cosmopolitan, while that of A duodenale is restricted to more specific areas. Unlike ascariasis, hookworm infection predominantly affects adults. Practically the only cases reported in Spain have been imported.^{39,43} Infection with nematodes of the genus Strongyloides is prevalent in large areas of the tropical regions of Asia, Africa, and America, with rates decreasing as the distance from the tropics increases. The 2 main species that infest humans are S stercoralis and S fuelleborni. It is estimated that between 80 and 100 million people living in the temperate zones of the planet are infected with S stercoralis,⁴⁴ while infection with S *fuelleborni* is found only in Papua New Guinea and parts of Africa.45 In Spain, cases are commonly reported of indigenous strongyloidiasis (especially in the Autonomous Community of Valencia),^{20,46-48} and of imported forms.^{39,49}

There are 2 types of filarial infection that can damage the respiratory system, lymphatic filariasis and dirofilariasis. Lymphatic filariasis is caused by 3 species (W bancrofti, B timori, and B malayi), and each one has a different geographical distribution. W bancrofti infection has been reported in approximately 80 countries. Approximately one third of the cases reported have been in Africa, another third in India, and the balance in South Asia, the Pacific rim, and parts of Central and South America. The countries with the highest prevalence rates are India, Nigeria, Bangladesh, Indonesia, the Democratic Republic of the Congo, the Philippines, and Madagascar.⁵⁰ Infection with Brugia species is limited to South and Southeast Asia, in particular China, India, Indonesia, Malaysia, Timor, Sri Lanka, Thailand, and Vietnam. Worldwide, lymphatic filariasis affects some 120 million people.³⁸ In Spain, all reported cases of lymphatic filariasis have been imported.⁵¹ Infection with *D immitis* is cosmopolitan. This parasite affects mainly dogs and cats in areas with a warm and temperate climate, although it is spreading progressively to other regions of the planet. This infection usually affects canids, particularly dogs, and it is only rarely diagnosed in humans.¹⁴ The intermediate hosts are approximately 70 species of mosquito belonging to various genera (Culex, Aedes, Anopheles, and Mansonia). In Spain, pulmonary dirofilariasis has been described as an indigenous disease in the province of Salamanca,^{52,53} although the high seroprevalence in dogs in other parts of the country, such as the Canary Islands,⁵⁴ suggests that this entity may be underdiagnosed.

Trichinosis is a disease of worldwide distribution, and it is currently estimated that over 11 million people are infected.⁵⁵ Trichinosis usually appears in the form of outbreaks owing to the characteristics of the life cycle

Clinical/Biological Pattern	Subtypes	Clinical Syndromes	Causative Agents
Pulmonary mass or nodule			Echinococcus granulosus. Dirofilaria immitis
Lung infiltrations	Without nonpulmonary involvement	Löffler syndrome	Ascaris species. Ancylostoma duodenale. Necator americanus
		Tropical pulmonary eosinophilia	Wuchereria bancrofti. Brugia malayi. Brugia timori
	With nonpulmonary involvement	Katayama syndrome Visceral larva migrans Hyperinfection syndrome	<i>Schistosoma</i> species <i>Toxocara</i> species <i>Strongyloides</i> species
Miliary pattern/pulmonary hypertension			Schistosoma species
Pleural effusion			Paragonimus species
Muscular involvement			Trichinella species

 TABLE 3

 Main Clinical Syndromes Associated With the Forms of Helminthiasis That Affect the Respiratory System

of the causative agent. These outbreaks occur in very diverse areas of the world including Eastern Europe (Russia, Romania, Poland, Bulgaria, former Yugoslavia, and the Baltic republics), the rural areas of Asia (especially China), and some South American countries (Argentina, Uruguay, Chile, and Mexico). The different species of Trichinella occupy different ecological niches. The most cosmopolitan species are T spiralis and T pseudospiralis, while the distribution of the other species is more restricted (for example, T nativawhich can survive freezing temperatures-is found in subarctic areas, whereas T nelsoni—which is capable of surviving high temperatures-is found in tropical regions).⁵⁶ In Spain, trichinosis is mainly an indigenous disease, and outbreaks have been reported in various regions.57

It is difficult to establish the prevalence of toxocariasis in any region or country for the following reasons: a) the clinical picture is not pathognomonic, b) no direct parasitological diagnosis exists, and c) serologic techniques have a high cross-reactivity rate. Consequently, the data on diagnosis of clinical cases of toxocariasis (visceral larva migrans) in Spain are anecdotal with respect to both indigenous and imported cases. However, the high seroprevalence in humans in various regions of Spain (32.8% in children in Galicia,⁵⁸ 3.4% in the general population in the Canary Islands,⁵⁹ 14.1% in people with eosinophilia in Barcelona,⁶⁰ 8.5% in children living in the urban areas of Salamanca,⁶¹ and 1% in children in Madrid⁶²) suggests the existence of asymptomatic forms or underdiagnosis of clinical forms.

Disease Mechanisms and Clinical Manifestations

The helminths described above cause clinical signs and symptoms affecting the respiratory system by way of 2 main mechanisms: a) mechanical lesions caused by the presence of the parasite or by obstruction of vascular or bronchial structures; and b) immunological response to the parasite or one of its component parts. The clinical signs and symptoms are sometimes scant, in which case abnormalities in the results of basic exploratory tests (for example, a chest radiograph and/or a complete blood count) are what reveal the presence of the helminthiasis.

Table 3 lists the main clinical and biological patterns of pulmonary involvement and the helminths that cause them.

Pulmonary Mass or Nodule

The 2 types of helminthiasis that give rise to this pattern are hydatid disease (1 or more pulmonary masses) and dirofilariasis (pulmonary nodules).

Hydatid disease is the most common form of pulmonary helminthiasis. The clinical and biological manifestations of this disease vary according to the number and state of the cysts present. The incubation period between contagion and the appearance of signs and symptoms varies widely, ranging from months to, more frequently, years. Although cases have been reported in patients of all ages from 1 to 75 years, the most common age range in the Mediterranean area is between 20 and 40 years. The prevalence is similar in males and females.^{4,17,63} In general, pulmonary hydatidosis is more common in children than the pure hepatic form of the disease is, an observation that has been attributed to the greater relative compressibility of the lung parenchyma.⁶⁴ Associated liver damage is less common than would appear logical from the pathogenic standpoint (20%-40%) and may depend on the strain of *E* granulosus responsible for the infection.⁶⁵ Overall, it is estimated that 70% to 80% of cases have solitary cysts and that multiple cysts are present in 20% to 30% of cases.^{64,66} Cysts are usually located in the lower lobes, especially in the lower region, and are evenly distributed in both lungs; size ranges from 1 to 20 centimeters.^{64,66} Clinical signs and symptoms depend on whether the cyst is intact or has ruptured and on the complications that

have been caused by the rupture.⁶⁷ Therefore, patients with uncomplicated pulmonary hydatid disease are usually asymptomatic; the most typical sign of a ruptured cyst is expectoration of hydatid material, while in complicated forms of the disease (with, for example, secondary bacterial infection or rupture into the pleural cavity) the patient presents multiple signs and symptoms.⁶⁷ In large case series, the features most commonly reported were cough (62%), chest pain (56%), expectoration (42%), and fever (32%).¹⁷ Up to 10% of cases may develop systemic anaphylaxis during rupture.¹⁷ Depending on the state of the cyst, imaging studies contribute a rich semiology, which has been reviewed in depth by Pedrosa et al.⁶⁴ and Ramos et al.⁶⁷

Pulmonary dirofilariasis in humans is usually detected by way of radiographic abnormalities in asymptomatic patients or by the presence of nonspecific respiratory symptoms.¹³ The most common clinical sign is the presence of pulmonary nodules (persistent or transient) or granulomas.^{13,52,53}

Pulmonary Infiltrates

Pulmonary helminth infection is also detected when the patient develops respiratory symptoms (cough, expectoration, dyspnea, and occasionally hemoptysis or chest pain) in association with alveolar infiltrates on plain chest radiography. Concurrent nonpulmonary involvement can help to guide the diagnosis.

Without nonpulmonary involvement. The 2 typical clinical pictures are Löffler syndrome and tropical pulmonary eosinophilia. Löffler syndrome is one of the most confusing denominations in medicine. In addition to the linguistic problems it poses,⁶⁸ the term is used in 2 different ways in the medical literature. It is used to refer to both transient eosinophilic pulmonary infiltrates⁶⁹ and to endocarditis/myocarditis in a patient with eosinophilia.⁷⁰ In the first case, the original description of Löffler syndrome referred to the transit of a helminth (probably Ascaris species) through the lung,⁷¹ but the term was later applied to cases of pulmonary involvement and eosinophilia associated with parasitosis without transbronchial transit72 and even to transient pulmonary infiltrates caused by drug reactions.⁷³ In the strictest sense, the syndrome is characterized by the appearance of pulmonary infiltrates and peripheral blood eosinophilia secondary to transbronchial migration of Ascaris species.74 Although classic texts often assert that hookworm, and even Strongyloides species, can be associated with Löffler syndrome, well documented cases are rare.

Tropical pulmonary eosinophilia, however, is a well defined syndrome.⁷⁵ Its pathogenesis is a hypersensitivity reaction to antigens of lymphatic filariae (*Wuchereria* species and *Brugia* species). Clinically, this syndrome is found mainly among males whose average age falls somewhere between 20 and 30 years, and important racial differences exist—the highest prevalence is found

in India. The clinical picture is usually characterized by severe asthma that does not respond well to conventional treatment. No abnormalities are found in the chest radiograph of 20% of patients; in the other 80%, the most common finding is reticulonodular infiltrates located mainly in the intermediate and lower lung fields.

With nonpulmonary involvement. When there is nonpulmonary involvement, the main candidate diagnoses are Katayama syndrome, toxocariasis (visceral larva migrans), and *Strongyloides* hyperinfection syndrome.

Since Katayama syndrome is characteristic of acute schistosomiasis it is found more often in travelers than in immigrants.^{8,76} When taking a clinical history it is standard practice to check whether the patient has been in contact with potentially infected fresh water 15 days to 3 months before the appearance of signs and symptoms. In the complete form of the syndrome, patients present with fever, headache, generalized muscular pain, pain in the right hypochondrium, and nonspecific respiratory symptoms (cough, dyspnea). Respiratory symptoms are more common in S mansoni infection than in disease caused by S haematobium. Physical examination often reveals painful hepatomegaly and occasionally splenomegaly. The most common abnormal findings are eosinophilia (almost always present) and abnormalities in the chest radiograph, primarily micronodular infiltrates, alveolar consolidation, and bronchial wall thickening.77 This clinical picture is produced by a hypersensitivity reaction to the helminth. Since this reaction occurs during a stage in the parasite's life cycle before oviposition, direct parasitological studies (examination of stools and urine for eggs) are negative at this time.

Visceral toxocariasis (visceral larva migrans) is a childhood disease found primarily in children who eat dirt and/or bite their nails.^{15,78} The typical clinical signs are hepatic (painful hepatomegaly) and pulmonary (bronchospasm). Other manifestations that may occur include cutaneous symptoms (pruritus and urticaria), articular lesions (arthritis), myocarditis, glomerulonephritis, and neurological abnormalities (for example, epileptic seizures). The presence of elevated transaminase and immunoglobulin levels and eosinophilia is a very typical finding in basic blood analysis.

Strongyloides species infection in immunocompetent patients does not usually give rise to respiratory symptoms, although the presence of asthma has been attributed to this helminth in some cases. However, the situation is different in the case of disseminated strongyloidiasis, a condition usually caused hv hyperinfection.⁷⁹ Although cases of disseminated strongyloidiasis in immunocompetent individuals have been reported, this entity is usually associated with 2 risk factors: corticosteroid use and human T-cell lymphotrophic virus type 1 infection.^{79,80} In these circumstances, the rhabditiform larvae molt and become filariform larvae, which then enter the bloodstream. The

TABLE 4
Direct Diagnosis of the Helminthic Diseases That Affect
the Respiratory System

Genus	Species	Direct Diagnosis
Echinococcus	E granulosus	Visual identification of parasites in expectorated material*
Schistosoma		Visual identification of eggs in feces and urine
Paragonimus		Visual identification of eggs in sputum or feces
Ascaris	A lumbricoides	Visual identification of eggs in feces
Ancylostoma	A duodenale	Visual identification of eggs in feces
Necator	N americanus	Visual identification of eggs in feces
Strongyloides		Visual identification of larvae in feces, sputum or bronchoalveolar lavage (direct examination, Baermann technique, Harada-Mori technique, and culture in agar)
Wuchereria	W bancrofti	Detection of microfilariae in blood (Knott)
Brugia	B malayi B timori	Immunochromatographic test (Wuchereria species)
Dirofilaria	D immitis	None available
Toxocara		None available
Trichinella		Muscle biopsy

*Rare in practice (only undertaken when cystic material is expectorated)

pulmonary signs and symptoms are very varied and correspond to 2 lesional patterns found in isolation or in association: a) bacterial infection (caused by bacteria transported from the intestinal tract); and b) diffuse alveolar hemorrhage.⁷⁹⁻⁸³ The clinical picture varies considerably, ranging from presentations with very few symptoms to more severe disease characterized by dyspnea, variable cough, hemoptysis, and precordial pressure. Digestive symptoms are also very common (abdominal pain, nausea, vomiting, diarrhea, and constipation). Chest radiography often reveals bilateral or focal interstitial pulmonary infiltrates. Unlike the other entities discussed, disseminated strongyloidiasis is not associated with eosinophilia, and this makes it more difficult for the clinician to reach a tentative diagnosis. Filariform or rhabditiform larvae and even parasite eggs can be detected in sputum and other respiratory samples.

Miliary Pattern and Pulmonary Hypertension

Chronic schistosomiasis is characterized by a miliary pattern found in association with pulmonary hypertension (and even findings indicative of cor pulmonale).^{77,84} This form of the disease corresponds to a granulomatous inflammatory response secondary to schistosome egg embolization; the hypertension is secondary to the granulomatous lesions. The clinical signs and symptoms—which are caused by the pulmonary hypertension—include dyspnea and dull chest pain, and in some cases findings indicative of right heart failure. The most characteristic finding on

Genus	Species	Treatment	References
Echinococcus	E granulosus	Surgery and/or antiparasitic drugs (albendazole ± praziquantel)	4, 66, 67, 94, 95, 96
Schistosoma		Katayama fever: praziquantel, 20 mg/kg every 12 h for 3 consecutive days + corticosteroids	27, 97
		Chronic forms Praziquantel, 20 mg/kg every 12 hours (1 day) Symptomatic treatment	84
Paragonimus		Praziquantel, 75 mg/kg/day for 3 consecutive days Pleural drainage	85
Ascaris	A lumbricoides	Albendazole, 400 mg as a single dose	12
Ancylostoma	A duodenale		
Necator	N americanus		
Strongyloides		Ivermectin	11
Wuchereria	W bancrofti	Tropical pulmonary eosinophilia	75
Brugia	B malayi B timori	Classic treatment: diethylcarbamazine, 6 mg/kg/day for 21 days Alternative options: ivermectin + corticosteroids	
Dirofilaria	D immitis	Unnecessary	52, 53
Toxocara		Albendazole, 400 mg/12 h for 5 consecutive days	15
Trichinella		Albendazole, 400 mg/day for 3 days followed by albendazole, 400 mg/12 h for 15 days + corticosteroids	98

TABLE 5
Treatment of the Helminthic Diseases that Affect the Respiratory System

chest radiography is a miliary pattern (similar to that of tuberculosis) and the typical images associated with pulmonary hypertension.

Pleural Effusion

While pleural effusion may appear in several of the forms of helminthiasis mentioned above, this respiratory manifestation is particularly relevant in the case of paragonimiasis.⁸⁵ It is found in between 40% and 70% of patients and is associated with damage to the underlying lung parenchyma in the form of cystic lesions or nodules. While approximately 20% of patients in whom respiratory disease is detected by imaging studies are asymptomatic, the others present some symptom, such as cough or chest pain. An association with peripheral eosinophilia is very often found, particularly in cases with pleural involvement.

Muscular Involvement

Infection with different species of *Trichinella* primarily affects striated muscle tissue (skeletal or cardiac).⁸⁶ Consequently, pulmonary involvement in trichinosis is a result of involvement of the respiratory musculature and in particular of the diaphragm, the muscle most often affected.⁸⁷ More rarely, pulmonary symptoms may be due to the development of myocarditis and heart failure.⁸⁷

Diagnosis

Diagnosis of pulmonary helminthiasis depends initially on clinical suspicion based on the patterns discussed above. Except in the cases of pulmonary Strongyloides dirofilariasis and hyperinfection syndrome, peripheral blood eosinophilia is a common finding that can alert the clinician to suspect a possible diagnosis of helminthic disease. Once a tentative diagnosis has been reached, direct methods (detection of the parasite itself, or of specific proteins or genetic material) and indirect techniques (serology) are used to facilitate the final diagnosis.⁸⁸⁻⁹³ Table 4 summarizes the principal direct diagnostic techniques. Although commercial diagnostic procedures are available, we feel it is pertinent to indicate that these techniques can yield false results (both positive and negative), and that such failure gives rise to significant error in clinical practice (T. Gárate, personal communication).

Treatment

The treatment of helminthiasis affecting the respiratory system is principally pharmacological, with surgery being reserved for patients with hydatidosis.^{4,11,12,15,27,52,53,66,67,84,85,94-98} The drugs most commonly used are albendazole, ivermectin, praziquantel, and diethylcarbamazine—the last 3 of which are only available from suppliers outside Spain.

The treatment of pulmonary hydatidosis is based on surgery and/or pharmacotherapy (albendazole and/or praziquantel).^{4,66} The PAIR strategy (involving puncture, aspiration, injection, and re-aspiration) used in other areas of the body is not useful in this site. Surgery is the first-line treatment in the presence of large cysts, superficially located cysts, vital organ involvement, local complications, or a mass effect of cysts. For a comprehensive review of specific surgical techniques see Ramos et al.67 Irrespective of the technique used, 2 considerations are important: a) if feasible, preoperative treatment (with albendazole alone or in combination with praziguantel) for 1 month will reduce the viability of the parasite; 94,95 and b) it is essential to avoid the dissemination of protoscolices during the intervention. However, the utility of the intraoperative use of protoscolicidal agents (ethanol, hypertonic saline solution, and cetrimide) has not been clearly established. In addition to its preoperative utility, treatment with antiparasitic drugs is an appropriate option in cases that do not fulfill the abovementioned indications for surgery. The most effective agent is albendazole used alone or in combination with praziquantel, the effect of which is indirect as it serves to increase the concentrations of albendazole. While 3and 6-month cycles of albendazole were prescribed traditionally, with 15-day intervals between cycles, recent studies indicate that continuous treatment is more effective.95

Table 5 shows the most useful therapeutic regimes for the other parasites discussed.

REFERENCES

- Muñoz C, Pérez Arellano JL. Características generales de las enfermedades parasitarias. In: Ausina V, Moreno Guillén S, editors. Tratado SEIMC de enfermedades infecciosas y microbiología clínica. Madrid: Editorial Médica Panamericana. In press 2005.
- Pérez Arellano JL, Carranza C. Infecciones respiratorias importadas: nuevos retos y amenazas. Arch Bronconeumol. 2003; 39:289-91.
- Cremades Romero MJ. Parásitos en neumología. Arch Bronconeumol. 1998;34:500-8.
- McManus DP, Zhang W, Li J, Bartley PB. Echinococcosis. Lancet. 2003;362:1295-304.
- Mamere AE, Muglia VF, Simao GN, et al. Disseminated cysticercosis with pulmonary involvement. J Thorac Imag. 2004; 19:109-11.
- Mauad T, Battlehner CN, Bedrikow CL, Capelozzi VL, Saldiva PH. Case report: massive cardiopulmonary cysticercosis in a leukemic patient. Pathol Res Pract. 1997;193:527-9.
- Walts AE, Nivatpumin T, Epstein A. Pulmonary cysticercus. Mod Pathol. 1995;8:299-302.
- Ross AGP, Bartley PB, Sleigh AC, et al. Schistosomiasis. N Engl J Med. 2002;346:1212-20.
- 9. Blair D, Xu ZB, Agatsuma T. Paragonimiasis and the genus *Paragonimus*. Adv Parasitol. 1999;42:113-222.
- Vélez ID, Ortega JE, Velásquez L. Paragonimiasis: a view from Columbia. Clin Chest Med. 2002;23:421-31.
 Siddiqui AA, Berk SL. Diagnosis of *Strongyloides stercoralis*
- infection. Clin Infect Dis. 2001;33:1040-7.
- Horton J. Human gastrointestinal helminth infections: are they now neglected diseases? Trends Parasitol. 2003;19:527-31.
- Melrose WD. Lymphatic filariasis: new insights into an old disease. Int J Parasitol. 2002;32:947-60.

- Muro A, Genchi C, Cordero M, Simón F. Human dirofilariasis in the European Union. Trends Parasitol. 1999;15:386-9.
- Despommier D. Toxocariasis: clinical aspects, epidemiology, medical ecology, and molecular aspects. Clin Microbiol Rev. 2003;16:265-72.
- 16. Pozio E. New patterns of *Trichinella* infection. Vet Parasitol. 2001;98:133-48.
- Burgos R, Varela A, Castedo E, et al. Pulmonary hydatidosis: surgical treatment and follow-up of 240 cases. Eur J Cardiothorac Surg. 1999;16:628-34.
- Crompton DWT. Ascaris and ascariasis. Adv Parasitol. 2001;48: 285-375.
- Hotez PJ, Brooker S, Bethony JM, Bottazzi ME, Loukas A, Xiao S. Hookworm infection. N Engl J Med. 2004;351:799-807.
- Cremades Romero MJ, Pellicer Ciscar C, Menéndez Villanueva R, et al. Infección por *Strongyloides stercoralis* en pacientes con patología bronquial obstructiva. Arch Bronconeumol. 1997;33:384-8.
- Echeverri A, Long RF, Check W, Burnett C. Pulmonary dirofilariasis. Ann Thorac Surg. 1999;67:201-2.
- Espinoza Saavedra E, Pérez Arellano JL, Sánchez Martín MM, Muro Álvarez A. Parasitosis de interés en nuestro medio: aspectos actuales de la toxocariosis humana. Med Integr. 2000;36:387-95.
- Bourée P. Hydatidosis: dynamics of transmission. World J Surg. 2001;25:4-9.
- 24. Romig T. Epidemiology of echinococcosis. Langenbecks Arch Surg. 2003;388:209-17.
- 25. Hidalgo Pascual M, Barquet Esteve N. Hidatidosis hepática. Estudio de una serie de 7.435 casos. Parte I: aspectos generales, epidemiología y diagnóstico. Rev Esp Enferm Apar Dig. 1987;71: 1-6.
- 26. Available from: http://www.isciii.es/publico/
- Fenwick A, Savioli L, Engels D, Robert Bergquist N, Todd MH. Drugs for the control of parasitic diseases: current status and development in schistosomiasis. Trends Parasitol. 2003;19:509-15.
- Engels D, Chitsulo L, Montresor A, Savioli L. The global epidemiological situation of schistosomiasis and new approaches to control and research. Acta Trop. 2002;82:139-46.
- Southgate VR, Wright CA, Laaziri HM, Knowles RJ. Is *Planorbarius metidjensis* compatible with *Schistosoma haematobium* and *S. bovis*? Bull Soc Pathol Exot Filiales. 1984;77:409-506.
- 30. Pardo J, Carranza C, Turrientes MC, et al. Utility of *Schistosoma bovis* adult worm antigens for diagnosis of human schistosomiasis by enzyme-linked immunosorbent assay and electroimmunotransfer blot techniques. Clin Diagn Lab Immunol. 2004;11:1165-70.
- Roca C, Balanzo X, Gascón J, et al. Comparative, clinicoepidemiologic study of *Schistosoma mansoni* infections in travellers and immigrants in Spain. Eur J Clin Microbiol Infect Dis. 2002;21:219-23.
- Elcuaz R, Armas M, Ramírez M, et al. Brote de esquistosomiasis en un grupo de viajeros procedentes de Burkina Fasso. Enferm Infecc Microbiol Clin. 1998;16:367-9.
- Keiser J, Utzinger J. Chemotherapy for major food-borne trematodes: a review. Expert Opin Pharmacother. 2004;5:1711-26.
 deFrain M, Hooker R. North American paragonimiasis: case
- report of a severe clinical infection. Chest. 2002;121:1368-72.
- 35. Moyou-Somo R, Kefie-Arrey C, Dreyfuss G, Dumas M. An epidemiological study of pleuropulmonary paragonimiasis among pupils in the peri-urban zone of Kumba town, Meme Division, Cameroon. BMC Public Health. 2003;3:40.
- Mukae H, Taniguchi H, Matsumoto N, et al. Clinicoradiologic features of pleuropulmonary *Paragonimus westermani* on Kyusyu Island, Japan. Chest. 2001;120:514-20.
- Ananos G, Trilla A, Graus F, Mas J, Corachan M, Soriano E. Paragonimiasis y tuberculosis pulmonar. Med Clin (Barc). 1992; 98:257-9.
- 38. Watkins BM. Drugs for the control of parasitic diseases: current status and development. Trends Parasitol. 2003;19:477-9.
- 39. Martín Sánchez AM, Hernández García A, González Fernández M, Afonso Rodríguez O, Hernández Cabrera M, Pérez Arellano JL. Parasitosis intestinales en población inmigrante subsahariana asintomática. Gran Canaria 2000. Rev Clin Esp. 2004;204:14-7.
- Sarinas PS, Chitkara RK. Ascariasis and hookworm. Semin Respir Infect. 1997;12:130-7.
- Jarabo MT, García-Morán NP, García-Morán JI. Prevalencia de parasitosis intestinales en una poblacion escolar. Enferm Infecc Microbiol Clin. 1995;13:464-8.

- 42. Martín-Sánchez AM, Elcuaz R, Pardo J, et al. Registro de parasitosis en Gran Canaria. Estudio retrospectivo de 1 año (III). Helmintosis e infestaciones por artrópodos. Proceedings of the 3rd SEMTSI Congress 2002; February 28-March 2; Cuenca. Cuenca: SEMTSI; 2002. p. 37-8.
- Roca C, Balanzo X, Sauca G, Fernández-Roure JL, Boixeda R, Ballester M. Uncinariasis importada por inmigrantes africanos: estudio de 285 casos. Med Clin (Barc). 2003;121:139-41.
- Jorgensen T, Montresor A, Savioli L. Effectively controlling strongyloidiasis. Parasitol Today. 1996;12:164.
- Dorris M, Viney ME, Blaxter ML. Molecular phylogenetic analysis of the genus *Strongyloides* and related nematodes. Int J Parasitol. 2002;32:1507-17.
- 46. Díaz J, Igual R, Alonso MC, Moreno MJ. Estudio del parasitismo intestinal en inmigrantes de la comarca de La Safor (Comunidad Valenciana). Med Clin (Barc). 2002;119:36.
- 47. Alcaraz CO, Adell RI, Sánchez PS, et al. Characteristics and geographical profile of strongyloidiasis in healthcare area 11 of the Valencian community (Spain). J Infect. 2004;49:152-8.
- Cremades Romero MJ, Martínez García MA, Menéndez Villanueva R, Cremades Romero ML, Pemán García JP. Infección por Strongyloides stercoralis en un paciente con obstruccion cronica al flujo aereo cortico-dependiente. Arch Bronconeumol. 1996;32:430-1.
- López-Calleja AI, Torres L, Revillo MJ, Clavel A, Arazo P. Dolor cólico en hipogastrio y eosinofilia en paciente procedente de Gambia. Enferm Infecc Microbiol Clin. 2003;21:315-6.
- 50. Available from: http://www.who.int/ctd/filariasis/diseasestatus/ geographical.html
- 51. Carranza C, Pardo J, Hernández-Cabrera M, et al. Especificidad del ICT filariasis (Binax[®]) en el diagnóstico de la infección por *Wuchereria bancrofti*. Proceedings of the 4th SEMTSI Congress; 2004, July 18-22; Valencia. Valencia: SEMTSI; 2004. p. 198.
- Cordero M, Muro A, Simón F, Tapia JI, Espinoza E. Are transient pulmonary solitary nodules a common event in human dirofilariosis? Clin Investig. 1992;70:437-40.
 Cordero M, Muñoz MR, Muro A, Simón F. Transient solitary
- Cordero M, Muñoz MR, Muro A, Simón F. Transient solitary pulmonary nodule caused by *Dirofilaria immitis*. Eur Respir J. 1990;3:1070-1.
- Montoya JA, Morales M, Ferrer O, Molina JM, Corbera JA. The prevalence of *Dirofilaria immitis* in Gran Canaria, Canary Islands, Spain (1994-1996). Vet Parasitol. 1998;75:221-6.
- 55. Liu M, Boireau P. Trichinellosis in China: epidemiology and control. Trends Parasitol. 2002;18:553-6.
- Martínez J, Pérez-Serrano J, Bernadina WE, Rodríguez-Caabeiro F. Stress response to cold in *Trichinella* species. Cryobiology. 2001;43:293-302.
- Rodríguez de las Parras E, Rodríguez-Ferrer M, Nieto-Martínez J, Ubeira FM, Garate-Ormaechea T. Revisión de los brotes de triquinelosis detectados en España durante 1990-2001. Enferm Infecc Microbiol Clin. 2004;22:70-6.
- Fenoy S, Cuéllar C, Guillén JL. Serological evidence of toxocariasis in patients from Spain with a clinical suspicion of visceral larva migrans. J Helminthol. 1997;71:9-12.
- Jiménez JF, Valladares B, Fernández-Palacios JM, de Armas F, del Castillo A. A serologic study of human toxocariasis in the Canary Islands (Spain): environmental influences. Am J Trop Med Hyg. 1997;56:113-5.
- Portus M, Riera C, Prats G. A serological survey of toxocariasis in patients and healthy donors in Barcelona (Spain). Eur J Epidemiol. 1989;5:224-7.
- Conde García L, Muro Álvarez A, Simón Martín F. Epidemiological studies on toxocariasis and visceral larva migrans in a zone of western Spain. Ann Trop Med Parasitol. 1989;83:615-20.
- Guerra A, Navarro C, de Guevara CL. Seroprevalence of toxocariasis in children and a case of VLM. Eur J Epidemiol. 1995;11:701-2.
- 63. Hueto Pérez de Heredia J, Pérez de las Casas M, Domínguez del Valle J, Vila Mayo E, Urquía Brana M, Gómez Dorronsoro M. Hidatidosis torácica. Nuestra experiencia en los últimos quince años. Rev Clin Esp. 1999;199:13-7.
- Pedrosa I, Saiz A, Arrazola J, Ferreiros J, Pedrosa CS. Hydatid disease: radiologic and pathologic features and complications. Radiographics. 2000;20:795-817.
- Schantz PM. Echinococcosis. In: Guerrant RL, Walker DH, Weller PF, editors. Tropical infectious diseases. Principles, pathogens & practice. Philadelphia: Churchill Livingstone; 1999. p. 1005-25.

- 66. Gottstein B, Reichen J. Hydatid lung disease (echinococcosis/ hydatidosis). Clin Chest Med. 2002;23:397-408.
- Ramos G, Orduña A, García-Yuste M. Hydatid cyst of the lung: diagnosis and treatment. World J Surg. 2001;25:46-57.
- López Jiménez L. Löffler, acaso Loeffler, pero jamás Löeffler. Rev Clin Esp. 2004;204:292.
- Savani DM, Sharma OP. Eosinophilic lung disease in the tropics. Clin Chest Med. 2002;23:377-96.
- Fernández FJ, Berjón J, Ruiz V, Alcasena MS, Imizcoz MA, Lezaun R. Fibrosis endomiocárdica tropical o enfermedad de Davies. A propósito de un caso. Rev Esp Cardiol. 2001;54:235-8.
- Löffler W. Zur Differential-Diagnose der Lungenin Filtierungen III. Uber Fluchtige Succedan-Infiltrate (mit Eosinonophilie). Beitr Klin Tuberk. 1932;79:368-81.
- Lee HK, Jin SL, Lee HP, Choi SJ, Yum HK. Loffler's syndrome associated with *Clonorchis sinensis* infestation. Korean J Intern Med. 2003;18:255-9.
- Kaufmann D, Pichler W, Beer JH. Severe episode of high fever with rash, lymphadenopathy, neutropenia, and eosinophilia after minocycline therapy for acne. Arch Intern Med. 1994;154: 1983-4.
- 74. Tordera P, Navarro A, La Fuente M, Cano J, la Cruz J, Peman J. Un nuevo caso de Löeffler. Rev Clin Esp. 2002;202:667-8.
- Ong RK, Doyle RL. Tropical pulmonary eosinophilia. Chest. 1998;113:1673-9.
- Bou A, Gascón J,Valls ME, Corachan M. Fiebre de Katayama en turistas españoles: análisis de 25 casos. Med Clin (Barc). 2001;116:220-2.
- Waldman AD, Day JH, Shaw P, Bryceson AD. Subacute pulmonary granulomatous schistosomiasis: high resolution CT appearances–another cause of the halo sign. Br J Radiol. 2001;74: 1052-5.
- Altcheh J, Nallar M, Conca M, Biancardi M, Freilij H. Toxocariasis: aspectos clínicos y de laboratorio en 54 pacientes. An Pediatr (Barc). 2003;58:425-31.
- Keiser PB, Nutman TB. Strongyloides stercoralis in the immunocompromised population. Clin Microbiol Rev. 2004;17: 208-17.
- Lim S, Katz K, Krajden S, Fuksa M, Keystone JS, Kain KC. Complicated and fatal *Strongyloides* infection in Canadians: risk factors, diagnosis and management. CMAJ. 2004;171:479-84.
- Upadhyay D, Corbridge T, Jain M, Shah R. Pulmonary hyperinfection syndrome with *Strongyloides stercoralis*. Am J Med. 2001;111:167-9.
- Kinjo T, Tsuhako K, Nakazato I, et al. Extensive intra-alveolar haemorrhage caused by disseminated strongyloidiasis. Int J Parasitol. 1998;28:323-30.

- Ochoa MD, Ramírez-Mendoza P, Ochoa G, Vargas MH, Alba-Cruz R, Rico-Méndez FG. Nódulos bronquiales producidos por *Strongyloides stercoralis* como causa de obstrucción bronquial. Arch Bronconeumol. 2003;39:524-6.
- Schwartz E. Pulmonary schistosomiasis. Clin Chest Med. 2002; 23:433-43.
- Nakamura-Uchiyama F, Mukae H, Nawa Y. Paragonimiasis: a Japanese perspective. Clin Chest Med. 2002;23:409-20.
- Bruschi F, Murrell KD. Trichinellosis. In: Guerrant RL, Walker DH, Weller PF, editors. Tropical infectious diseases. Principles, pathogens & practice. Philadelphia: Churchill Livingstone; 1999. p. 917-25.
- Olsen BS, Villella JB, Gould SE. Contribution of *Trichinella spiralis* in muscles of experimentally infected swine. J Parasitol. 1964;50:489-95.
- Compton SJ, Celum CL, Lee C, et al. Trichinosis with ventilatory failure and persistent myocarditis. Clin Infect Dis. 1993;16: 500-4.
- Zhang W, Li J, McManus DP. Concepts in immunology and diagnosis of hydatid disease. Clin Microbiol Rev. 2003;16:18-36.
- Siles-Lucas M, Gottstein B. Molecular tools for the diagnosis of cystic and alveolar echinococcosis. Trop Med Int Health. 2001; 6:463-75.
- Melrose WD, Turner PF, Pisters P, Turner B. An improved Knott's concentration test for the detection of microfilariae. Trans R Soc Trop Med Hyg. 2000;94:176.
- Melrose WD, Durrheim DD, Burgess GW. Update on immunological tests for lymphatic filariasis. Trends Parasitol. 2004;20:255-7.
- Perera L, Muro A, Cordero M, Villar E, Simón F. Evaluation of a 22 kDa *Dirofilaria immitis* antigen for the immunodiagnosis of human pulmonary dirofilariosis. Trop Med Parasitol. 1994;45: 249-52.
- Morris DL. Pre-operative albendazole therapy for hydatid cyst. Br J Surg. 1987;74:805-6.
- 95. Cobo F, Yarnoz C, Sesma B, et al. Albendazole plus praziquantel versus albendazole alone as a pre-operative treatment in intraabdominal hydatisosis caused by *Echinococcus granulosus*. Trop Med Int Health. 1998;3:462-6.
- Franchi C, Di Vico B, Teggi A. Long-term evaluation of patients with hydatidosis treated with benzimidazole carbamates. Clin Infect Dis. 1999;29:304-9.
- Corachan M. Schistosomiasis and international travel. Clin Infect Dis. 2002;35:446-50.
- 98. Bruschi F, Murrell KD. New aspects of human trichinellosis: the impact of new *Trichinella* species. Postgrad Med J. 2002;78: 15-22.