

# ARCHIVOS DE **Bronconeumología**

ARCHIVOS DE Bronconeumología

www.archbronconeumol.org

## Clinical Image

## [Translated article] The Spitting Stones: A Case of Broncholithiasis



The spitting stones: a propósito de un caso de broncolitiasis

Anastasiya Torba\*, Violeta Esteban, Leyre Bouzas, Eusebi Chiner

Servicio de Neumología, Hospital Universitario San Juan de Alicante, Alicante, Spain

We report the case of a 66-year-old man with a history of bronchiectasis since his youth due to bronchopneumonia in child-hood, untreated to date. He has self-limiting episodes of recurrent hemoptysis that are treated with antibiotics. He was admitted for a 20-day history of non-threatening hemoptysis.

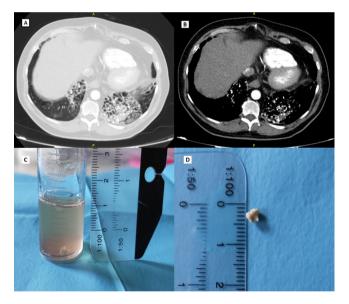

**Fig. 1.** (A) Computed tomography with lung parenchymal window, axial slice. (B) Computed tomography with mediastinal window, axial slice. Cylindrical bronchiectasis predominantly in both lung bases, containing multiple calcified hyperdense images consistent with broncholiths. (C) A calcified, rounded body with slightly irregular edges measuring  $4 \times 3 \, \text{mm}$  consistent with broncholith found in the bronchial aspiration tube. (D) Same fresh specimen.

Computed tomography (CT): multiple bronchiectasis in lower lobes, with areas of atelectasis and broncholithiasis (Fig. 1A and B). FACED score: 5 points.

In the targeted medical history, the patient reported that he has had recurrent episodes of expectoration of whitish, foul-smelling stones (lithoptysis) for years. During fiberoptic bronchoscopy, an irregular broncholith of  $4 \times 3$  mm was retrieved (Fig. 1C and D).

Broncholithiasis is a very rare disease, characterized by the presence of endo-, peri- or transbronchial calcifications, which appear in association with various processes, the most frequent being *Mycobacterium tuberculosis* infection.<sup>1</sup> Clinically it is characterized by cough (45%–100%), hemoptysis (26%–75%), rarely lithoptysis (6%–26%, but this finding is very characteristic), wheezing, and purulent expectoration, among others.<sup>2</sup> The diagnosis is made by CT scan, while bronchoscopy can be both diagnostic and therapeutic. Treatment is usually conservative. As in our case, preventive and maintenance treatment of the disease is essential in bronchiectasis.

### **Conflict of interests**

The authors state that they have no conflict of interests.

#### References

- Alshabani K, Ghosh S, Arrossi AV, Mehta AC. Broncholithiasis—a review. Chest. 2019;156:445–55, http://dx.doi.org/10.1016/j.chest.2019.05.012.
- Sancho JN, Chiner E, Camarasa A. Litoptisis recurrente en un paciente con bronquiectasias. Arch Bronconeumol. 2009;45:157–8, http://dx.doi.org/10.1016/j.arbres.2008.04.004.

E-mail address: anastasiya.torba@gmail.com (A. Torba).

DOI of original article: https://doi.org/10.1016/j.arbres.2021.08.018

<sup>\*</sup> Corresponding author.