

# ARCHIVOS DE Bronconeumología



#### www.archbronconeumol.org

### [Translated article] Pulmonary Vascular Tone Dysregulation and Microthrombosis in COVID-19



Desregulación del tono vascular pulmonar y microtrombosis en COVID-19

#### Introduction

Editorial

A great number of high-quality original articles addressing SARS-CoV-2 infection were published during the pandemic, yet we still have much to learn about its pathophysiology. To glean more information, we must turn to multidisciplinary evidence to analyze a disease in which clinical observation takes precedence over the usual diagnostic imaging studies that, in most cases, have proved insufficient for the study of a disease that targets small vessel. We have dropped the term COVID-19 pneumonia, now that we can assume that we are dealing with a multisystemic disease. For many months, we became embroiled in the notions of a thromboinflammatory state and hypercoagulability but, finally, the concept of endothelial damage has prevailed. In this article, we will focus on the lung, the area that has been studied in greatest depth in COVID-19. In an attempt to answer at least some of the many outstanding questions, we will interpret pulmonary events in SARS-CoV-2 infection from the perspective of both the enduring concepts of coagulopathy and vascular plexus, and emerging ideas on vascular tone dysregulation.

### The lung

The presence of microthrombi in small-caliber arteries (<1 mm) is a common finding that has been observed in up to 86% of pulmonary necropsies.<sup>1</sup> The mechanism of microthrombi formation is associated with COVID-related endothelial disease, and is the result of the direct infection of endothelial cells by SARS-CoV-2, which predisposes the host to thrombosis and alters vascular tone, redox balance, and acute and chronic inflammatory reactions affecting the vascular wall.<sup>2</sup> Severe respiratory failure occurs in <5% of COVID-19 patients, in whom multiple pathogenic mechanisms (V/Q mismatch, diffusion changes, shunt effect, and increased dead space) frequently coexist, complicating therapeutic management and casting a shadow on prognosis. Brain stem and respiratory center changes associated with SARS-CoV-2 pathophysiology have been described,<sup>3</sup> and may also be responsible for the discrepancy between the sensation of dyspnea and work of breathing so frequently observed in our patients.

# Coagulopathy, vascular plexus, and the alveolocapillary membrane

SARS-CoV-2 coagulopathy is characterized by very high D-dimer levels and no marked changes in other hemostasis parameters, and is associated with various thrombotic complications and disease severity.<sup>4</sup> The overall incidence of pulmonary embolism in these patients is currently estimated to be 17%, but this rate is higher in more severe patients, in whom microthrombosis appears to be related to the severity of symptoms.<sup>5</sup>

The endothelial cells are responsible for maintaining barrier function and vascular integrity, while preventing inflammation by limiting its interaction with immune cells and platelets. Pericytes are cells derived from mesenchymal stem cells that, together with the endothelial cells, create the functional vascular plexus of the capillaries.<sup>2</sup> Pericytes are responsible for long-lasting capillary constriction in ischemia-reperfusion processes, and their dysfunction causes capillary regression. In patients with "diabesity" (obesity and type 2 diabetes), increased oxidative stress with elevated intracellular levels of reactive oxygen species (ROS) promotes the production of proinflammatory cytokines (IL-1 $\beta$ , IL-6, and TNF) and PGI2. This, in turn, induces endothelial cell apoptosis<sup>6</sup> and reduces the ischemic preconditioning that normally would help cope with the infection. Some authors have argued that endothelial dysfunction is the result of direct infection by the virus: SARS-CoV-2 binds to the angiotensin-converting enzyme (ACE)-II receptor, which is expressed in large amounts in endothelial cells and pneumocytes. This has the effect of reducing ACE-II receptor activity, preventing angiotensin II inactivation and conversion to angiotensin I. Increased angiotensin II stimulates vascular constriction, and decreased angiotensin I suppresses nitric oxide production, which increases leukocyte and platelet adhesion<sup>7</sup> (Fig. 1A). SARS-CoV-2 infection also activates tissue factor expression, not only in the endothelial cells, but also on the surface of macrophages and monocytes, thus initiating the coagulation cascade. All these factors cause vasoconstriction, platelet aggregation, and microthrombosis (Fig. 1B), as demonstrated in recent post-mortem studies, where capillary vascular damage with

DOI of original article: https://doi.org/10.1016/j.arbres.2021.05.007

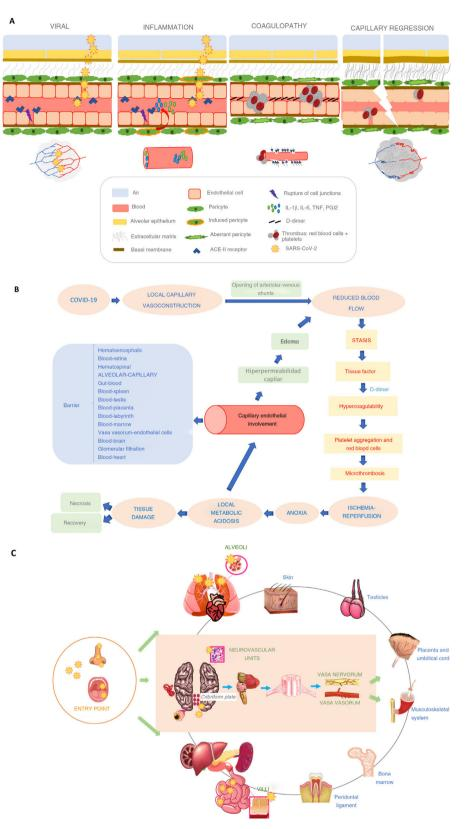

Fig. 1. (A) Alveolocapillary barrier damage caused by SARS-CoV-2 infection. (B) Multisystemic physiopathology of COVID-19. (C) Central and peripheral mechanisms responsible for the dysregulation of vascular tone in SARS-CoV-2 infection.

abundant microthrombi was observed,<sup>8</sup> especially in patients with severe disease. Pericytes share a basal membrane with endothelial cells in the distal pulmonary capillaries, where gas exchange is performed. The breakdown of the dialog between pericytes and endothelial cells interrupts alveolocapillary homeostasis, resulting in a proinflammatory and procoagulant state that leads to the loss of pericytes, resulting in an immature vascular network that will lead to air leaks in the alveoli and thrombus formation in the capillaries<sup>6,9,10</sup> (Fig. 1 A). These factors, along with vasculitis, are responsible for severe acute respiratory syndrome, while patients with diabesity have a greater predisposition to severe complications. Pulmonary angiography with multidetector computed tomography and iodine mapping in these patients reveals coexisting areas of inflammatory pneumonia, hypoperfusion, and thrombosis of the distal vessels that are difficult to detect with other diagnostic tools.<sup>11</sup> Microthrombi have been found not only in the lungs, but also in the heart, kidneys, and liver of COVID-19 patients,<sup>12</sup> confirming the presence of generalized thrombotic microangiopathy in these patients, and reminding us that endothelial dysfunction is an important precursor to subsequent cardiovascular events.

### Vascular tone dysregulation

Alonso et al. were the first to describe multisystemic Raynaud's phenomenon, including pulmonary Raynaud's, in COVID-19 patients.<sup>13</sup> Natatello et al. subsequently described capillaroscopic changes in patients with COVID-19.<sup>14</sup> These vascular tone findings suggest that pulse oximetry measurements could be incorrect, leading to poor management of hospitalized patients consisting in over-administration of oxygen to poorly perfused areas and doubts as to whether this procedure might help or further damage patients' alveoli. It is clear that the vessel diameter of the microvascular bed makes it more sensitive to Raynaud's phenomenon. The number of studies of potent vasodilator agents in COVID-19 associated with standard corticosteroid and anticoagulation therapy is increasing, and ongoing clinical trials are investigating the administration of PDE5 inhibitors to dysmetabolic patients.<sup>15</sup>

Pericyte dysfunction causes capillary regression that is clearly associated with diseases such as diabetes mellitus, ischemia/infarction, hypertension, heart failure, neurodegenerative diseases, infectious diseases (e.g. sepsis), and cancer.<sup>10</sup> COVID-19 could undoubtedly be added to this long list. However, vascular tone regulation is complex, because it involves not only mediators derived from the endothelium, but also central and peripheral neurogenic mechanisms, including those occurring in the alveolocapillary barrier and other systemic barriers (Fig. 1C). While some of these proposals may still be rough around the edges, we believe they continue to drive discussions that will further advance our understanding of this disease. The nature of capillary dysfunction in COVID-19 is still not well understood, and more translational research studies are needed to shed light on the matter.

#### References

 Carsana L, Sonzogni A, Nasr A, Rossi RS, Pellegrinello A, Zerbi P, et al. Pulmonary post-mortem findings in a series of COVID-19 cases from northern ltaly: a two-center descriptive study. Lancet Infect Dis. 2020;20:1135–40, http://dx.doi.org/10.1016/S1473-3099(20)30434-5.

- Gimbrone MA Jr, García-Cardeña G. Endothelial cell dysfunction and the pathobiology of atherosclerosis. Circ Res. 2016;118:620–36.
- Manganelli F, Vargas M, Iovino A, Iacovazzo C, Santoro L, Servillo G. Brainstein involvement and respiratory failure in COVID-19. Neurol Sci. 2020;41:1663–5, http://dx.doi.org/10.1007/s10072-020-04487-2.
- 4. Iba T, Levy JH, Levi M, Thachil J. Coagulopathy in COVID-19. J Thromb Haemost. 2020;18:2103–9, http://dx.doi.org/10.1111/jth.14975.
- Jiménez D, García-Sánchez A, Rali P, Muriel A, Bikdeli B, Ruiz-Artacho P, et al. Incidence of VTE and bleeding among hospitalized patients with coronavirus disease 2019: a systematic review and meta-analysis. Chest. 2021;159:1182–96, http://dx.doi.org/10.1016/j.chest.2020.11.005.
- Tewuen LA, Geldhof V, Pasut A, Carmeliet P. COVID-19: the vasculature unleashed. Nat Rev Inmunol. 2020;20:389–91, http://dx.doi.org/10.1038/s41577-020-0343-0.
- Iba T, Connors JM, Levy JH. The coagulopathy, endotheliopathy, and vasculitis of COVID-19. Inflamm Res. 2020;69:1181–9, http://dx.doi.org/10.1007/s00011-020-01401-6.
- Rapkiewicz AV, Mai X, Carsons SE, Pittaluga S, Kleiner DE, Thomas S, et al. Megakaryocites and platelet-fibrin thrombi characterize multi-organ thrombosis at autopsy in COVID-19. A case series. E Clin Med. 2020;24:100434, http://dx.doi.org/10.1016/j.eclinm.2020.100434.
- Roberts KA, Colley L, Agbaedeng TA, Ellison-Hughes GM, Ross MD. Vascular manifestations of COVID-19 – thromboembolism and microvascular dysfunction. Front Cardiovasc Med. 2020;7:598400, http://dx.doi.org/10.3389/fcvm.2020.598400.
- Kemp SS, Aguera KN, Cha B, Davis GE. Defining endothelial cellderived factors that promote pericyte recruitment and capillary network assembly. Arterioscler Thromb Vasc Biol. 2020;40:2632–48, http://dx.doi.org/10.1161/ATVBAHA.120.314948.
- 11. Pérez Dueñas V, Allona Krauel M, Agrela Rojas E, Ramírez Prieti MT, Díez Izquierdo L, López de la Guaria U, et al. Blue lungs in COVID-19 patients: a step beyond the diagnosis of pulmonary thromboembolism using MDCT with iodine mapping. Arch. Bronconeumol. 2021;57 Suppl. 1:35–46, http://dx.doi.org/10.1016/j.arbres.2020.07.031.
- Guo T, Fan Y, Chen M, Wu X, Zhang L, He T, et al. Cardiovascular implications of fatal outcomes of patients with coronavirus disease 2019 (COVID-19). JAMA Cardiol. 2020;5:811–8, http://dx.doi.org/10.1001/jamacardio.2020.1017.
- Alonso MN, Mata-Forte T, García-León N, Vullo PA, Ramirez-Olivencia G, Estébanez M, et al. Incidence, characteristics laboratory findings and outcomes in acro-ischemia in COVID-19 patients. Vasc Health Risk Manag. 2020;16:467–78, http://dx.doi.org/10.2147/VHRM.S276530.
- Natalello G, de Luca G, Gigante L, Campochiaro C, de Lorenzis E, Verardi L, et al. Nailfold capillaroscopy findings in patients with coronavirus disease 2019: broadening the spectrum of COVID-19 microvascular involvement. Microvasc Res. 2021;133:104071, http://dx.doi.org/10.1016/j.mvr.2020.104071.
- 15. Isidori AM, Giannetta E, Pofi R, Venneri MA, Gianfrilli D, Campolo F, et al. Targeting the NO-cGMP-PDE5 pathway in COVID-19 infection. The DEDALO project. Andrology. 2021;9:33–8, http://dx.doi.org/10.1111/andr.12837.

María Noelia Alonso<sup>a,b,\*</sup>, José Javier Jareño Esteban<sup>c</sup>, Natalia García-León<sup>b,d</sup>

<sup>a</sup> Servicio de Angiología y Cirugía Vascular, Hospital Central de la Defensa Gómez-Ulla, Centro Sanitario de Vida y Esperanza, Madrid, Spain

<sup>b</sup> Comité de Trombosis y Anticoagulación, Hospital Central de la Defensa Gómez-Ulla, Centro Sanitario de Vida y Esperanza, Madrid, Spain

<sup>c</sup> Servicio de Neumología, Hospital Central de la Defensa Gómez-Ulla, Centro Sanitario de Vida y Esperanza, Madrid, Spain <sup>d</sup> Servicio de Hematología, Hospital Central de la Defensa Gómez-Ulla, Centro Sanitario de Vida y Esperanza, Madrid, Spain

> Corresponding author. E-mail address: imagenvascular@gmail.com (M.N. Alonso).

> > https://twitter.com/@AlonsoMN3