

Clinical Image

Tracheobronchial Aspergillosis in a Lung Transplant Recipient  
Aspergilosis traqueobronquial en un receptor de trasplante de pulmón

Catarina Sousa\*, Carla Damas

Pulmonology Department, Centro Hospitalar Universitário de São João, Porto, Portugal

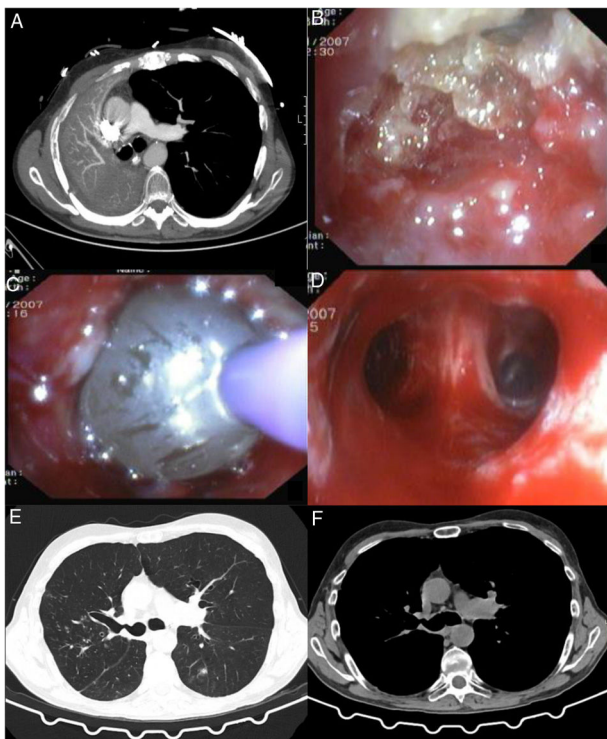

Fig. 1.

The authors report the case of a 54-year-old male patient submitted to bipulmonary transplant due to chronic obstructive pulmonary disease. According to surgical registries, a continuous running suture on membranous and an interrupted suture on

cartilaginous portion of bronchus was made. Surveillance bronchoscopy was performed during the first three months without evidence of airway complications. The patient was immunosuppressed with tacrolimus and mycophenolate. Eight months after transplantation, he developed dyspnea, and functional tests showed marked FEV1 decreased. Chest CT detected complete atelectasis of right lung (Fig. 1A) and bronchoscopy occlusion of right main bronchus by a yellowish hard mass (Fig. 1B). Histological and microbiological examination confirmed *Aspergillus* infection. The patient underwent rigid bronchoscopy with mechanical deobstruction (Fig. 1C and D) and began therapy with amphotericin B followed by posaconazole. A follow-up CT image, four months after, showed marked improvement with resolution of atelectasis, however, with a stenosis in the emergence of right upper lobar bronchus (Fig. 1E). The patient maintains endoscopic and microbiologic surveillance, according to clinical and functional evolution.

*Aspergillus* infections are common following lung transplantation, with diverse and complex manifestations.<sup>1,2</sup> Anastomotic infections should be a complication to fear despite antifungal prophylaxis. Routine bronchoscopy plays an important role, not only as a means to diagnose but also for therapeutic purposes, namely in early diagnosis of suture complications.

References

1. Remund KF, Best M, Egan JJ. Infections relevant to lung transplantation. Proc Am Thorac Soc. 2009;6:94–100. <http://dx.doi.org/10.1513/pats.200809-113GO>.
2. Speich R, van der Bij W. Epidemiology and management of infections after lung transplantation. Clin Infect Dis. 2001;33 Suppl. 1:S58–65. <http://dx.doi.org/10.1086/320906>.

\* Corresponding author.  
E-mail address: [catarinacsousa@gmail.com](mailto:catarinacsousa@gmail.com) (C. Sousa).