

ARCHIVOS DE **Bronconeumología**



www.archbronconeumol.org

Scientific Letters

Mature Cystic Teratoma of the Lung With a Somatic-Like Malignant Component in a Patient With Testicular Germ-Cell Tumor



Teratoma quístico maduro de pulmón con componente maligno de tipo somático en un paciente con un tumor testicular de células germinales

Dear Editor:

In urological oncology, the diagnosis of *teratoma with a somatic-like malignant component* refers to the presence of a malignant neoplasm, e.g. carcinoma or sarcoma, either within a teratoma of the genital tract (usually the testis) or, more commonly, in a metastasis, following initial cisplatin therapy. The somatic-type malignancy (STM) most widely observed in germ cell tumors (GCT) is rhabdomyosarcoma; neuroendocrine carcinoma is extremely rare. ²

We report on a 40-year-old patient who had undergone surgery seven years earlier for a malignant mixed germ-cell tumor of the right testicle with pulmonary and retroperitoneal metastasis, and received cisplatin therapy. At recent check-up, CT scans revealed some enlargement of known lung lesions; blood alpha-fetoprotein levels were also slightly elevated (AFP: 9 ng/ML). Since needlebiopsy findings were inconclusive, lung nodules were all excised

by videothoracoscopy. Histological examination of them revealed a multicystic lesion containing solid areas. The cystic component was lined by squamous, respiratory and intestinal epithelium, a finding consistent with a mature teratoma. The solid component comprised tumor cell nests displaying peripheral pallisading, an organoid arrangement with rosette formation, focal necrosis and a high mitotic rate (6/10 HPF) (Fig. 1A). No elements characteristic of immature teratoma were observed. Immunohistochemical analysis revealed patchy focal positivity for CK7, CK20, CDX2 and SOX2 in the cylindrical epithelial cells of the cystic component (Fig. 1B and C). Solid-component cells stained positive for cytokeratin (AE1/AE3), chromogranin-A (Fig. 1D), synaptophysin, and cytoplasmic OCT4, and negative for CD56. Staining for neural development transcription factors (TTF1, ASCL1 and POU3F2) was positive only for POU3F2 (nuclear). Since tests using a broad battery of antibodies (CDX2, TTF1, CK7 and CK20) yielded negative results, it was not possible to identify the original tissue of the neuroendocrine component.

The final pathological diagnosis was atypical carcinoid tumor in a metastatic mature cystic teratoma. Surgical margins were tumor free, and postoperative recovery was good, with no complications.

Two histogenetic hypotheses have been put forward to account for this association. The first is that cisplatin therapy selectively excludes immature components, whilst chemotherapy-resistant

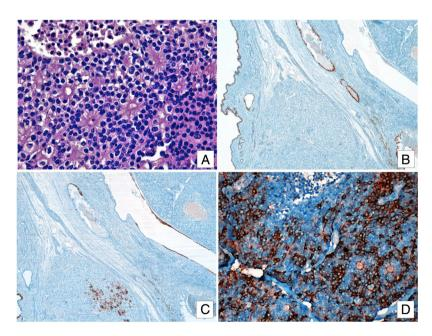

Figure 1. (A) Solid islets and cell clusters separated by a fibrous stroma. Cells display eosinophilic cytoplasm, rounded nuclei and fine granular chromatin. Metastatic lesion: Mature glandular tissue staining positive for CDX2 (B) and CK7 (C). (D) Tumor cells staining positive for chromogranin-A.

mature components survive and in some cases grow. The second is that chemotherapy induces the transformation of immature malignant teratoma into mature teratoma, a phenomenon first reported by DiSaia et al. in ovarian GCTs, and termed chemotherapeutic retroconversion.³

Somatic-type malignancy occurs in 3–6% of GCTs, almost always in postpubertal patients (aged 15–68).^{1,2,4} Although most affected patients have teratomatous GCTs, ^{1,2,5} somatic-type malignancy has occasionally been reported in other germ-cell tumors including yolk-sac and spermatocytic tumors.⁶ The time elapsing between GTC diagnosis and the appearance of STMs tends to vary widely, ranging from simultaneous presentation to a latency period of up to 30 years. The interval for carcinomas (108 months) is longer than for sarcomas (20 months).⁵

Reported STMs include various types of sarcoma, epithelial malignancies and hematological malignancies. Sarcomas are undoubtedly the most common type of malignancy; although rhabdomyosarcomas account for over half the STMs recorded, leiomyosarcomas, angiosarcomas and other STMs have occasionally been reported. See Carcinomas tend to be mostly to be classed as adenocarcinomas NOS6; there are very few reports of neuroendocrine tumors, particularly in testicular lesions.

Generally speaking, the prognosis for these tumors is not affected when the STM is located in the testicle; however, development of STM in metastases—as in the present case—is associated with an increased risk of mortality.⁸

The role of chemotherapy in teratomas with malignant neuroendocrine transformation has not been fully established. Complete surgical resection has traditionally been the treatment of choice when malignant transformation occurs at a single site. Metastatic or unresectable tumors will generally require multimodal management including chemotherapy in addition to loco-regional approaches. Although patients tend to respond poorly to cisplatin-based treatments, some tumors may respond to the specific chemotherapy used for the somatic counterpart.

Summarizing, in this rare case a patient with mixed germ-cell tumor of the testis and metastasis, treated with chemotherapy, seven years later developed an atypical carcinoid tumor, with a somatic-like malignant component, in a metastatic mature cystic teratoma of the lung. Comprehensive pathological examination is essential for the identification of somatic neoplasms within germ cell tumor metastases.

References

- 1. Ulbright TM, Amin MB, Balzer B, Berney DM, Epstein JI, Guo C, et al. Germ cell tumours. In: Moch H, Humphrey PA, Reuter VE, Ulbright TM, editors. WHO classification of tumours of the urinary system and male genital organs. 4th ed. Lyon: IARC Press; 2016. p. 189–226.
- 2. Colecchia M, Necchi A, Paolini B, Nicolai N, Salvioni R. Teratoma with somatic-type malignant components in germ cell tumors of the testis: a clinicopathologic analysis of 40 cases with outcome correlation. Int J Surg Pathol. 2011;19: 321–7
- DiSaia PJ, Saltz A, Kagan AR, Morrow CP. Chemotherapeutic retroconversion of immature teratoma of the ovary. Obstet Gynecol. 1977;49: 346–50.
- **4.** Ahmed T, Bosl GJ, Hajdu SI. Teratoma with malignant transformation in germ cell tumors in men. Cancer. 1985;56:860–3.
- Rice KR, Magers MJ, Beck SD, Cary KC, Einhorn LH, Ulbright TM, et al. Management of germ cell tumors with somatic type malignancy: pathological features, prognostic factors and survival outcomes. J Urol. 2014;192: 1403–9.
- Magers MJ, Kao CS, Cole CD, Rice KR, Foster RS, Einhorn LH, et al. "Somatic-type" malignancies arising from testicular germ cell tumors: a clinicopathologic study of 124 cases with emphasis on glandular tumors supporting frequent yolk sac tumor origin. Am J Surg Pathol. 2014;38:1396–409.
- Lee SY, Jo YM, Lee J, Cha SI, Park TI, Kim CH. Neuroendocrine carcinoma arising in a mediastinal teratoma with pulmonary metastasis: a case report and the chemotherapy response. Intern Med. 2015;54: 1277–80.
- 8. Guo CC, Punar M, Contreras AL, Tu SM, Pisters L, Tamboli P, et al. Testicular germ cell tumors with sarcomatous components: an analysis of 33 cases. Am J Surg Pathol. 2009;33:1173–8.
- Malagón HD, Valdez AM, Moran CA, Suster S. Germ cell tumors with sarcomatous components: a clinicopathologic and immunohistochemical study of 46 cases. Am J Surg Pathol. 2007;31:1356–62.
- Donadio AC, Motzer RJ, Bajorin DF, Kantoff PW, Sheinfeld J, Houldsworth J, et al. Chemotherapy for teratoma with malignant transformation. J Clin Oncol. 2003;21:4285–91.

Ana Vallejo-Benítez ^{a,*}, Enrique Rodríguez-Zarco ^a, Sofia Pereira-Gallardo ^a, Laura Macías-García ^b

^a Hospital Universitario Virgen Macarena, Seville, Spain

^b Department of Cytology and Histology Normal and Pathological, University of Seville. Seville. Spain

* Corresponding author.

E-mail address: anvaben@hotmail.com (A. Vallejo-Benítez).

https://doi.org/10.1016/j.arbres.2018.03.004 0300-2896/ Published by Elsevier España, S.L.U. on behalf of SEPAR.

A Rare Case of Incidental Tracheal Lipoma



Caso excepcional de un hallazgo casual de lipoma traqueal

Dear Editor,

Primary tracheal tumours are uncommon, with an incidence of 0.2/100 000 population. In adults, only 10%–20% of tracheal tumours are benign, including chondroma, papilloma, fibroma, haemangioma. Tracheal lipoma is extremely rare and only few cases have been reported in the literature. This tumour typically presents with non-specific symptoms and signs as dry cough and wheezing and infrequently with respiratory failure. Its resection is required and it can be achieved by both endoscopically and open surgery.

Here we report the case of an incidental tracheal lipoma successfully treated by rigid tracheobronchoscopy.

A 79-year-old male, former smoker with a history of arterial hypertension, right Meckel's cave meningioma and previous retroperitoneal non-Hodgkin's lymphoma, was admitted to our

Thoracic Surgery Unit to evaluate a broad-based polypoid tracheal lesion incidentally discovered during the endoscopic CO₂ laser cordectomy performed for an in situ squamous cell carcinoma of the left true vocal cord. The patient reported no cough, dyspnoea, wheezing, stridor or haemoptysis. The physical examination was unremarkable. Chest X-ray was normal. Computed tomography (CT) scan showed an intratracheal polypoid growth arising from the anterolateral tracheal wall. Flexible tracheobronchoscopy confirmed the presence of a broad-based polypoid lesion growing from the anterior tracheal wall, in correspondence of the IV-V tracheal rings. The tumour was about 7 mm in diameter with a smooth and yellowish surface. It obstructed about 50% of the tracheal lumen (Fig. 1A). The uneventful endoscopic biopsy revealed chronic tracheitis with squamous hyperplasia and mild dysplasia. Despite the benign histological finding and the patient's asymptomatic status, we decided to remove the lesion because of the recent history of glottis carcinoma. The patient underwent tumour excision with diode laser by rigid tracheobronchoscopy. Complete clearance of the airways was obtained. The postoperative course was unremarkable. Histopathological examination revealed