Bronchial Nodules Produced by *Strongyloides stercoralis* as the Cause of Bronchial Obstruction

M.D. Ochoa, P. Ramírez-Mendoza, G. Ochoa, M.H. Vargas, A. Alba-Cruz, and F.G. Rico-Méndez

^aDepartamento de Neumología, Hospital General Gaudencio González Garza, Centro Médico Nacional La Raza, Instituto Mexicano del Seguro Social, México DF, Mexico.

^bDepartamento de Patología, Hospital de Pediatría, Centro Médico Nacional Siglo XXI,

Instituto Mexicano del Seguro Social, México DF, Mexico.

Infection by *Strongyloides stercoralis* can cause asthmalike symptoms through mechanisms that have not yet been clarified. A 55-year-old male farm worker with a 2-year history of illness diagnosed as asthma and treated unsuccessfully with bronchodilators and corticosteroids was referred to our hospital with severe dyspnea. The initial chest radiograph showed mild air trapping, and pulmonary function tests detected airway obstruction that did not respond to salbutamol. Bronchoscopy revealed multiple nodules protruding into the airway lumen. *S. stercoralis* larvae were detected in bronchoalveolar lavage fluid and stool samples. Although treatment with albendazole was initiated, the patient's condition worsened over the next 3 days, hemoptysis presented, and the process ended in death. Autopsy demonstrated *Strongyloides* larvae in the bronchial nodules.

Infection by *S. stercoralis* should be considered in the differential diagnosis of asthmatic-like symptoms refractory to treatment. In such cases nodules may be responsible for obstruction.

Key words: Strongyloides stercoralis. *Strongyloidiasis*. *Asthma. Bronchial obstruction*.

Nódulos bronquiales producidos por *Strongyloides stercoralis* como causa de obstrucción bronquial

La infección por Strongyloides stercoralis puede ocasionar síntomas parecidos al asma, pero su mecanismo de producción no se ha esclarecido. Un campesino de 55 años de edad, con enfermedad de dos años de evolución diagnosticada como asma y tratada sin éxito con broncodilatadores y corticoides, fue enviado a nuestro hospital por disnea grave. La radiografía inicial de tórax mostró leve atrapamiento aéreo y las pruebas de función pulmonar detectaron obstrucción de las vías aéreas que no mejoró con salbutamol. La broncoscopia reveló múltiples nódulos que se proyectaban hacia la luz de las vías aéreas. En el lavado broncoalveolar v en las heces se identificaron larvas de S. stercoralis. Se inició tratamiento con albendazol, pero en los siguientes tres días el estado de salud del paciente empeoró, presentó hemoptisis y, finalmente, falleció. La autopsia demostró larvas de Strongyloides dentro de los nódulos bronquiales.

La infección por *S. stercoralis* debe considerarse en el diagnóstico diferencial de síntomas asmatiformes refractarios al tratamiento, y en estos casos la producción de nódulos podría ser el mecanismo de obstrucción.

Palabras clave: Strongyloides stercoralis. *Estrongiloidosis. Asma. Obstrucción bronquial.*

Introduction

Infection by *Strongyloides stercoralis* occurs when filarial larvae penetrate the skin and are carried to the lungs through the bloodstream. After burrowing into the alveoli, the larvae migrate through the airways where they

Correspondence: Dr. M.H. Vargas. Unidad de Investigación Médica en Epidemiología Clínica. Hospital de Pediatría. Centro Médico Nacional Siglo XXI. Instituto Mexicano del Seguro Social. Avda. Cuauhtémoc, 330. 06720 México DF. México. E-mail: mhvargasb@yahoo.com.mx

Manuscript received March 17, 2003. Accepted for publication May 6, 2003.

are coughed up and swallowed, eventually maturing in the walls of the small intestine. Unlike other nematodes, *S stercoralis* are capable of autoinfection of the host.

During the migratory cycle, pulmonary infestation may cause abscess, hemorrhaging, acute respiratory distress syndrome, pleural effusion, or asthma-like symptoms. When asthma-like symptoms present, the patient is likely to be classified as asthmatic and receive inhaled or systemic corticosteroids. Steroid use, as well as immunocompromised status, may lead to the uncontrolled spread of *S stercoralis* to other organs or to unusually large numbers of them in the organs that are usually involved in the parasite's life cycle (hyperinfection). Such conditions may lead to death.

^eUnidad de Investigación Médica en Epidemiología Clínica, Hospital de Pediatría,

Centro Médico Nacional Siglo XXI, Instituto Mexicano del Seguro Social, México DF, Mexico.

^dInstituto Nacional de Enfermedades Respiratorias, México DF, Mexico.

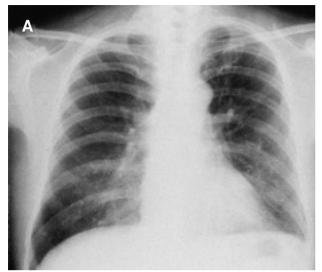

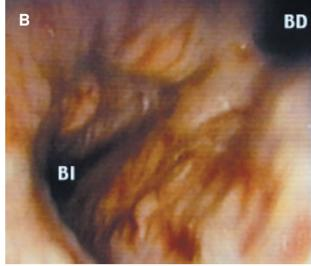

Figure 1. Radiographic and bronchoscopic images of the patient. A: initial chest x-ray where slight air trapping was observed, especially in the right lung. B: image observed when the fiberoptic bronchoscope was in the main carina. The main right bronchus can be observed at the top right of the image. Main findings were yellowish mucous, engorged vascular bed, widening of the carina and multiple nodules protruding into the airway lumen and partially obstructing the opening to the left bronchus.

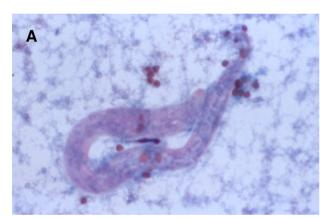

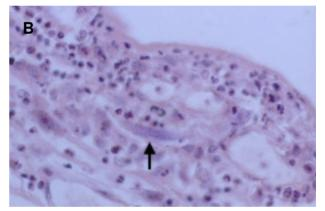

Figure 2. Strongyloides stercoralis larvae. A: larva observed in the bronchial brushing (hematoxylin-eosin ×400). B: larva (arrow) found in a lymphatic vessel of the bronchial submucosa. The cellular infiltrates are composed primarily of mononuclear cells (hematoxylin-eosin×150).

Although asthma-like symptoms caused by *S* stercoralis are well described in the literature, their mechanism has not yet been elucidated. The purpose of this study is to report an additional possible obstructive mechanism that causes asthma-like symptoms: the presence of multiple nodules protruding into the lumen of the airways due to massive invasion by *S* stercoralis larvae.

Clinical Observation

A 55-year-old male farm worker with a 2-year history of illness characterized by cough, dyspnea, and wheezing was treated in our hospital. He had been diagnosed with asthma and received bronchodilators and oral corticosteroids (30 mg/day for the last 5 months). In spite of treatment, his symptoms persisted, and he was referred to our hospital for severe dyspnea. Physical examination showed blood pressure of 110/70 mm Hg, respiratory rate at 24 breaths/min, and wheezing. Chest x-rays revealed air trapping mainly in the

right side (Figure 1A). Arterial blood gases were within normal range for the altitude of Mexico City, with pH of 7.42, arterial carbon dioxide pressure of 31 mm Hg, and arterial oxygen pressure of 66 mm Hg. Pulmonary function testing demonstrated moderate obstruction: forced vital capacity (FVC) was 4.7 L (95% of the predicted value), forced expiratory volume in the first second (FEV₁) was 2.2 L (62%), the ratio of FEV₁/FVC was 45.7%, forced expiratory flow between 25% and 75% of vital capacity was 1.4 L (58%); the bronchodilator test was negative.

During the first 5 days after admission, the patient was treated as having severe asthma, with intravenous methylprednisolone (125 mg/12 h), intravenous aminophylline (0.7 mg/kg/h), salbutamol, and also ceftazidime (1 g/12 h) due to suspicion of bacterial bronchitis. The patient did not respond to treatment; on the contrary, 3 to 4 days after admission, he presented with pain and diffused abdominal distention, nausea, and vomiting.

Bronchoscopy was performed because pulmonary function tests demonstrated an irreversible obstruction pattern. Yellowish, friable mucous with engorgement of the vascular bed was observed along with irregular contours due to

OCHOA MD, ET AL. BRONCHIAL NODULES PRODUCED BY STRONGYLOIDES STERCORALIS AS THE CAUSE OF BRONCHIAL OBSTRUCTION

multiple irregular nodules of varying size (Figure 1B). *S stercoralis* larvae were identified in the bronchoalveolar lavage (Figure 2A). This same nematode was also identified in stool samples. Treatment with albendazole at 400 mg/day was, therefore, started.

Three days later, the patient presented with hypotension (90/50 mm Hg), tachypnea (36 breaths/min), heart rate of 80 beats/min, increased dyspnea, and mild hemoptysis and was transferred to the intensive care unit, where he rapidly deteriorated. Hemoptysis increased and mechanical ventilation was started when confusion, hypercapnia, and hypoxemia developed. Six hours later, the patient died.

Necropsy showed pleural adhesion in both lungs, bilateral hemothorax (approximately 300 mL in each side), an abundance of blood clots in the trachea and bronchi. The lung parenchyma was consolidated, reddish with signs of recent pulmonary hemorrhaging, and hyaline membrane formation. *S stercoralis* larvae were found in the mucosal and submucosal layers of the main bronchi with infiltrates composed primarily of mononuclear cells, but no eosinophils, around the larvae (Figure 2B). Some larvae were observed in the lumen and blood vessel walls with no tissular reaction. The larvae were also found in the duodenum and jejunum, in crypts and lamina propria. Examination of the liver showed centrilobular necrosis as well as other signs of shock. No abnormalities in other organs were noted.

Discussion

It has been well documented that *S stercoralis* are capable of producing asthma-like symptoms, yet little research about the mechanism has been carried out, and what we do know remains speculative. Infection due to *S stercoralis* may cause severe exacerbation of asthmatic symptoms in subjects suffering from asthma,^{2,4-6} and it has been suggested that the cause of such a change in status is increased bronchial inflammation,⁵ local invasion of the larvae,² the exacerbation of the allergic process,² or an increased load of T-helper-2 cytokines.⁶ Other studies describe relatively sudden onset of asthma-like symptoms in previously healthy people,¹⁻³ but mechanisms have not been clearly established.

In this article we describe another mechanism which may explain the asthma-like symptoms. This mechanism consists of protruding, swollen nodules caused by *S*

stercoralis larval invasion in airway submucosa. In our case, nodules were observed by fiberoptic bronchoscopy, thus, fully explaining the obstruction pattern resistant to salbutamol observed in the respiratory function tests. Migration to the bronchial submucosa indicates that hyperinfection had begun, probably due to the prolonged use of corticosteroids. The route the larvae took was most likely direct penetration into the bronchial tubes.

In at least 2 reported cases, bronchoscopy was performed, and in both cases mucosal inflammation without nodules was observed.^{7,8} Therefore, it is likely that the development of nodules explains only some cases with refractory symptoms similar to asthma. However, this possibility should always be considered, especially wherever this parasite is endemic.

We conclude that infection by *S stercoralis* should be taken into account in the differential diagnosis of asthma-like symptoms and, at least in some cases, the production of nodules in the airways may be the cause of the obstruction.

REFERENCES

- 1. Dunlap NE, Shin MS, Polt SS, Ho KJ. Strongyloidiasis manifested as asthma. South Med J 1984;77:77-8.
- Sen P, Gil C, Estrellas B, Middleton JR. Corticosteroid-induced asthma: a manifestation of limited hyperinfection syndrome due to Strongyloides stercoralis. South Med J 1995;88:923-7.
- Nwokolo C, Imohiosen EA. Strongyloidiasis of the respiratory tract presenting as "asthma." BMJ 1973;2:153-4.
 Higenbottam TW, Heard BE. Opportunistic pulmonary
- Higenbottam TW, Heard BE. Opportunistic pulmonary strongyloidiasis complicating asthma treated with steroids. Thorax 1976;31:226-33.
- Cremades-Romero MJ, Pellicer-Ciscar C, Menéndez-Villanueva R, Ricart Olmos C, Pastor-Guzmán A, Estelles-Piera F, et al. Infección por Strongyloides stercoralis en pacientes con patología bronquial obstructiva. Arch Bronconeumol 1997;33:384-8.
- Robinson J, Ahmed Z, Siddiqui A, Roy T, Berk S, Smith JK, et al. A patient with persistent wheezing, sinusitis, elevated IgE, and eosinophilia. Ann Allergy Asthma Immunol 1999;82:144-9.
- Bruno P, McAllister K, Matthews JI. Pulmonary strongyloidiasis. South Med J 1982;75:363-5.
- Daya U, Jain M, Corbridge T. Pulmonary hyperinfection syndrome with Strongyloides stercoralis. Chest 1999;116:425S.