

Case Report

ARCHIVOS DE BRONCONEUMOLOGIA



www.archbronconeumol.org

Pulmonary Arterial Hypertension in a Patient With Hereditary Hemorrhagic Telangiectasia[☆]

Alejandro Raimondi,^a Isabel Blanco,^{a,*} Xavier Pomares,^b Joan Albert Barberà^{a, c}

^a Servei de Pneumologia, Hospital Clínic-Institut d'Investigacions Biomèdiques August Pi i Sunyer (IDIBAPS), Universitat de Barcelona, Barcelona, Spain ^b Servei de Pneumologia, Corporació Parc Taulí, Sabadell, Barcelona, Spain

^c Centro de Investigaciones Biomédicas en Red de Enfermedades Respiratorias (CIBERES), Spain

ARTICLE INFO

Article history: Received 17 April 2012 Accepted 20 April 2012 Available online 14 February 2013

Keywords:

Pulmonary hypertension Arteriovenous malformations Bosentan Activin receptor-like kinase 1 Morphogenetic protein receptor II gene Genetic alterations Rendu-Osler-Weber syndrome

Palabras clave: Hipertensión pulmonar Malformaciones vasculares Bosentán Activin receptor-like kinase 1 Gen Bone Morphogenetic protein receptor II Alteraciones genéticas Síndrome de Rendu-Osler-Weber

ABSTRACT

Hereditary hemorrhagic telangiectasia (HHT) is an autosomal dominant disorder characterized by the triad of epistaxis, telangiectasia and vascular malformations. Pulmonary vascular complications associated with this disease include pulmonary arteriovenous malformations (AVM) and, less frequently, pulmonary hypertension (PH).

We report the case of a patient who presented multiple pulmonary AVM and PH probably due to HHT. Embolization was carried out on one of the AVM and the patient received specific pulmonary arterial hypertension treatment with an endothelin receptor antagonist. We also described the patient's functional and hemodynamic improvement after almost 3 years of follow-up.

© 2012 SEPAR. Published by Elsevier España, S.L. All rights reserved.

Hipertensión arterial pulmonar en un paciente con telangiectasia hemorrágica hereditaria

RESUMEN

La telangiectasia hemorrágica hereditaria (THH) es una enfermedad autosómica dominante caracterizada por la tríada de epistaxis, telangiectasias y malformaciones vasculares. Las complicaciones vasculares pulmonares asociadas a esta enfermedad incluyen malformaciones arteriovenosas (MAV) pulmonares y, de forma menos frecuente, hipertensión pulmonar (HP).

El presente caso clínico hace referencia a un paciente con múltiples MAV pulmonares e HP en el contexto de posible THH. Se procedió a embolización de una MAV y se inició tratamiento específico de hipertensión arterial pulmonar con un antagonista de receptores de endotelina. A continuación se describe su mejoría funcional y hemodinámica tras 3 años de seguimiento.

© 2012 SEPAR. Publicado por Elsevier España, S.L. Todos los derechos reservados.

Introduction

Hereditary hemorrhagic telangiectasia (HHT), or Rendu-Osler-Weber syndrome, is an autosomal dominant disorder with variable penetrance that is characterized by the presence of epistaxis, telangiectasias and vascular malformations in the pulmonary,

Corresponding author.

E-mail address: iblanco2@clinic.ub.es (I. Blanco).

1579-2129/\$ - see front matter © 2012 SEPAR. Published by Elsevier España, S.L. All rights reserved.

gastrointestinal, hepatic and cerebral regions.¹ It is a rare disease, with an estimated prevalence of 1:5000 to 1:10 000 cases, and has regional variability.²

The presence of vascular pulmonary manifestations is significant. Pulmonary arteriovenous malformations (AVM) can be found in up to 45% of patients with HHT.³ Pulmonary hypertension (PH) is a less frequent complication and can be one of two types: PH associated with hepatic or pulmonary vascular malformations, generally in the context of hyperkinetic states (and frequently associated with episodes of heart failure); and, less frequently, pre-capillary PH as a form of pulmonary arterial hypertension (PAH). Pulmonary hemodynamic studies are the diagnostic tool for differentiating between these two situations.

 $^{^{}m tr}$ Please cite this article as: Raimondi A, et al. Hipertensión arterial pulmonar en un paciente con telangiectasia hemorrágica hereditaria. Arch Bronconeumol. 2013:49:119-21.

The following is the case report of a patient with HHT and PH.

Case Report

The patient is a 58-year-old male, ex-smoker (with an accumulated use of 20 pack-years) and ex-moderate drinker, with a personal history of systemic arterial hypertension, duodenal lymphangiectasia, repeated epistaxis and enolic hepatic cirrhosis (Child A – MELD 13) with an episode of upper digestive tract hemorrhage from esophageal varices. He has 2 daughters, one of whom had repetitive episodes of epistaxis.

He was admitted to our hospital due to symptoms of respiratory infection and acute respiratory failure with an O_2 saturation of 77% (FIO₂ 0.21). Chest radiography revealed an infiltrate in the right base that was interpreted as probable communityacquired pneumonia, and antibiotic treatment was initiated with fluoroquinolones (levofloxacin). Given the persistence of severe refractory hypoxemia, Doppler echocardiography with contrast was used, which showed the passage of bubbles from the right cavities to the left after the fifth beat and signs of PH, with an estimated systolic pulmonary artery pressure of 81 mmHg. Chest computed tomography showed multiple arteriovenous fistulas, the largest being 3 cm in the right lower lobe, and radiological signs of PH.

Ventilation–perfusion scintigraphy with macroaggregated albumin marked with technetium reported homogenous uptake in the lung parenchyma and extrapulmonary uptake of the radiotracer in both renal silhouettes, stomach, salivary glands and brain, suggestive of systemic short circuit. Right cardiac catheterism confirmed the presence of PH with a mean pulmonary arterial pressure (PAPm) of 42 mmHg, slightly reduced cardiac output (CO) (4.53 l/min) and increased pulmonary vascular resistance (PVR) (600 din s cm⁻⁵). Central venous pressure (CVP) and pulmonary arterial occlusion pressure (PAOP) were normal (with values of 0 and 1 mmHg, respectively). The pulmonary shunt equation using baseline arterial blood gases and with oxygen at 100% showed a Q_S/Q_T of 28% (Table 1). Pulmonary angiography confirmed the presence of an AVM of 35 mm in the right lower lobe; during the procedure, it was embolized with the insertion of an Amplatzer

Table 1

Characteristics of the Gas Exchange, Pulmonary Hemodynamics and 6-min Walk Test.

	Baseline	Post-embolization	6 Months	2 Years
Gas exchange				
SatO ₂ , %	82	95	94	94
PaO ₂ , mmHg	46	70	64	68
PvO ₂ , mmHg			36	
Qs/Q _T , %	28	14	14	12
Hemodynamics				
PAP S/D/M, mmHg	56/24/35	63/23/38	50/20/31	
CO, l/min	4.53	4.77	6.03	
HR, l/min/kg	2.62	2.76	3.18	
PAOP, mmHg	1	0	4	
CVP, mmHg	0	0	0.5	
PVR, din s cm ⁻⁵	600	603	351	
6MWT (FIO ₂ 0.21)				
Distance walked, m	260		497	465
% reference value	51		97	91
Initial SatO ₂ , %	85		90	94
Final SatO ₂ , %	81		90	91

SatO₂, oxygen saturation measured by pulse-oximetry; PaO₂, arterial oxygen partial pressure; PvO₂, partial pressure of oxygen in mixed venous blood; Q_S/Q_T , pulmonary short circuit; PAP S/D/M, pulmonary arterial pressure, systolic/diastolic/mean; CO, cardiac output; HR, heart rate; PAOP, pulmonary artery occlusion pressure; CVP, central venous pressure; PVR, pulmonary vascular resistance; 6MWT, 6-min walk test; FIO₂, inspired oxygen fraction.

intravascular device, which was done without any complications. Imaging tests showed that the device was correctly inserted (Fig. 1). After the closure of the AVM, the pulmonary hemodynamics study demonstrated a decrease in CO (3.90 l/min) and transitory increase of RVP ($778 \text{ din s cm}^{-5}$), which returned to baseline values after 8 h. The pulmonary vascular reactivity test with nitric oxide (NO) inhaled at 40 ppm was not significant. With the diagnosis of precapillary PH, treatment was initiated with endothelin receptor antagonist (bosentan at an initial dosage of 62.5 mg/12 h, and after 28 days at 125 mg/12 h).

The patient evolved favorably, showing improved arterial oxygenation and reduced pulmonary shunt (Q_S/Q_T).

With the reported family history, and given the fact that HHT is hereditary in nature, a genetic study was done. BMPR2 gene sequencing was normal, and complete sequencing of the ACVRL1 (activin A receptor type II-like 1 [ALK1]) gene detected nucleotide variation c.355+ C>T (rs2071218), which has been described in the bibliography as a single nucleotide polymorphism (SNP) with no clinical association with Rendu–Osler–Weber syndrome. However, although the patient is not a carrier of any nucleotide changes that could be considered pathogenic mutations associated with the Rendu–Osler–Weber syndrome, not only in the entire codifying region of the ACVRL1 gene, but also in the adjacent intronic regions, the absence of mutations in the regions of the ACVRL1 gene analyzed cannot confirm or rule out the diagnosis of HHT.

Six months after the closure of the AVM and the start of specific PAH treatment, catheterization of the right cavities showed significant improvement in pulmonary hemodynamics (Table 1). During the 6-min walk test (6MWT), the patient walked 497 m, which was 97% of the predicted distance walked without presenting dyspnea or desaturation.

The patient has been followed-up in the pulmonology unit for the last 3 years. He currently presents stable gas exchange (mild hypoxemia, arterial oxygen partial pressure of 68 mmHg and carbon monoxide partial pressure of 35 mmHg, pH 7.43) and functional class I, without any limitations in exercise capacity.

Discussion

The presence of PH in patients with HHT requires complex studies to determine which type of PH is present (isolated as PAH or secondary to hyperkinetic heart syndrome). Our patient presented PH, which is clinically and histologically indistinguishable from idiopathic PAH. The pulmonary hemodynamic study showed, in addition to increased PAPm, elevated PVR and PAOP <15 mmHg, ruling out the presence of hyperdynamic and/or hyper-kinetic PH.

The current classification of PAH (Dana Point, 2008) includes the subgroup of hereditary PAH that encompasses patients with idiopathic PAH with germline mutations and cases of family PAH with or without identified mutations.⁴ The majority of hereditary PAH cases are caused by mutations in the bone morphogenetic protein receptor type II (BMPR-II),⁵ a member of the superfamily of the TGF-β receptor. In PAH associated with HHT, no BMPR-II mutations were found, although they were found in other genes that code for components of the TGF- β receptor, like activin receptor-like kinase 1 (ALK-1) and endoglin (ENG),^{6,7} located in the 12q11-q14 and 9q34.1 chromosomal regions, respectively. In our patient, we detected no BMPR-II mutations, but this does not rule them out because we cannot exclude possible mutations in other regions, deletions or genetic disorders that were not studied. The singlenucleotide polymorphism (SNP) found in the ALK1 gene has not been previously associated with HHT or PH.

The simultaneous finding of PAH and pulmonary AVM is uncommon and merits special attention, since it has been reported that

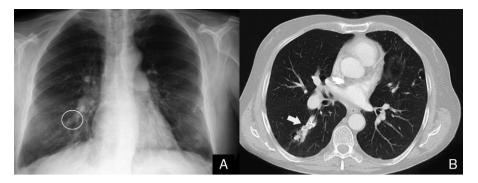

Fig. 1. (A) Chest radiograph after the closure of the pulmonary arteriovenous malformation (AVM) showing the Amplatzer intravascular device (circled in white); (B) chest computed tomography with intravenous contrast demonstrating pulmonary AVM occluded by the Amplatzer intravascular device (white arrow).

embolization of AVM can cause an increase in the postload on the right ventricle and trigger acute right cardiac failure.⁸ There is little evidence about the hemodynamic changes that are expected post-embolization. Shovlin et al.,⁹ in a study of 143 patients with pulmonary AVM who were embolized, did not document increased pulmonary pressures, although they excluded patients with previous PH. In our case, after embolization we observed a transitory increase in PAPm and PVR, with a slight decrease in CO, without major consequences.

The experience of medical treatment of PAH in HHT is limited to sporadic reports of clinical cases because there are no randomized clinical studies, and given the infrequency of this pathology it is unlikely that they could be developed. Medications approved for the treatment of idiopathic PAH have been used with satisfactory results.^{10,11} Our patient showed improved functional capacity (as seen in the 6MWT) and pulmonary hemodynamics after treatment was initiated with bosentan.

In conclusion, the hemodynamic characterization of PH in HHT is fundamental for understanding its physiopathology and for determining treatment. Clinical case reports of this rare pathology that evaluate hemodynamic changes, symptoms, functional capacity and response to treatment are useful given the current lack of major scientific evidence.

Conflict of Interests

None of the authors have any conflicts of interest regarding the content of this case report.

References

- Shovlin CL, Guttmacher AE, Buscarini E, Faughnan ME, Hyland RH, Westermann CJ, et al. Diagnostic criteria for hereditary hemorrhagic telangiectasia (Rendu–Osler–Weber syndrome). Am J Med Genet. 2000;91:66–7.
- Cottin V, Dupuis-Girod S, Lesca G, Cordier JF. Pulmonary vascular manifestations of hereditary hemorrhagic telangiectasia (Rendu–Osler disease). Respiration. 2007;74:361–78.
- 3. Faughnan ME, Granton JT, Young LH. The pulmonary vascular complications of hereditary haemorrhagic telangiectasia. Eur Respir J. 2009;33:1186–94.
- Simonneau G, Robbins IM, Beghetti M, Channick RN, Delcroix M, Denton CP, et al. Updated clinical classification of pulmonary hypertension. J Am Coll Cardiol. 2009;54 Suppl. 1:S43–54.
- Cogan JD, Pauciulo MW, Batchman AP, Prince MA, Robbins IM, Hedges LK, et al. High frequency of BMPR2 exonic deletions/duplications in familial pulmonary arterial hypertension. Am J Respir Crit Care Med. 2006;174:590–8.
- Harrison RE, Flanagan JA, Sankelo M, Abdalla SA, Rowell J, Machado RD, et al. Molecular and functional analysis identifies ALK-1 as the predominant cause of pulmonary hypertension related to hereditary haemorrhagic telangiectasia. J Med Genet. 2003;40:865–71.
- Mache CJ, Gamillscheg A, Popper HH, Haworth SG. Early-life pulmonary arterial hypertension with subsequent development of diffuse pulmonary arteriovenous malformations in hereditary haemorrhagic telangiectasia type 1. Thorax. 2008;63:85–6.
- Haitjema T, ten Berg JM, Overtoom TT, Ernst JM, Westermann CJ. Unusual complications after embolization of a pulmonary arteriovenous malformation. Chest. 1996;109:1401–4.
- Shovlin CL, Tighe HC, Davies RJ, Gibbs JS, Jackson JE. Embolisation of pulmonary arteriovenous malformations: no consistent effect on pulmonary artery pressure. Eur Respir J. 2008;32:162–9.
- Bonderman D, Nowotny R, Skoro-Sajer N, Adlbrecht C, Lang IM. Bosentan therapy for pulmonary arterial hypertension associated with hereditary haemorrhagic telangiectasia. Eur J Clin Invest. 2006;36 Suppl. 3:71–2.
- Minai OA, Rigelsky C, Eng C, Arroliga AC, Stoller JK. Long-term outcome in a patient with pulmonary hypertension and hereditary hemorrhagic telangiectasia. Chest. 2007;131:984–7.