

ARCHIVOS DE BRONCONEUMOLOGIA



www.archbronconeumol.org

Case Report

Starling-Induced Hypersensitivity Pneumonitis: Minimal but Persistent Antigen Exposure

Luis Borderías, a Ferran Morell, b,d,* Jesús Vera, c Helena Briz, a Xavier Muñoz, b,d and María Jesús Cruz b,d

^aServicio de Neumología, Hospital San Jorge, Huesca, Spain

^bServicio de Neumología, Hospital Universitario Vall d'Hebron, Barcelona, Spain

^cServicio de Anatomía Patológica, Hospital San Jorge, Huesca, Spain

^dCIBER de Enfermedades Respiratorias (CIBERES), Madrid, Spain

ARTICLE INFO

Article history: Received September 22, 2009 Accepted October 10, 2009

Keywords: Hypersensitivity pneumonitis Extrinsic allergic alveolitis Bird fancier's disease Starlings Occupational disease Environmental disease

Palabras clave: Neumonitis por hipersensibilidad Alveolitis alérgica extrínseca Pulmón del cuidador de aves Estorninos Enfermedad ocupacional Enfermedad ambiental

ABSTRACT

A 51-year old woman developed hypersensitivity pneumonitis (HP) after inhaling the excrement of starlings that populated a park adjacent to her home.

The clinical symptoms consisted of a nonproductive cough and grade II dyspnoea and radiological interstitial micronodular involvement. The respiratory function tests showed a restrictive pattern with desaturation on effort and a biopsy using videothorascopy was highly suggestive of HP. After a detailed study of the clinical history the patient mentioned an increase in cough when she crossed a park near her home, where a high population of starlings lived in its trees. Specific antigen extracts were prepared and skin tests were performed, precipitins measured, and bronchial provocation tests specific to this antigen were all positive.

This observation identified a species of bird capable of causing the disease and shows a lung disease secondary to the exposure of a not very large but persistent antigen load..

© 2009 SEPAR. Published by Elsevier España, S.L. All rights reserved.

Neumonitis por hipersensibilidad crónica por estorninos. Exposición antigénica no masiva pero persistente

RESUMEN

Mujer de 51 años que desarrolló neumonitis por hipersensibilidad (NH) tras la inhalación de excrementos de estorninos que poblaban un parque adyacente a su residencia.

La clínica consistía en tos no productiva y disnea grado II con afectación radiológica intersticial micronodulillar. Las pruebas de función pulmonar mostraron un patrón restrictivo con desaturación al esfuerzo y una biopsia mediante videotoracoscopia fue altamente indicativa de NH. Tras una posterior historia clínica más minuciosa, la paciente refería incremento de tos cuando atravesaba un parque próximo a su domicilio, en donde una importante población de estorninos poblaba sus árboles. Se elaboraron extractos de antígenos específicos y se realizaron pruebas cutáneas, determinación de precipitinas y pruebas de provocación bronquial específicas a este antígeno y que fueron todas positivas.

Esta observación identifica una especie de aves capaz de producir la enfermedad y refiere una afección pulmonar secundaria a la exposición de una carga antigénica no masiva pero persistente.

© 2009 SEPAR. Publicado por Elsevier España, S.L. Todos los derechos reservados.

Introduction

Bird fancier's lung is a disease which is a subset of a condition known as hypersensitivity pneumonitis (HP) or extrinsic allergic alveolitis.¹⁻³ It is triggered in susceptible individuals by inhalation of

*Corresponding author. *E-mail address:* fmorell@vhebron.net (F. Morell). avian antigens, which can be found in the serum, feathers, droppings or secretions of birds. These particles, mainly after activating macrophages and T lymphocytes, lead to a type III inflammatory response by immune complexes, while type I and IV responses can also coexist. The end result is a lymphohistiocytal inflammatory reaction or a response from monocytes and macrophages in the peripheral airways and the surrounding interstitium.⁴ Classically, the clinical presentation is divided into 3 forms: acute, subacute and

0300-2896/\$ - see front matter © 2009 SEPAR. Published by Elsevier España, S.L. All rights reserved.

chronic, depending on the intensity and frequency of exposure to the causative agent.

Generally speaking, persons with this condition have usually come into contact with birds in their work or leisure time. Less frequently, it is a result of inhalation of feathers from the inside of quilts, cushions or other objects.² It is important to diagnose the disease in its early stages as it can lead to fibrosis⁵ or chronic obstructive disease⁶ and even severe chronic respiratory failure.

The importance of this case lies in the realisation that the disease can be caught outside the home or occupation and after persistent, but not mass, antigen load. Indeed, the etiology was the inhalation of starling droppings in a public park near her house in the city centre. This exposure, so common in cities, has to our knowledge not been described until now as a cause of NH.

Clinical Observation

A 51-year old female nursing director, without any known toxic habits, and with a history of allergy to iodinated contrast and positive Mantoux from 10 years earlier. The patient consulted due to the progressive development over 6 months of watery rhinorrhea, a nonproductive cough, grade II dyspnoea and fatigue. The patient was visited due to an increase in dyspnoea. She was afebrile, with blood pressure of 120/80mm Hg, a heart rate of 70ppm, a respiratory rate of 32rpm, with no respiratory noises or other pathological findings detected in the examination.

The chest radiograph showed a predominantly ground glass pattern in the lower area. A chest CT showed a micronodular pattern of centrilobular location (fig. 1).

The haemogram results were 6,300 leukocytes/dL (54% neutrophils, 2% eosinophils, 34% lymphocytes and 9% monocytes), ESR was 21mm/hr and the rheumatoid factor was 48IU/mL. The rest of the laboratory tests, the ACE, C-reactive protein and procalcitonin levels were normal.

Serum levels of IgG in commercial avian antigens (dove, parakeet, chicken and parrot) and fungi were below those levels considered positive. The prick test (immediate hypersensitivity skin test) carried out to a number of pneumoallergens was negative. Respiratory function tests revealed a restrictive defect with reduced DLCO, FVC of 2,730 (66%), FEV₁/FVC of 86, FEF 25%-75% of 2,870 (111%), RV of 990 (54%); TLC of 3,390 (65%), DLCO of 13.1 (54%) and KCO of 4.14 (81%), a PI max of 73 (90%) and PE max of 83 (88%). The SO₂ with a FiO₂ of 21% was 98%. The 6-minute walk test showed a desaturation after 600m (at the end of the test, the SO₂ was 88% and heart rate was 134/min).

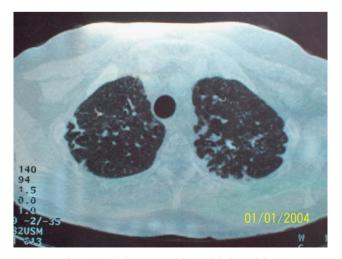

Figure 1. Reticular pattern with centrilobular nodules.

Fiberoptic bronchoscopy showed no abnormalities at macroscopic scale. The BAL cell count showed 85% macrophages, 12% lymphocytes and less than 3% neutrophils. No determination of lymphocyte subpopulations was performed due to the absence of a clearly high lymphocyte count. As no definitive diagnosis of interstitial disease was found, a videothoracoscopy was performed and biopsies showed lymphohistiocytal pneumonitis with non-necrotising granulomas, which were highly suggestive of HP (fig. 2).

Extracts were prepared from serum, feathers and starling droppings according to the protocol described.² The immediate hypersensitivity skin test to starling feathers was positive, as well as the specific IgG for starling feathers, which was $0.812UA_{450 nm}$ (normal value: $0.634UA_{450 nm}$). The specific IgG for starling droppings extract was negative ($0.370UA_{450 nm}$ [normal: $0.530 UA_{450 nm}$]). A specific bronchial provocation test was performed according to the technique described above² with a 1/10 dilution of the starling feather extract which was positive, giving a temperature increase of 0.7C after 4hr, a 16% decrease of DLCO and 12% decrease of FVC after 8hr.^{2.7}

Treatment with prednisone (30mg/24hr) was started and maintained for one month, with later gradual reduction, which improved clinical and lung function. After stopping the corticoids, the cough and dyspnoea reappeared 3 months after stopping treatment. Therefore, a maintenance dose of 10mg/day was required and a move away from the area was recommended.

Discussion

Traditionally, bird fancier's disease has been found in pigeon fanciers, but it can also affect keepers of other birds, such as doves, pheasants, parrots, parakeets, canaries, budgerigars and other exotic birds.²

Diagnosis of NH is sometimes difficult, as there may be no apparent relationship to a specific agent in the workplace or at home, despite performing a very detailed medical history. There have been several schemes with diagnostic criteria, but none has been universally accepted.⁸ Recently, a group of experts developed a diagnostic protocol based on predictor variables, which has proven useful in acute and subacute patients.⁸

The patient lived in a house with windows, adjacent to a public park populated by starlings which left a lot of droppings on the ground. She had to cross this park at least twice a day on her journey to and from work, and this walk triggered coughing without any other respiratory or systemic symptoms. NH symptoms depend on the type, intensity and duration of exposure to the antigen. A daily but non-massive, intermittent exposure in an open environment could be responsible for a subacute or chronic presentation, with no acute symptoms, as well as a restriction in lung function and moderately high BAL lymphocytosis. In this case, the CT findings and especially the VATS biopsy were diagnostic of NH. Although it was not necessary to identify the antigen for diagnosis of the disease,⁹ the absence of an etiological diagnosis favoured the persistence of exposure to an antigen and eventual progression to chronic forms of the disease. Evidence of antigenic exposure requires skin testing and precipitins for the suspected antigen.^{10,11} It should be noted that in many cases a specialist laboratory is required, as there are no strong commercial extracts for some antigens, as in this case.¹² Finally, it may be necessary to perform a specific bronchial provocation test in those cases where diagnostic doubts persist, where a definitive diagnosis in the workplace is required or if a new etiological agent appears, as described here.^{2,7}

Regarding the etiological agent, in Spain there are 2 varieties of starlings: *Sturnus unicolor* and *Sturnus vulgaris*.¹³ Their population has increased remarkably due to their high reproductive capacity, the decline of natural predators and the remains of food in fields near cities (vegetables, cereals, fruits and small insects). They have become

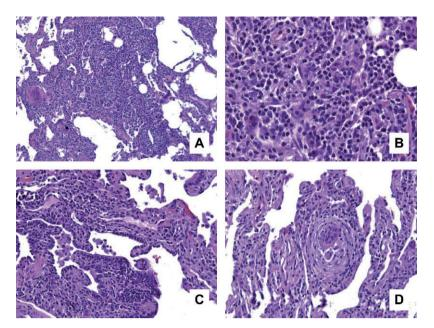

Figure 2. Histological sections of lung biopsy tissue obtained by videothoracoscopy. Lymphohistiocytal interstitial inflammation was observed in the presence of some granulomas (D).

a pest in many cities and are becoming a health hazard. At dusk, thousands of starlings come from the country in flocks and spend the night in trees or the roofs or cavities of houses. They damage rooftops and street furniture, as well as making excessive noise and producing large amounts of malodorous acidic droppings which dirty the buildings and parks where they live.

Given the significant presence of starlings in many southern European cities and the large number of people exposed to them in parks, public gardens and adjacent buildings, this type of nonmass exposure may condition NH and subsequent pulmonary fibrosis or chronic obstructive pulmonary disease of unknown etiology in susceptible people. Given the not infrequent findings of non-mass exposure in the etiology of NH, clinicians must be very careful to study the aetiology of interstitial lung diseases,¹⁴ especially those that are diagnosed as idiopathic pulmonary fibrosis, non-specific interstitial pneumonia and cryptogenic organising pneumonia, which are all forms related to previously having NH.¹⁵

References

- Patel AM, Ryu JH, Reed CE. Hypersensivity pneumonitis: Current concepts and future questions. J Allergy Clin Inmunol. 2001;108:661-70.
- Morell F, Roger A, Reyes L, Cruz MJ, Murio C, Muñoz X. Bird fancier's lung: A series of 86 patients. Medicine (Baltimore). 2008;87:110-30.
- Hanak V, Golbin JM, Ryu JH. Causes and presenting features in 85 consecutive patients with hypersensivity pneumonitis. Mayo Clinic Proc. 2007;82:812-6.

- Newman Taylor A. Extrinsic allergic alveolitis. In: Brewis RAL, Gibson GJ, Geddes DM, editors. Respiratory Medicine. Bailliere Tindall: London; 1990. p. 1104.
- Ohtani Y, Saiki S, Sum Y, Inase N, Miyake S, Costabel U, et al. Clinical features of recurrent and insidious chronic bird fancier's lung. Ann Allergy Asthma Inmunol. 2003;90:579-80.
- Bourke SJ, Carter R, Anderson K, Boyd J, King S, Douglas B, et al. Obstructive airways disease in non smoking subjects with pigeon fancier's lung. Clin Exp Allergy. 1989;9:629-32.
- Ramirez-Venegas A, Sansores RH, Pérez-Padilla R, Carrillo G, Selman M. Utility of a provocation test for diagnosis of chronic pigeon Breeder's disease. Am J Respir Crit Care Med. 1998;158:862-9.
- Schuyler M, Cormier Y. The diagnosis of hypersensivity pneumonitis. Chest. 1997;111:534-6.
- Lacasse Y, Salman M, Costabel U, Dalphin JC, Ando M, Morell F, et al. Clinical diagnosis of hypersensivity pneumonitis. Am J Respir Crit Care Med. 2003;168: 952-8.
- 10. Morell F, Curull V, Orriols R, de Gracia J. Skin test in bird breeder's disease. Thorax. 1986;41:538-41.
- Rodriguez de Castro F, Carrillo T, Castillo R, Blanco C, Diaz F, Cuevas M. Relationships between characteristics of exposure to pigeon antigens clinical manifestations and humoral immune response. Chest. 1993;103:1059-63.
- 12. Funke M, Fellrath JM. Hypersensivity pneumonitis secondary to love birds: A new cause of bird fancier's disease. Eur Respir J. 2008;32:517-21.
- Motis y Berta A. Territorialitat interspecifica de sturnus vulgaris i sturnus unicolor temm. Dues aloespecies en contacte secundari: habitat de cria, conducta agonistica i cants territorials [doctoral thesis]. Facultad de Biologia. Universidad Autónoma de Barcelona; 1994.
- Morell F, Reyes L, Domenech G, de Gracia J, Majó J, Ferrer J. Diagnósticos y procedimientos en 500 pacientes consecutivos con sospecha de enfermedad pulmonar intersticial. Arch Bronconeumol. 2008:44:185-91.
- Ohtani Y, Saiki S, Kitaichi M, Usui Y, Inase N, Costabel U, et al. Chronic bird fancier's lung: Histopathological and clinical correlation. An application of the 2002 ATS/ ERS consensus classification of the idiopathic interstitial pneumonias. Thorax. 2005;60:665-71.