

## ARCHIVOS DE BRONCONEUMOLOGIA

www.archbronconeumol.org



#### **Original Article**

# Benign Primary Cystic Lesions of Mediastinum in Adult: The Clinical Spectrum and Surgical Treatment

#### Soner Gürsoy, <sup>a,\*</sup> Ata Ozturk, <sup>a</sup> Ahmet Ucvet, <sup>a</sup> and Ahmet Emin Erbaycu<sup>b</sup>

<sup>a</sup>Department of Thoracic Surgery, Suat Seren Chest Disease and Thoracic Surgery Training Hospital, Izmir, Turkey <sup>b</sup>Department of Chest Diseases, Suat Seren Chest Disease and Thoracic Surgery Training Hospital, Izmir, Turkey

#### ARTICLE INFO

Accepted May 5, 2009

Online May 5, 2009

Mediastinal cysts

Mediastinum

Received September 17, 2008

Article history:

Keywords:

Surgery Thoracotomy

Congenital

Palabras clave:

Mediastino Cirugía

Toracotomía

Congénito

Ouistes mediastínicos

ABSTRACT

*Background and objective:* The mediastinal cysts form a group of heterogeneous and uncommon benign lesions of neoplastic, congenital, or inflammatory conditions. The forgoing controversy is how to manage them; surgical removal or observation. We reviewed our experience including some rare conditions, emphasizing the clinical spectrum and surgical treatment.

*Patientes and methods:* This is a retrospective review between 2000 and 2007 included 34 cases of primary mediastinal cystic lesions. Clinical features, imaging techniques, surgical operation, morbidity, mortality and follow-up were analyzed.

*Results*: There were 18 females (53%) and 16 males (47%), with a mean age  $\pm$  standard deviation of 45.3  $\pm$  14.1 years (range: 22-74). Most of cysts were congenital (94%), except patients with hydatid disease (6%). 24% of cysts (n = 8) were detected in anterior mediastinum. Rest of them (n = 26) were located in visceral mediastinum. Patients usually were symptomatic (61%). Chest pain and discomfort was most common symptom, others were dyspnea, cough and hemoptysis, respectively. Cysts excision was performed in all cases with an uneventful recovery and with no recurrence in long term follow up.

*Conclusions:* Asymptomatic mediastinal cysts are not rare. Surgery is a reliable method of treatment of mediastinal cysts with acceptable mortality and morbidity.

© 2008 SEPAR. Published by Elsevier España, S.L. All rights reserved.

### Lesiones quísticas primarias y benignas del mediastino en el adulto: espectro clínico y tratamiento quirúrgico

RESUMEN

*Introducción:* Los quistes mediastínicos forman un grupo de lesiones benignas heterogéneas y poco comunes de naturaleza neoplásica, congénita e inflamatoria. Continúa la controversia sobre cómo tratarlos, ya sea mediante extracción quirúrgica u observación. Examinamos nuestra experiencia en este campo, que incluye algunas situaciones infrecuentes, haciendo hincapié en el espectro clínico y el tratamiento quirúrgico.

*Pacientes y métodos:* Se ha realizado un estudio retrospectivo de 34 pacientes atendidos entre 2000 y 2007 por lesiones quísticas primarias del mediastino. Se analizaron las características clínicas, las técnicas de imagen empleadas, el tipo de cirugía, la morbilidad, la mortalidad y el seguimiento.

*Resultados:* El grupo estuvo constituido por 18 mujeres (53%) y 16 varones (47%), con una media de edad ( $\pm$  desviación estándar) de 45,3  $\pm$  14,1 años (rango: 22-74). La mayoría de los quistes eran congénitos (94%), excepto en los pacientes con enfermedad hidatídica (6%). El 24% de los quistes (n = 8) se detectó en el mediastino anterior y el resto (n = 26) se localizó en el mediastino visceral. La mayoría de los pacientes (61%) presentaba síntomas. El dolor y el malestar torácicos fueron los síntomas más frecuentes, seguidos de la disnea, la tos y la hemoptisis. En todos los casos se procedió a la escisión del quiste, con la recuperación sin incidentes de los pacientes y sin recurrencias en el seguimiento a largo plazo.

*Conclusiones*: Los quistes mediastínicos asintomáticos no son infrecuentes. La cirugía es un tratamiento seguro para los quistes mediastínicos, con una mortalidad y morbilidad aceptables.

© 2008 SEPAR. Publicado por Elsevier España, S.L. Todos los derechos reservados.

\* Corresponding author.

E-mail address: grssoner@gmail.com (S. Gürsoy).

#### Introduction

Mediastinal cysts are heterogeneous group of neoplastic, congenital, and inflammatory conditions and account for 20% to 32% of all primary mediastinal masses<sup>1</sup>. They are relatively infrequent in daily practice and significant proportions of these lesions are found incidentally through routine investigations for other indications<sup>2</sup>. They include different pathologic entities with overlapping clinical and radiologic features. These lesions are encountered both in child and adult population. Classification is based on etiology<sup>2.3</sup>.

Classification is somewhat controversial and some minor exceptions and acceptions depend on authors' appreciation. The controversy regarding on these cysts is whether to manage them with observation or surgical removal. We sought to elucidate the clinical spectrum and characteristic of mediastinal cystic lesions. This is a retrospective study reviewing the clinical characteristics, diagnostic and therapeutic modalities for the primary spectrum of cystic lesions of the mediastinum.

#### **Patients and Methods**

A comprehensive review was undertaken between 2000 and 2007. Over this 7-year period, 34 patients were diagnosed with cystic masses of the mediastinum, all of whom subsequently underwent surgical intervention. Clinical presentation, radiologic findings and mode of surgical procedures were recorded for all patients. Radiological evaluation was primary step. Deformed cystic structures because of infection, intracystic hemorrhage or rupture were excluded and radiologically intact cystic structures were evaluated. Histopathological diagnosis was established. We include all primary cysts of mediastinum with primary hydatid disease of mediastinum that is not true cyst but has indistinguishable radiologic and clinical features with primary cysts of mediastinum. We exclude tumoral cystic degeneration, mediastinal abscess, pancreatic pseudocysts, all had no true epithelial lining or with irregular cystic wall thicker than 3 mm.

Statistica v5.1 (StatSoft, Inc., Tulsa, OK, USA) software programme and Fisher's exact test or Pearson  $\chi^2$  test were used in statistical analysis and P < 0.05 was accepted meaningful.

#### Results

Between 2000 and 2007, 105 patients were referred our department for surgical management of mediastinal masses. 34 of them were mediastinal cysts and comprising 33% of total mediastinal tumors. There were 18 females (53%) and 16 males (47%), ranging age 22 to 74 years. The mean age was  $45.33 \pm 14.19$  years. The mean age of patients with anterior and visceral mediastinal cysts were  $51.00 \pm 14.08$  and  $44.63 \pm 15.20$  years.

Except patients with hydatid disease (6%), majority of cysts were congenital (94%). There were 14 bronchogenic cysts (41%), 7 pericardial cysts (21%), 4 thymic cysts (12%), 3 teratomas (9%), 3 pleural cysts (9%), 2 hydatid cysts (6%), 1 simple thyroid cyst (3%).

Overall, 21 patients (61%) with mediastinal cysts were symptomatic. Asymptomatic patients (39%) were found incidentally on chest radiography. Chest pain and discomfort were most common symptoms (41%). The other presenting symptoms were dyspnea in 3, cough in one, hemoptysis in one patient respectively. Other rare mode of presentation was fatique in a patient and in another one, interestingly headache that had no unreasonable explanation. The size of the cysts those were located at anterior mediastinum was  $7.2 \pm 2.17$  cm and 88% of them were symptomatic. These were  $6.76 \pm 4.5$  cm and 54% in cysts those were located at visceral mediastinum. There was no correlation between size and symptoms (P = 0.380). The clinical characteristics of mediastinal cysts are shown in Table 1.

#### Table 1

General Features and Clinical Characteristics of Mediastinal Cysts

	Anterior (n = 8)	Visceral (n = 26)	
Age	51.00 ± 14.08	44.63 ± 15.20	
Gender M/F	3/5	13/13	
Size	7.200 ± 2.167 (range 5-10 cm.)	6.760 ± 4.52 (range 2-25 cm)	
Symptoms	7 (88%)	14 (54%)	
Lesions			
Thymic	4		
Teratoma	3		
Simple thyroid cyst	1		
Bronchogenic	14		
Pericardial	7		
Pleural	3		
Hydatid	2		
Surgical approach			
Sternotomy	6		
Thoracotomy	2	25	
Mediastinoscopy		1	

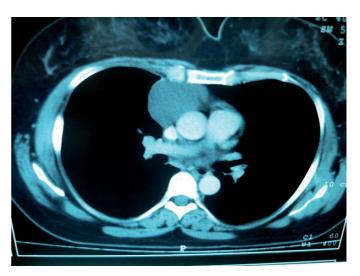

Figure 1. A pericardial cyst of right side, originated in visceral mediastinum and extended into anterior compartment of mediastinum.

#### Localization

Regardless of pathology, 76% of cysts (n = 26) were detected in visceral mediastinum. Others (n = 8) were located in anterior compartment. There was no cyst in posterior mediastinum. Clinical manifestations were more prominent in anterior mediastinal cysts which 88% of them had symptoms. Cysts in visceral compartment were quite silent, only 55% of them were symptomatic. The localization of mediastinal cysts are shown in Table 1.

Fourteen (48%) of 29 bronchogenic cysts resected surgically during the trial period was located at mediastinum. Pericardial cysts were 50% of cysts those were mesothelial originated mediastinal cysts. 57% of them were asymptomatic. We detected 4 (57%) on the right and 3 (43%) on the left side (Figure 1). General characteristics of bronchogenic and pericardial cysts were shown in Table 2.

Rarely seen cysts, thymic, pleural, hydatid cysts, teratoma and thyroid were diagnosed in 13 (38%). In our series, thymic cysts (n = 4) represent 13% of all and 29% of mesothelial cysts and 50% of all anterior mediastinal cysts (Figure 2). General features of less common cysts were shown in Table 3.

#### Table 2

General Features of Bronchogenic and Pericardial Cysts\*

	Bronchogenic Cysts (n = 14) (n = 7)	Pericardial Cysts	
Age	41.357 ± 14.736	44.85 ± 15.826	
Range age	25-73 22-67	Sex M/F 6/8 4/3	
Size	6.15 ± 2.34 cm (2-12 cm)	8.142 ± 5.814 cm (4-20 cm)	
Symptomatic, n	7	2	
Asymptomatic, n	7	5	

\*Numbers were avaliable for statistical calculations.

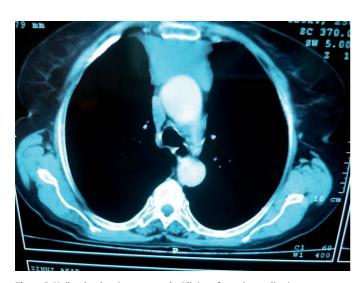

Figure 2. Unilocular thymic cyst caused widining of anterior mediastinum.

#### Table 3

General Features of Less Common Cysts

	Thymic	Pleural	Teratoma	Hydatid	Thyroid
Age, range	45-67	42-70	30-43	26-54	48
Sex F/M	3/1	2/1	2/1	2/0	0/1
Size (range), cm	5-6	2-25	8	5-6	9
Symptomatic, n	3	1	3	2	1
Asymptomatic, n	1	2	-	-	-

In visceral compartment both sexes were equal in number (13 female and 13 male), but female predominancy was in anterior compartment. However, there was no relation between gender and localization (P = 0.276).

#### Surgical treatment and outcome

Surgical procedure was chosen with regard to the tumor size, location and extension into surrounding structures. Surgical indications were to achieve exact diagnosis, to remove pressure to the vital mediastinal organs and to avoid possible complications like malign transformation. Excisions were performed via 6 median sternotomy, 27 thoracotomy and one mediastinoscopy. Video-assisted thoracoscopic surgery was not performed. There was no major morbidity or mortality after surgical removal of mediastinal cysts. All patients had uneventful recovery. All the cysts were intact. Except a multilocular thymic cyst, all the cysts were unilocular and had congenital structure with thin cystic wall and serous fluid (Figure 3). The follow-up period was  $23.1 \pm 15.4$  (9-70) months. There was no recurrence for any particular cyst.

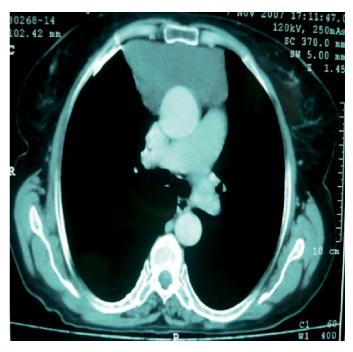

Figure 3. A congenital thymic cyst with thin cystic wall and contains serous fluid.

#### Discussion

Mediastinal cystic structures accounts for 31% of all mediastinal masses in this serial. Other series reported different rates<sup>3</sup>. Kirwan et al<sup>4</sup> reported congenital mediastinal cysts representing approximately 10% of all mediastinal masses in adult population. However, it is difficult to calculate the exact prevalence of the cysts, since some aged patients have lesions that remain forever silent. The overall frequency of cysts in our series was in the limits of the literature<sup>5</sup>. The higher ratio of cysts may be related to the exclusion of cystic lesions with malignant degeneration and esophageal cysts, in our review.

Majority of lesions in this serial were found in middle mediastinum (76%), because of diversity of tissues other than anterior or posterior mediastinum. The current literature also supported that finding<sup>6</sup>. The remainder of them was in anterior compartment (24%) and no cyst was present in posterior compartment.

Symptoms are nonspecific and mostly due to compression to the adjacent structures. Dysphagia, weight loss, anorexia and non productive cough are suggestive of underlying malignancy<sup>2</sup>. In this serial, 61% of patients with mediastinal cysts were symptomatic. Chest pain was the most common presenting complaint regardless of cystic pathology. This may be result of irritation or inflammation of pleura.

Whatever the etiology is, these masses have similar imaging appearances. Extensive degeneration of solid masses may lead cyst formation that radiologically indistinguishable from true cysts<sup>7</sup>. Conventional chest radiograms are primary step in evaluation and usually demonstrate them as a sharply marginated, round or oval area of increased opacity<sup>7,8</sup>. Magnetic resonance imaging tends to be the current imaging modality of choice for establishing diagnosis and determine cyst location<sup>9</sup>. Magnetic resonance imaging was not performed routinely in this serial, because conventional methods and computed tomography helped us to define cystic characteristics and to plan the surgical procedure. Magnetic resonance imaging is helpful especially in differential diagnosis of other mediastinal masses and in assessment of the chance of complete resection in some cases.

The morbidity of cysts regardless of nature is usually result of an enlarging lesion on adjacent structures such as the heart, great vessels or tracheobronchial tree. And also infection of cyst, intracystic hemorrhage, spontaneous rupture, airway obstruction hemodynamic compromise including cardiac tamponade and recurrence after resection are other reported morbidities<sup>10-13</sup>. Malign degeneration of these cysts were rarely reported<sup>2.5,14</sup>. In this serial, there was no complication related with morbidity and mortality, due to the absence of complicated cysts in any patients.

Mediastinal cysts may be formed by various clinical entities; bronchogenic, mesotelhial, hydatid cyst in endemic areas. Bronchogenic cysts constitute 5-10% of all mediastinal tumors and 50-60% of all mediastinal cystic pathologies<sup>15-18</sup>. They can be found at any location of body<sup>19,20</sup>. We only included mediastinally located cysts constituted 48% of all bronchogenic cysts (total of 29 bronchogenic cysts). In the series of Takeda et al<sup>2</sup>, 48% of cystic mediastinal lesions were bronchogenic cysts. Bronchogenic cysts are sometimes found in association with other congenital pulmonary malformations such as sequestration and lobar emphysema<sup>21</sup>, but we did not meet such a relation.

Mesothelial cysts include pericardial, pleural and thymic cysts<sup>3</sup>. Thymic cysts are found in anterior mediastinum, where pericardial and pleural ones are usually present in visceral compartment. We detected that 41% of all cysts were mesothelial in origine. Unlike literature findings, most of mesothelial cysts were found in visceral mediastinum<sup>6</sup>. Pericardial pathology was most common etiology in mesothelial cystic masses (50%), thymic (29%) and pleural (21%) cystic masses are others in our serial, respectively. Most of pericardial cysts arise in anterior cardiophrenic angle and are frequently on the right side and pedunculated<sup>1,3</sup>. We found 4 (57%) on the right and 3 (43%) on the left side. In the reported series dyspnea and chest wall discomfort are most frequent symptoms, but patients are usually asymptomatic<sup>1,7,22,23</sup>. Different from the findings in literature, 57% of our patients were symptomatic.

Pleural cysts have common pathologic, radiologic and embryologic features with other mesothelial cysts. Some authors advocate watchful waiting for small cysts and asymptomatic cases<sup>24</sup>. We believe that surgical removal and histopathological confirmation is reasonable. Thymic cysts constitute majority of mesothelial cystic lesions of mediastinum and can be found at any anatomic level between neck and diaphragm<sup>6</sup>. They are one of largest group after bronchogenic cysts in most of series. Takeda et al<sup>2</sup> reported thymic cysts were second large group of cyst with 28.6% of the mediastinal cysts. Uniloculated cysts are usually congenital with thin cystic wall and contain serous fluid. Multiloculated cysts with thick wall contain gelatinous fluid and though to be acquired in origin<sup>8,23</sup>. There is debate in treatment of unilocular thymic cysts. Some believe all cysts should be removed for definite diagnosis and to prevent future complications<sup>24</sup>. However, multilocular cysts must be excised because of risk of malign degeneration<sup>1,25</sup>. In our series, primary thymic cysts represent 13% of all and 29% of mesothelial cysts and 50% of all anterior mediastinal cysts. There were 3 cases of teratoma that were located in anterior mediastinum. Clinical and radiological findings were similar to other cystic masses of mediastinum.

Primary mediastinal cysts constitute 0.1% of all hydatic cystic disease. Hydatid disease of true mediastinal involvement is very rare but we encountered 2 cases. Both of them were intact, therefore symptoms were referable to their mass effect. Simple excision was performed for both of them.

There is considerable debate on preferred therapeutic approach on mediastinal cysts. Some authors support waiting or conservative approach via computed tomography guided transbronchial, transeosophageal or percutaneous needle aspiration<sup>26</sup> on asymptomatic cases, but both are controversial and the latter has recurrence risk. Some investigators advocate application of sclerosing agents following aspiration to degenerate epithelial debrids. But results are not always satisfactory<sup>11,26,27</sup>. The traditional approach to mediastinal cysts, especially with atypical radiologic features or being symptomatic, is surgical excision for definitive diagnosis and treatment<sup>26,27</sup>.

Short and long term follow up results after surgical intervention of mediastinal cysts are satisfactory. Surgical intervention should be cases depended. Less invasive methods, such as video-assisted thoracic surgery (VATS) are popularized recently. Pericystic dense adhesions, communication of the cysts with tracheobronchial or esophageal structures, difficulties in control of bleeding, failure to eradicate all of cystic wall remmants are some of known difficulties during VATS<sup>21</sup>. And moreover, the size, location depth and relation with major vascular, tracheobronchial or esophageal structures of cysts inevitably may result in conversion to thoracotomy. While difficulties in removal and possible complications and recurrence are similar to those of classical posterolateral thoracotomy, VATS offers clear postoperative advantages<sup>28</sup>. There is also encouraging results for thoracoscopic excision of mediastinal bronchogenic cysts in selected patients<sup>29</sup>. We preferred thoracotomy and sternotomy for almost all cases. With its postoperative advantages, VATS may be preferred in suitable patients and at experienced departments. Rules of complete and safe resection should be followed in operative procedures and choice of procedure should be done with them. Asymptomatic patients of mediastinal cysts are not rare. Surgery is most reliable method for definite diagnosis and treatment with acceptable mortality and morbidity.

#### References

- Shields TW. Mesothelial and other less common cysts of the mediastinum. In: Shields TW, Locicero J III, Ponn RB, editors. General thoracic surgery. 6<sup>th</sup> ed. Philadelphia: Lippincott, Williams & Wilkins; 2005. p. 2833-40, 2860-4.
- Takeda S, Miyoshi S, Minami M, Ohta M, Masaoka A, Matsuda H. Clinical spectrum of mediastinal cysts. Chest. 2003;124:125-32.
- Cohen AJ, Thompson L, Edwards FH, Bellamy RF. Primary cysts and tumors of the mediastinum. Ann Thorac Surg. 1991;51:78-86.
- Kirwan WO, Walbaum PR, McCormack RM. Cystic intrathoracic derivatives of the foregut and their complications. Thorax. 1973;28:424-8.
- Davis JW, Florendo FT. Symptomatic mediastinal thymic cysts. Ann Thorac Surg. 1988:46:693-4.
- Graeber GM, Thompson LD, Cohen DJ, Ronnigen LD, Jaffin J, Zajtchuk R. Cystic lesion of the thymus. An occasionally malignant cervical and/or anterior mediastinal mass. J Thorac Cardiovasc Surg. 1984;87:295-300.
- 7. Jeung MY, Gasser B, Gangi A, Bogorin A, Charneau D, Wihlm JM, et al. Imaging of cystic masses of the mediastinum. Radiographics. 2002;22:79-93.
- Kim JH, Goo JM, Lee HJ, Chung MJ, Jung SI, Lim KY, et al. Cystic tumors in the anterior mediastinum. Radiologic-pathological correlation. J Comput Assist Tomog. 2003;27:714-23.
- Murayama S, Murakami J, Watanabe H, Sakai S. Signal intensity characteristics of mediastinal cystic masses on T1-weighted MRI. J Comput Assist Tomogr. 1995;19:188-91.
- Da Rosa JF, Major WK Jr, Montes M, Gage AA. Inflammatory pericardial cyst. Chest. 1978;74:235-7.
- Borges AC, Gellert K, Dietel M, Baumann G, Witt C. Acute right-sided heart failure due to hemorrhage into a pericardial cyst. Ann Thorac Surg. 1997;63:845-7.
- 12. Kruger SR, Michaud J, Cannom DS. Spontaneous resolution of a pericardial cyst. Am Heart J. 1985;109:1390-1.
- 13. King JF, Crosby I, Pugh D, Reed W. Rupture of pericardial cyst. Chest. 1971;60: 611-2.
- 14. Morinaga S, Nomori H, Kobayashi R, Atsumi Y. Well-differentiated adenocarcinoma arising from mature cystic teratoma of the mediastinum (teratoma with malignant transformation). Report of a surgical case. Am J Clin Pathol 1994;101:531-4.
- Ribet ME, Copin MC, Gosselin B. Bronchogenic cysts of the mediastinum. J Thorac Cardiovasc Surg. 1995;109:1003-10.
- Kanemitsu Y, Nakayama H, Asamura H, Kondo H, Tsuchiya R, Naruke T. Clinical features and management of bronchogenic cysts: report of 17 cases. Surg Today. 1999;29:1201-5.
- Patel SR, Meeker DP, Biscotti CV, Kirby TJ, Rice TW. Presentation and management of bronchogenic cyst in adult. Chest. 1994;106:79-85.
- Ramenofsky ML, Leape LL, McCouley RGK. Bronchogenic cyst. J Pediatr Surg. 1979;14:219-24.
- 19. Liang MK, Marks JL. Congenital bronchogenic cyst in the gastric mucosa. J Clin Pathol. 2005;58:1344.
- Ustundag E, Iseri M, Keskin G, Yayla B, Muezzinoglu B. Cervical bronchogenic cysts in head and neck region. J Laryngol Otol. 2005;119:419-23.

- 21. Limaïem F, Ayadi-Kaddour A, Djilani H, Kilani T, El Mezni F. Pulmonary and mediastinal bronchogenic cysts: a clinicopathologic study of 33 cases. Lung. 2008;186:55-61.
- 22. Feigin DS, Fenoglio JJ, McAllister HA, Madewell JE. Pericardial cysts: a radiologicpathologic correlation and review. Radiology. 1977;125:15-20.
- Rogers CI, Seymour EQ, Brock JG. Atypical pericardial cyst location: the value of computed tomography. J Comput Assist Tomogr. 1980;4:683-4.
- 24. Zambudio AR, Lanzas JT, Calvo MJ, Fernández PJ, Paricio PP. Non-neoplastic mediastinal cysts. Eur J Cardiothorac Surg. 2002;22:712-6.
- 25. Yamashita S, Yamazaki H, Kato T, Yokota T, Matsumoto N, Matsukura S. Thymic carcinoma which developed in a thymic cyst. Intern Med. 1996;35:215-8.
- 26. Okubo K, Chino M, Fuse J, Yo S, Nishimura F. Life-saving needle aspiration of a cardiac compressing pericardial cyst. Am J Cardiol. 2000;85:521.
- 27. Westcott JL. Percutaneous needle aspiration of hilar and mediastinal masses. Radiology. 1981;141:323-9.
- Merchan RJ, Loscertales MC, Valera GG, Jarne JA, Loscertales J. Resection of 8 mediastinal bronchogenic cysts by video-assisted thoracoscopy. Arch Bronconeumol. 2008;44:220-3.
- 29. Martinod E, Pons F, Azorin J, Mouroux J, Dahan M, Faillon JM, et al. Thoracoscopic excision of mediastinal bronchogenic cysts: results in 20 cases. Ann Thorac Surg. 2000;69:1525-8.