## EDITORIAL

## The Usefulness of Positron Emission Tomography in Nonsmall Cell Lung Carcinoma

M.C. Resino, A. Maldonado, and L. García

Centro PET Complutense de Madrid, Madrid, Spain.

Lung cancer-more frequent among men and the primary cause of cancer-related death-constitutes a major health problem, with a prognosis that is generally so poor that 5-year survival scarcely reaches 15% in spite of treatment.<sup>1</sup>

The most frequent type of lung cancer is nonsmall cell carcinoma, which includes epidermoid carcinoma, adenocarcinoma, and large cell carcinoma. Unlike small cell carcinoma, nonsmall cell tumors are susceptible to surgical resection since they are diagnosed at stage I or II of the disease, whereas small cell tumors frequently present clinically as disseminated disease and require other primary treatment modalities such as chemotherapy and/or radiotherapy. Therefore, the diagnostic approach to lung cancer requires accurate histology, which is based on bronchoscopic specimens in 70% of cases,<sup>2</sup> and accurate staging of the disease, which depends on imaging techniques.

Staging in the evaluation of nonsmall cell carcinomausing the international TNM staging system denoting tumor shape and size, node involvement, and metastasis to distant sites-establishes the extension of the disease, enabling both the selection of therapy and an assessment of prognosis. Proper staging provides information regarding tumor invasion (T) and distinguishes homolateral and contralateral node involvement, since patients with voluminous technically nonresectable homolateral nodes (N2) or with contralateral mediastinal node involvement (N3) are not susceptible to radical surgical treatment. The clinical stage (cTNM) is determined by noninvasive imaging techniques, whereas the pathologic stage (pTNM) is reached after invasive procedures such as bronchoscopy, mediastinoscopy, or thoracotomy.

In the series studied by McLoud et al<sup>2</sup> and Dillemans et al,<sup>3</sup> from 28% to 38% of patients presented mediastinal lymph node involvement at diagnosis–with computed tomography (CT) of the thorax as the standard technique

Correspondence: Dr. A. Maldonado.

Manuel Bartolomé Cossío, 10. 28040 Madrid. España. E-mail: director@petmadrid.com for detection. However, those authors concluded that CT was less effective for detection of malignant nodes less than 1 cm in diameter and specificity varied. This situation justifies the use of other techniques such as mediastinoscopy, endoscopic ultrasonography, and even thoracotomy—invasive methods that are not free of complications. Consequently, new noninvasive diagnostic modalities, such as positron emission tomography (PET), sentinel node biopsy, and imaging with tumor and molecular markers are tools of great importance and will be used in the near future to determine the overall staging of the disease.

PET images of the radiotracer [18F] fluorodeoxyglucose (FDG; FDG-PET) enable visualization of the elevated metabolism of glucose in tumor tissue in the lungs and mediastinum. At present FDG is the most commonly used PET tracer, and the sensitivity of the technique is based on the high metabolic activity of tumor tissue, tumor volume, activity in affected tissue, and the contrast provided by surrounding healthy structures-thus enabling detection of lesions of 1 cm in diameter. Lesions of less than 1 cm are difficult to detect since the imaging process is conditioned by a PET scanner's intrinsic limit of spatial resolution and by interference caused by a patient's respiratory movements. This is not the case in examining the mediastinum, where PET can detect lesions of less than 1 cm<sup>4</sup>—even as small as 0.4 cm when high-resolution full ring scanners are used. Moreover, PET can provide information on the existence of distant metastases thanks to the possibility of wholebody imaging.<sup>5,6</sup> (Figure)

Regarding specificity, it is well known that benign inflammatory tissue has FDG uptake capacity, both in inflammatory processes and in active infectious diseases that affect the lungs,<sup>7-10</sup> such as histoplasmosis, tuberculosis, coccidioidomycosis, pneumonia, and granulomatosis, among others. These processes cause the appearance of false positives in scans of the mediastinum and require surgical confirmation as a precaution.

The first studies published on the use of PET in lung cancer date from 1990,<sup>11</sup> when PET was used for differential diagnosis. Later, many studies<sup>12-24</sup> comparing PET to CT scanning in lung cancer concluded that PET

Servicio de Neumología. Centro PET Complutense de Madrid.

Manuscript received July 23, 2003. Accepted for publication September 9, 2003.

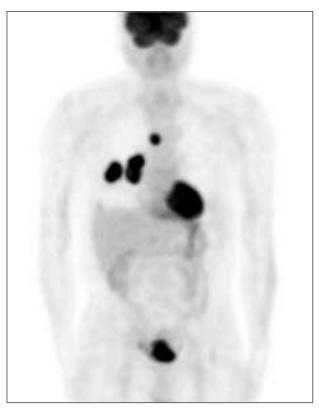

Figure. Patient with right lung cancer in stage T2 (>3 cm) N1-N2 (ipsilateral:paratracheal, hilar).

is useful for staging. The information the two techniques provide differ with respect to the staging of mediastinal lymph nodes, such that for CT, sensitivity ranges from 56% to 81% and specificity ranges from 56% to 94%, whereas PET obtains a significantly higher sensitivity, ranging from 73% to 100%, and specificity, ranging from 81% to 85%. Diagnostic accuracy for PET is also significantly superior: CT, 59% to 85%; PET, 80% to 100%.

Another more recent study<sup>25</sup> evaluated the diagnostic yield of CT, PET, and endoscopic ultrasonography (EUS) in the staging of lung cancer in candidates for surgery. While sensitivity for accurate staging of mediastinal extension of the disease was superior using EUS (94%) compared to CT (57%) and PET (73%), PET specificity was 83% compared to 71% with EUS and 74% with CT. The negative predictive value was 70% with CT, 79% with PET, and 92% with EUS. Diagnostic accuracy was 67% with CT, 79% with PET, and 82% with EUS. Likewise the study showed that diagnostic accuracy improved with a combination of CT and PET (88%), reaching a percentage similar to that of EUS-directed fine needle aspiration (91%).

PET has a major advantage over CT scanning: high negative predictive value in the mediastinum since a positive mediastinal image must be verified by histology in order to rule out false positives; if the image is negative, however, mediastinoscopy can be avoided in as many as 12% of cases according to some authors.<sup>26</sup> Hence, PET staging of lung cancer can change the therapeutic approach as demonstrated in a study by Pietermann et al,<sup>24</sup> who found that of 102 patients who had been staged by standard methods, 42 were found to be in a more advanced stage and 20 in an earlier stage according to PET.

The demonstrated prognostic value of PET has also made this modality useful in assessing lung cancer. In pulmonary lesions the degree of uptake, determined semiquantitatively by the standardized uptake value (SUV), gives information on the degree of lesion differentiation. There is a direct relation between the degree of FDG uptake of a lesion and its malignancy. Numerous studies<sup>27-30</sup> have shown that the SUV varies according to the type of tumor. For example, the histologic type that shows the highest SUV is squamous cell carcinoma, followed by adenocarcinoma, and finally bronchioloalveolar carcinoma, which can present false negatives in PET imaging. Jeong et al<sup>27</sup> ran a multivariate analysis of various factors of possible prognostic value in patients with nonsmall cell carcinoma, including the quantitative information provided by FDG-PET. They found that a higher stage and a SUV greater than 7 in a pulmonary lesion were adversely correlated with survival.

In another study, Pandit et al<sup>31</sup> correlated PET findings with those of pathology and CT/magnetic resonance, as well as clinical observations, in treated and untreated patients. They determined the prognostic value of studies in which PET was positive. They found that, in cases where the PET image was positive, overall survival was significantly poorer than in the cases with negative images; moreover, there was a significant negative correlation between maximal SUV and survival for those patients who had received treatment. Hence FDG accumulation has prognostic value in nonsmall cell lung carcinoma; that is to say, less accumulation is related to longer survival and, according to Pugsley et al,<sup>32</sup> this is due to the correlation between FDG uptake by the tumor and cell proliferation as assessed by Ki-67 expression.

PET is, therefore, a noninvasive diagnostic modality that is capable of detecting alterations in cellular metabolism and that is more reliable than other techniques for staging nonsmall cell lung cancer. The high cost of PET may be compensated for by a decrease in the need for invasive diagnostic procedures and by avoiding inappropriate surgical interventions, making the procedure cost-effective. Accordingly, PET might be indicated for many, though not all, patients with lung neoplasms.<sup>33,34</sup>

## REFERENCES

 García Girón C, Fernández Pérez Y, Salinas Hernández P, Jara Álvarez MA. Cáncer de pulmón II. In: González Barón M, Ordóñez A, Feliú J, Zamora P, Espinosa E, de Castro J, editors. Oncología clínica. Patología especial. Madrid: McGraw-Hill-Interamericana, 1998; p. 57-80. RESINO MC, ET AL. THE USEFULNESS OF POSITRON EMISSION TOMOGRAPHY IN NONSMALL CELL LUNG CARCINOMA

- McLoud TC, Bourgouin PM, Greenberg RW. Bronchogenic carcinoma: analysis of staging in the mediastinum with CT by correlative lymph-node mapping and sampling. Radiology 1992; 182:319-23.
- Dillemans B, Deneffe G, Verschakelen M, Decramer M. Value of computed tomography and mediastinoscopy in preoperative evaluation of mediastinal nodes in non-small cell lung cancer. Eur J Cardiothorac Surg 1994;8:37-42.
- 4. Gupta NC, Graeber GM, Bishop HA. Comparative efficacy of PET with FDG in evaluation of small (<1 cm), intermediate (1 to 3 cm) and large (>3 cm) lymph node lesions. Chest 2000;117: 773-8.
- Dahlbom M, Hoffman EJ, Hoh CK, Schipers C, Rosenqvist G, Hawkins RA, et al. Whole-body positron emission tomography: part I. Methods and preformance characteristics. J Nucl Med 1992;33:1191-9.
- Hagge RJ, Wong TZ, Coleman RE. Positron emission tomography: brain tumors and lung cancer. Radiol Clin North Am 2001;39:871-81.
- Croft DR, Trapp J, Kernstine K, Kirchner P, Mullan B, Galvin J, et al. FDG-PET imaging and the diagnosis of non-small cell lung cancer in a region of high histoplasmosis prevalence. Lung Cancer 2002;36:297-301.
- 8. Ortiz Mera J, Pereira Vega A, Ayerbe García R, Gravalos Guzmán J, Maldonado Pérez J. A man with lung cancer and tuberculosis: a false positive by positron emission tomography and its clinical repercussions. Arch Bronconeumol 2002;38:90-2.
- Alavi A, Gupta N, Alberini JL, Hickeson M, Adam LE, Bhargava P, et al. Positron emission tomography imaging in nonmalignant thoracic disorders. Semin Nucl Med 2002;32:293-321.
  Khandani AH, Keller SM, Blaufox MD. (18)F-fluoro-
- Khandani AH, Keller SM, Blaufox MD. (18)F-fluorodeoxyglucose positron emission tomography: false-positive lung scan. Semin Nucl Med 2002;32:212-3.
- Kubota K, Matsuzawa T, Fujiwara T, Ito M, Hatazawa J, Iwata R, el al. Differential diagnosis of lung tumor with positron emission tomography: a prospective study. J Nucl Med 1990;31:1927-32.
- Chin R Jr, Ward R, Keyes JW, Choplin RH, Reed JC, Wallenhaupt S, et al. Mediastinal staging of non-small-cell lung cancer with PET. Am J Respir Crit Care Med 1995;152:2090-6.
- Valk PE, Pounds TR, Hopkins DM, Haseman MK, Hofer GA, Greiss HB, et al. Staging non-small cell lung cancer by wholebody positron emission tomographic imaging. Ann Thorac Surg 1995;60:1573-81.
- Sazon DA, Santiago SM, Soo Hoo GW, Khonsary A, Brown C, Mandelkern M, et al. FDG-PET in the detection and staging of lung cancer. Am J Respir Crit Care Med 1996;153:417-21.
- Guhlmann A, Storck M, Kotzerke J, Moog F, Sunder-Plasmann L, Reske SN. Lymph node staging in non small cell lung cancer: evaluation by FDG-PET. Thorax 1997;52:438-41.
- 16. Vansteenkiste JF, Stroobants SG, de Leyn PR, Dupont PJ, Verschakelen JA, Nackaerts KL, et al. Mediastinal lymph node staging with FDG-PET scan in patients with potentially operable nonsmall cell lung cancer: a prospective analysis of 50 cases. Leuven Lung cancer Group. Chest 1997;112:1480-6.
- Vansteenkiste JF, Stroobants SG, De Leyn PR, Dupont PJ, Bogaert J, Maes A, et al. Lymph node staging in non small cell lung cancer with FDG-PET scan: a prospective study on 690 lymph node stations from 68 patients. J Clin Oncol 1998;16:2142-9.

- Saunders CA, Dussek JE, O'Doherty MJ, Maisey MN. Evaluation of FDG whole body PET imaging in the staging of lung cancer. Ann Thorac Surg 1999;67:790-7.
- Berlangieri SU, Scott AM, Knight SR, Fitt GJ, Hennessy OF, Tochon-Danguy HJ, et al. FDG-PET in non-invasive staging of nonsmall cell lung cancer. Eur Cardiothorac Surg 1999;16 (Suppl 1): 25-30.
- Marom EM, McAdams HP, Erasmus JJ, Goodman PC, Culhane DK, Coleman RE, et al. Staging non-small cell lung cancer with whole body PET. Radiology 1999;212:803-9.
- Bury T, Rigor P. Contribution of PET for the management of lung cancer. Rev Pneumol Clin 2000;56:125-31.
- Farrell MA, McAdams HP, Herndon JE, Patz EF. Non-small cell lung cancer: FDG PET for nodal staging in patients with stage I disease. Radiology 2000;215:886-90.
- Dwamena BA, Sonnad SS, Angobaldo JO, Wahl RL. Metastases from non-small cell lung cancer: mediastinal staging in the 1990s. Meta-analytic comparison of PET and CT. Radiology 1999; 213: 530-6.
- 24. Pieterman RM, Van Putten JW, Meuzelaar JJ, Mooyart EL, Vaalburg W, Koeter GH, et al. Preoperative staging of non-small cell lung cancer with positron emission tomography. N Engl J Med 2000;343:254-61.
- 25. Fritscher-Ravens A, Bohuslavizki KH, Brandt L, Bobrowski C, Lund C, Knöfel WT, et al. Mediastinal lymph node involvement in potentially resectable lung cancer. Comparison of CT, positron emission tomography, and endoscopic ultrasonography with and without fine-needle aspiration. Chest 2003;123:442-51.
- 26. Kernstine KH, Mclaughlin KA, Menda Y, Rossi NP, Kahn DJ, Bushnell DL, et al. Can FDG-PET reduce the need for mediastinoscopy in potentially resectable nonsmall cell lung cancer? Ann Thorac Surg 2002;73:394-402.
- 27. Jeong HJ, Min JJ, Park JM, Chung JK, Kim BT, Jeong JM, et al. Determination of the prognostic value of [(18)F] fluorodeoxyglucose uptake by using positron emission tomography in patients with non-small cell lung cancer. Nucl Med Commun 2002;23:865-70.
- Heyneman LE, Patz EF. PET imaging in patients with bronchioloalveolar cell carcinoma. Lung Cancer 2002;38:261-6.
- Wang T, Sun Y, Zhou N, et al. Fluorine-18 fluorodeoxyglucose uptake in patients with primary lung cancer. Zhonghua Wai Ke Za Zhi 2002;40:437-40.
- Marom EM, Sarvis S, Herndon JE, Patz EF Jr. T1 lung cancers: sensitivity of diagnosis with fluorodeoxyglucose PET. Radiology 2002;223:453-9.
- Pandit N, Gonen M, Krug L, Larson AM. Prognostic value of [18F] FDG-PET imaging in small cell lung cancer Eur J Nucl Med 2003;30:78-84.
- Pugsley JM, Schmidt RA, Vesselle H. The Ki-67 index and survival in non-small cell lung cancer: a review and relevance to positron emission tomography. Cancer J 2002;8:222-33.
- Scott WJ, Shepherd J, Gambhir SS. Cost-effectiveness of FDG-PET for staging non-small cell lung cancer: a decision analysis. Ann Thorac Surg 1998;66:1876-85.
- 34. Weng E, Tran L, Rege S, Safa A, Sadeghi A, Juillard G, et al. Accuracy and clinical impact of mediastinal lymph node staging with FDG-PET imaging in potentially resectable lung cancer. Am J Clin Oncol 2000;23:47-52.