## G Model ARBRES-3496; No. of Pages 3

## **ARTICLE IN PRESS**

Archivos de Bronconeumología xxx (xxxx) xxx-xxx



# ARCHIVOS DE **Bronconeumología**

ARCHIVOS DE Bronconeumología

www.archbronconeumol.org

Scientific Letter

# Lung Ultrasonography Cannot Identify the Etiology of Pediatric Pneumonia

To the Director.

Neonatal pneumonia (NP) is one of the most common diseases causing dyspnea and hospitalization in neonates. In the last ten years, lung ultrasound (LUS) has been successfully used in the diagnosis and differential diagnosis of various neonatal lung diseases, including NP. <sup>1–3</sup> Due to the high sensitivity and specificity of LUS in the diagnosis of pneumonia, the clinical application of LUS is increasing. <sup>2–4</sup>

Recently, several scholars have attempted to distinguish the etiology of pneumonia, especially to distinguish between bacterial and viral pneumonia, according to the size of the lung consolidation area on ultrasound. Berce et al. suggested that a diameter > 2.1 cm is a diagnostic factor for bacterial pneumonia with a sensitivity of 80% and a specificity of 75%, while for viral pneumonia, the extent of consolidation is small, with a size < 2.0 cm. <sup>5</sup> Similarly, other studies have shown that bacterial, viral, or atypical pneumonia can be distinguished based on the extent of lung consolidation on ultrasound images. <sup>6–8</sup>

However, according to our more than 12 years of research on LUS and pneumonia and our experience in clinical practice, we believe that the above opinions or conclusions are not correct and that their scientific basis and reliability are questionable. This paper further investigates this issue based on typical cases or the literature and from the following aspects to aid in the correct development and better application of LUSs and to avoid misleading readers.

- 1. LUS can aid in the accurate diagnosis of neonatal pneumonia LUS can accurately diagnose pneumonia, including neonatal, <sup>1,9</sup> pediatric <sup>10–12</sup> and adult pneumonia. <sup>13,14</sup> According to the international expert consensus, the diagnosis of pneumonia by LUS relies mainly on the following manifestations. <sup>15</sup> (1) Lung consolidations are accompanied by air bronchograms with irregular or jagged boundaries. Consolidations may be located at one or more positions in the lung field, and consolidated areas may differ in size and shape in different lung fields. (2) The pleural line is abnormal, and the A-lines have disappeared. (3) B-lines or alveolar-interstitial syndrome (AIS) are visible in the nonconsolidated areas. (4) Different degrees of unilateral or bilateral pleural effusion are visible in some infants. (5) The main manifestations of mild or early pneumonia may present as small subpleural focal consolidations and AIS.
- 2. Pneumonia caused by different pathogens can have the same or similar ultrasound manifestations

graphic manifestations of pneumonia in newborns, children and adults are similar or the same, which are all different degrees of lung consolidation with air bronchogram. Therefore, it is impossible to distinguish among different age groups based on ultrasound findings.<sup>1,9–15</sup>
In conclusion, the extent of lung consolidation is not related

Recently, our group conducted a prospective, multicenter, 10-

hospital study involving 135 patients with pathogen-identified neonatal infectious pneumonia. The results showed that pneu-

monia caused by different pathogens (such as bacteria, fungi, viruses, and mycoplasma) has the same or similar ultrasound

manifestations, and the main manifestation is lung consolida-

tion with air bronchograms. Other studies have shown that

there are no specific sonographic findings for fungal, bacterial,

or viral pneumonia. 1,3,16,17 Fig. 1 illustrates the lack of correla-

tion between the extent of consolidation by LUS and the specific

acquired pneumonia can all have the same or similar ultrasound

According to the time of onset, neonatal infectious pneumonia

can be divided into congenital (that is, intrauterine infec-

tion) pneumonia, nosocomial infection (including ventilator-

associated pneumonia) and community-acquired pneumonia.

Studies have shown that these types of pneumonia also exhibit

similar sonographic imaging patterns, that is, varying degrees of

lung consolidation with air bronchograms as well as irregular or jagged boundaries.<sup>2,3,10,16,17</sup> Fig. 2 also shows that identifying

the pathogen according to the manifestations of LUS is difficult

in patients with congenital, nosocomial or community-acquired

According to the different classification methods used,

neonatal pneumonia can also be divided into infectious pneumonia and aspiration pneumonia, among which aspiration pneumonia can be further divided into milk aspiration pneumonia and meconium aspiration pneumonia. According to

our long-term study and clinical application of lung ultra-

sound, aspiration pneumonia and infectious pneumonia are also

very consistent in terms of their appearance on ultrasound

According to our studies and the literatures, the main sono-

5. Different age groups of patients with pneumonia can have the

same or similar ultrasound manifestations

4. Pneumonias with different properties (infectious or aspiration)

can have the same or similar ultrasound manifestations.

3. Congenital pneumonia, nosocomial pneumonia and community-

etiological diagnosis of each pneumonia (Fig. 1).

manifestations

pneumonia (Fig. 2).

imaging.<sup>9,18,19</sup>

In conclusion, the extent of lung consolidation is not related to the infecting pathogen, but to the severity of the lung disease. Severe inflammation in the lungs induced by bacteria or viruses can lead to substantial lung consolidation. Conversely, if the disease is mild, the extent of consolidation

https://doi.org/10.1016/j.arbres.2024.02.016 0300-2896/© 2024 SEPAR. Published by Elsevier España, S.L.U. All rights reserved.

Disconsiderable and the Law Market of the Control o

Please cite this article as: J. Liu, Lung Ultrasonography Cannot Identify the Etiology of Pediatric Pneumonia, Archivos de Bronconeumología, https://doi.org/10.1016/j.arbres.2024.02.016

Archivos de Bronconeumología xxx (xxxx) xxx-xxx

J. Liu

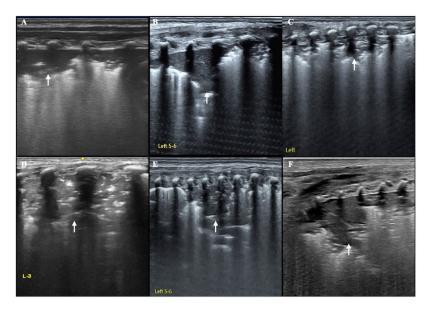

Fig. 1. Ultrasound findings of different types of pneumonia caused by different pathogens. This figure shows that pneumonia caused by various pathogens that mainly manifests as lung consolidation with air bronchograms and irregular boundaries on ultrasound images (arrow) (A: Mycoplasma pneumoniae). B: Candida albicans-related pneumonia. C: Respiratory syncytial virus pneumonia. D: Klebsiella pneumoniae pneumonia. E: Legionella pneumonia. F: E. coli pneumonia).

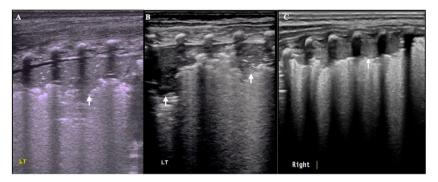

**Fig. 2.** Comparison of the ultrasound features among patients with congenital pneumonia, nosocomial pneumonia and community-acquired pneumonia. As shown in this figure, the ultrasound manifestations of congenital pneumonia (A), nosocomial pneumonia (B) and community-acquired pneumonia (C) were similar. The main manifestations were significant lung consolidation involving multiple intercostal spaces with or without air bronchograms and regular boundaries (arrow).

can be minimal, even in patients with bacterial pneumonia. Therefore, we can determine the severity of pneumonia based on the extent of lung consolidation but cannot discriminate the causative agent and the nature of the pneumonia. Microbiological diagnosis of pneumonia still depends on pathogen detection technology. In addition, it should be noted that the above studies on the discrimination of viral or bacterial pneumonia with LUS did not describe whether the images were acquired with vertical or parallel scans when LUS was performed. Vertical scans can display the lung consolidation involving multiple intercostal spaces simultaneously, while parallel scans can only display area involving one intercostal space. With the increasing application of LUS in the management of severe patients in every medical field, standardized operation is particularly important.

## **Author's contributions**

Dr. Jing Liu contributed all of the aspects to this work, including conceptualizing and designing the study, data collection and analysis, drafting, reviewing and critically revising the manuscript, as well as approved the final manuscript as submitted.

## Ethics approval and consent to participate

There is no needed to this work.

#### **Funding**

There was no funding or support available for this study.

#### **Conflict of interests**

No conflict of interest.

#### References

- 1. Liu J, Liu F, Liu Y, Wang HW, Feng ZC. Lung ultrasonography for the diagnosis of severe pneumonia of the newborn. Chest. 2014;146:483–8, http://dx.doi.org/10.1378/chest.13-2852.
- Jiang P, Wei J. The application of pulmonary ultrasound in neonatal ventilator-associated pneumonia. Front Pediatr. 2022;10:882056, http://dx.doi.org/10.3389/fped.2022.882056.eCollection.2022.
- 3. Liu J, Ma HR, Fu W. Lung ultrasound to diagnose pneumonia in neonates with fungal infection. Diagnostics (Basel). 2022;12:1776, http://dx.doi.org/10.3390/diagnostics12081776.
- Ismail R, El Raggal NE, Hegazy LA, Sakr HM, Eldafrawy OA, Farid YA. Lung ultrasound role in diagnosis of neonatal respiratory disorders: a prospective cross-sectional study. Children (Basel). 2023;10:173, http://dx.doi.org/10.3390/children10010173.

# **ARTICLE IN PRESS**

I. Liu

Archivos de Bronconeumología xxx (xxxx) xxx-xxx

- Berce V, Tomazin M, Gorenjak M, Berce T, Lovrenčič B. The usefulness of lung ultrasound for the aetiological diagnosis of community-acquired pneumonia in children. Sci Rep. 2019;9:17957, http://dx.doi.org/10.1038/s41598-019-54499-y.
- Malla D, Rathi V, Gomber S, Upreti L. Can lung ultrasound differentiate between bacterial and viral pneumonia in children? J Clin Ultrasound. 2021;49:91–100, http://dx.doi.org/10.1002/jcu.22951.
- Buonsenso D, Musolino A, Ferro V, De Rose C, Morello R, Ventola C, et al. Role
  of lung ultrasound for the etiological diagnosis of acute lower respiratory tract
  infection (ALRTI) in children: a prospective study. J Ultrasound. 2022;25:185–97,
  http://dx.doi.org/10.1007/s40477-021-00600-z.
- Omran A, Awad H, Ibrahim M, El-Sharkawy S, Elfiky S, Rezk AR. Lung ultrasound and neutrophil lymphocyte ratio in early diagnosis and differentiation between viral and bacterial pneumonia in young children. Children (Basel). 2022;9:1457, http://dx.doi.org/10.3390/children9101457.
- Ma HR, Deng BY, Liu J, Jiang P, Xu YL, Song XY, et al. Lung ultrasound to diagnose infectious pneumonia of newborns: a prospective multicenter study. Pediatr Pulmonol. 2023;58:122–9, http://dx.doi.org/10.1002/ppul.26168.
- Stadler JAM, Andronikou S, Zar HJ. Lung ultrasound for the diagnosis of community-acquired pneumonia in children. Pediatr Radiol. 2017;47:1412-9, http://dx.doi.org/10.1007/s00247-017-3910-1.
- Yan JH, Na Y, Wang YH, Gao YB, Pan L. Lung ultrasound vs chest radiography in the diagnosis of children pneumonia: systematic evidence. Medicine (Baltimore). 2020;99:e23671, http://dx.doi.org/10.1097/MD.000000000000.23671.
- Lu X, Jin Y, Li Y, Weng L, Li H. Diagnostic accuracy of lung ultrasonography in childhood pneumonia: a meta-analysis. Eur J Emerg Med. 2022;29:105–17, http://dx.doi.org/10.1097/MEJ.000000000000883.
- Long L, Zhao HT, Zhang ZY, Wang GY, Zhao HL. Lung ultrasound for the diagnosis of pneumonia in adults: a meta-analysis. Medicine (Baltimore). 2017;96:e5713, http://dx.doi.org/10.1097/MD.000000000005713.
- Unlukaplan IM, Dogan H, Ozucelik DN. Lung ultrasound for the diagnosis of pneumonia in adults. J Pak Med Assoc. 2020;70:989–92, http://dx.doi.org/10.5455/JPMA.3390.

- 15. Liu J, Copetti R, Sorantin E, Lovrenski J, Rodriguez-Fanjul J, Kurepa D, et al. Protocol and guidelines for point-of-care lung ultrasound in diagnosing neonatal pulmonary diseases based on international expert consensus. J Vis Exp. 2019;145:e58990, http://dx.doi.org/10.3791/58990.
- Liu J, Qiu RX. Lung ultrasound monitoring of legionella ventilatorassociated pneumonia in an extremely low-birth-weight infant. Diagnostics. 2022;12:2253, http://dx.doi.org/10.3390/diagnostics12092253.
- Talwar N, Manik L, Chugh K. Pediatric Lung Ultrasound (PLUS) in the diagnosis of Community-Acquired. Pneumonia (CAP) requiring hospitalization. Lung India. 2022;39:267–73, http://dx.doi.org/10.4103/lungindia.lungindia.284.21.
- Sezgin C, Gunalp M, Genc S, Acar N, Ustuner E, Oguz AB, et al. Diagnostic value of bedside lung ultrasonography in pneumonia. Ultrasound Med Biol. 2020;46:1189–96, http://dx.doi.org/10.1016/j.ultrasmedbio.2020.01.014.
- Liu J, Cao HY, Fu W. Lung ultrasonography to diagnose meconium aspiration syndrome of the newborn. J Int Med Res. 2016;44:1534–42, http://dx.doi.org/10.1177/0300060516663954.
- Öktem A, Zenciroğlu A, Üner C, Aydoğan S, Dilli D. Efficiency of lung ultrasonography in the diagnosis and follow-up of viral pneumonia in newborn. Am J Perinatol. 2023;40:432–7, http://dx.doi.org/10.1055/s-0041-1729880.

#### Jing Liu

Department of Neonatology and NICU, Beijing Obstetrics and Gynecology Hospital Affiliated with Capital Medical University, Beijing Maternal and Child Health Care Hospital, Beijing 100026, China

E-mail address: liujingbj@live.cn